



PATIENT PRESENTING CLINICAL SIGNS

Leia Callow History: Pregnancy check. Tied with housemate April 2, 2022.

SPECIES ULTRASONOGRAPHIC EXAMINATION

Canine Positive pregnancy is noted in this patient. Amniotic fluid was unremarkable. Spinal processes and live heart beats were noted. Fetal activity is normal. Number of fetuses will be best evaluated by radiographs. Subjectively the fetal gestational time is approximately 50 days. There appear to be at least 5 fetuses.

BREED

Husky

ULTRASONOGRAPHIC FINDINGS

SEX

Positive pregnancy, approximately 50 days of gestation.

Intact female

INTERPRETATION OF THE FINDINGS & FURTHER RECOMMENDATIONS

AGE

There is no evidence of pathology. All fetuses visualized were live and of normal development.

WEIGHT

40 lbs

INTERPRETED BY

Eric Lindquist, DMV
DABVP, Cert. IVUSS

IMAGING PERFORMED BY

Crystal Hill

HOSPITAL NAME

Dog and Cat Clinic of
Niagara

REFERRING VET

30419

INVOICE

DATE

5/17/22

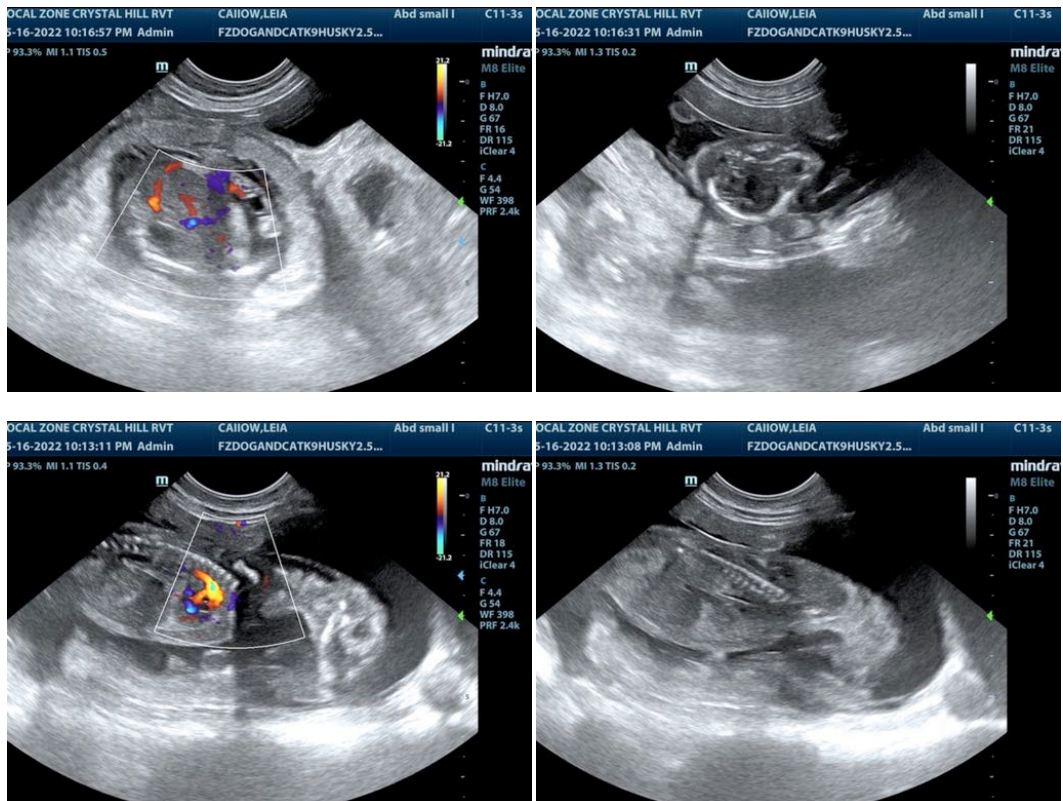

The information and recommendations provided are based on the images presented by the referring veterinarian/sonographer. No evaluation can be communicated regarding pathology that was not visible in the image/video clips provided.



PATIENT

Leia Callow

Thank you for this referral. If the clinical or image interpretation does not parallel your findings or if I can be of any further assistance please contact me.

SPECIES

Canine

Eric Lindquist, DMV, DABVP, Cert. IVUSS, CEO of SonoPath.com
Eric.Lindquist@SonoPath.com

BREED

Husky

SEX

Intact female

AGE

2 ½ years

WEIGHT

40 lbs

INTERPRETED BY

Eric Lindquist, DMV
DABVP, Cert. IVUSS

**IMAGING
PERFORMED BY**

Crystal Hill

HOSPITAL NAME

Dog and Cat Clinic of
Niagara

REFERRING VET

30419

INVOICE

DATE

5/17/22