



PATIENT

Bo Forman

PRESENTING CLINICAL SIGNS

History: check thyroid, Patient presents for golf ball sized lump on the underside of the neck

SPECIES

Canine

ULTRASONOGRAPHIC EXAMINATION

The cervical region in this patient was imaged and extension of 5.0 x 3.0 cm of mixed, hyperechoic and hypoechoic edematous cellulitis pattern was noted with variable, reactive lymph nodes measuring up to 1.5 cm. The length to width ratio was maintained. Regional salivary glands appear unremarkable, and no thyroid tissue is evident. The trachea and carotid appeared unremarkable.

BREED

Labrador Mix

SEX

Neutered male

ULTRASONOGRAPHIC FINDINGS

Cellulitis pattern with reactive lymph nodes. Mild potential for underlying neoplasia.

AGE

6 years

INTERPRETATION OF THE FINDINGS & FURTHER RECOMMENDATIONS

FNA, cytology and culture of the hypoechoic portions of the abnormal tissue pattern and lymph nodes is warranted for further definition. Mild potential for underlying mast cell disease or similar. There is no evidence of penetrating foreign bodies, yet cannot be completely ruled out.

WEIGHT

72.5 lbs

INTERPRETED BY

Eric Lindquist, DMV
DABVP, Cert. IVUS

IMAGING PERFORMED BY

Jenn

HOSPITAL NAME

Rockaway AH

REFERRING VET

Dr. Maniar

INVOICE

39622

DATE

9/27/22

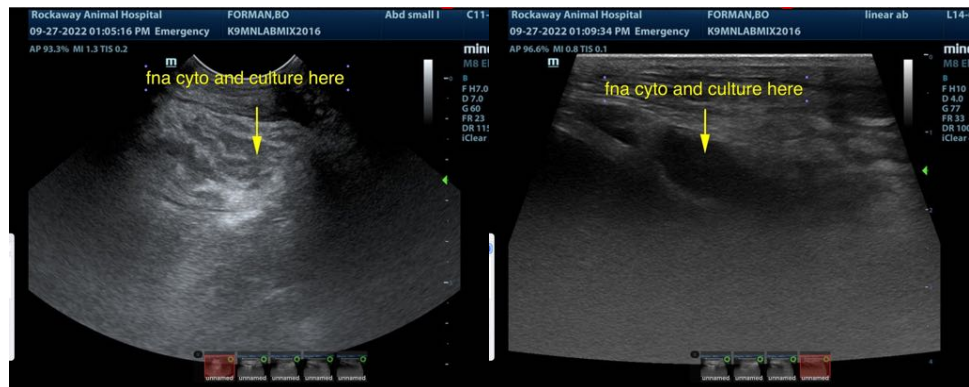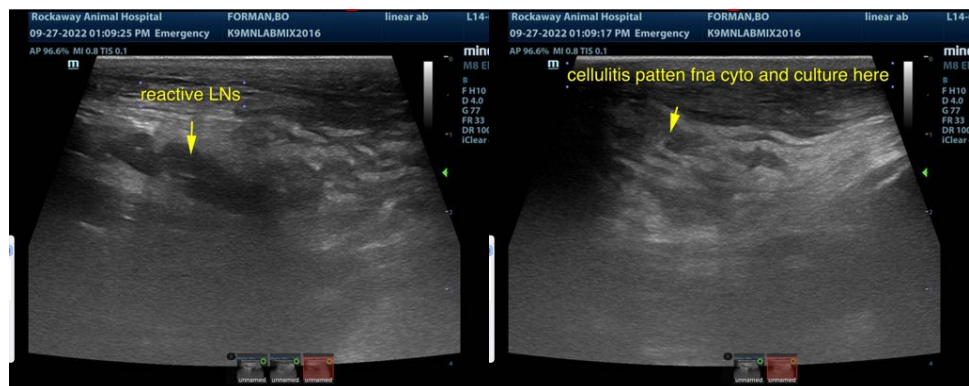

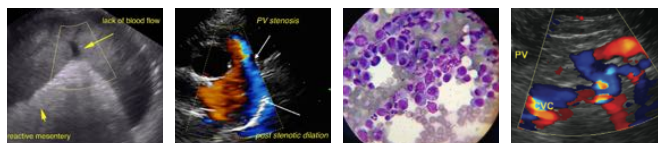

PATIENT

Bo Forman

SPECIES

Canine

BREED

Labrador Mix

SEX

Neutered male

AGE

6 years

WEIGHT

72.5 lbs

INTERPRETED BY

Eric Lindquist, DMV
DABVP, Cert. IVUSS

**IMAGING
PERFORMED BY**

Jenn

HOSPITAL NAME

Rockaway AH

REFERRING VET

Dr. Maniar

INVOICE

39622

DATE

9/27/22

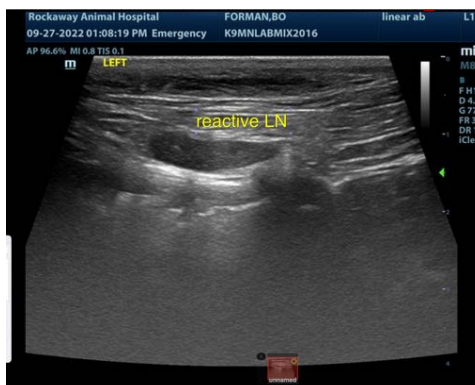

The information and recommendations provided are based on the images presented by the referring veterinarian/sonographer. No evaluation can be communicated regarding pathology that was not visible in the image/video clips provided.

Thank you for this referral. If the clinical or image interpretation does not parallel your findings or if I can be of any further assistance please contact me.

Eric Lindquist, DMV, DABVP, Cert. IVUSS, CEO of SonoPath.com
info@SonoPath.com