



PATIENT

Lola DeFillipis

PRESENTING CLINICAL SIGNS

History: recheck fb

SPECIES

Canine

ULTRASONOGRAPHIC EXAMINATION OF THE ABDOMEN

Gastrointestinal

BREED

Maltese Mix

Recheck of the upper **gastrointestinal tract** revealed a 4-7 cm progressively shadowing foreign body continuing occupying the majority of the stomach. This does not appear to have moved from the prior sonogram 18 hours earlier. There was no evidence of peritonitis.

SEX

Spayed Female

ULTRASONOGRAPHIC FINDINGS

Persistent foreign body.

AGE

8 years

INTERPRETATION OF THE FINDINGS & FURTHER RECOMMENDATIONS

Gastrotomy is recommended in this patient.

WEIGHT

14 lbs

INTERPRETED BY

Eric Lindquist, DMV
DABVP, Cert. IVUSS



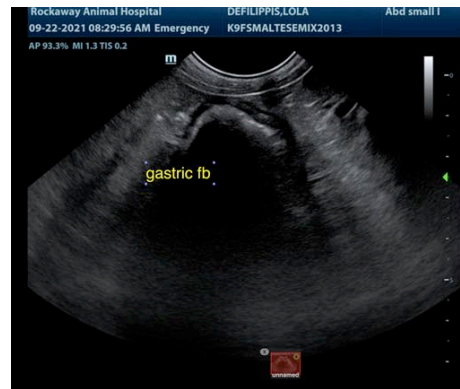

IMAGING PERFORMED BY

Jenn

HOSPITAL NAME

Rockaway AH

The information and recommendations provided are based on the images presented by the referring veterinarian. No evaluation can be communicated regarding pathology that was not visible in the image/video clips provided.

REFERRING VET

Dr. Maniar

Thank you for this referral. If the clinical or image interpretation does not parallel your findings or if I can be of any further assistance please contact me.

Eric Lindquist, DMV, DABVP, Cert. IVUSS, CEO of SonoPath.com
info@SonoPath.com

INVOICE

91909

DATE

9/22/21