



PATIENT

Zeus Rodriguez

PRESENTING CLINICAL SIGNS

re check ate tampons had u/s on Saturday seeing of still needs gastrotomy

SPECIES

Canine

LIMITED ULTRASONOGRAPHIC EXAMINATION

The **stomach** presented persistent progressively shadowing material. The small intestine was unremarkable.

BREED

Pit X

ULTRASONOGRAPHIC FINDINGS

- Persistently full stomach with progressively shadowing material, suggestive for soft foreign matter.

SEX

Neutered Male

INTERPRETATION OF THE FINDINGS & FURTHER RECOMMENDATIONS

Surgical intervention with gastrotomy indicated.

AGE

11 Years

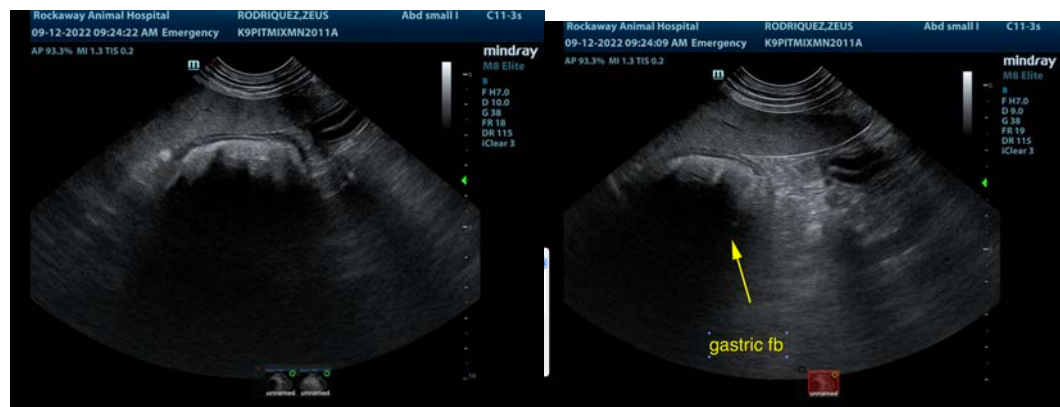

WEIGHT

60 Pounds

INTERPRETED BY

Eric Lindquist, DMV

The information and recommendations provided are based on the images presented by the referring veterinarian/sonographer. No evaluation can be communicated regarding pathology that was not visible in the image/video clips provided.

DABVP, Cert. IVUSS

IMAGING PERFORMED BY

Jenn

Thank you for this referral. If the clinical or image interpretation does not parallel your findings or if I can be of any further assistance please contact me.

HOSPITAL NAME

Rockaway AH

Eric Lindquist, DMV, DABVP, Cert. IVUSS, CEO of SonoPath.com

info@SonoPath.com

REFERRING VET

Dr. Maniar

INVOICE

41229

DATE

9/12/22