

PATIENT

Charlie Reilly

SPECIES

Canine

BREED

Yorkie

SEX

Neutered male

AGE

7 years

WEIGHT

13.6 lbs

INTERPRETED BY

Eric Lindquist, DMV
DABVP, Cert. IVUSS

IMAGING PERFORMED BY

Jenn

HOSPITAL NAME

Rockaway AH

REFERRING VET

Dr. Maniar

INVOICE

91052

DATE

8/9/21

PRESENTING CLINICAL SIGNS

History: just treated for pancreatitis, doing well at follow up DC Pred and 48 hours pt started vomiting with marked leukocytosis and painful tense abd no fever Current meds Metro Cerenia IVF Plasmalyte

ULTRASONOGRAPHIC EXAMINATION OF THE ABDOMEN

Urinary System

The **urinary bladder**, trigone, and pelvic urethra presented normal thicknesses and normal tone. The ureters were not visible which is normal. No uroliths or sediment were visualized and anechoic urine was present. No evidence of inflammatory or neoplastic changes was noted. Ureteral papillae were normal.

The **kidneys** revealed largely normal size and structure, corticomedullary definition and ratio (cortex 1/3 of medulla) were essentially maintained with some age-related loss of curvilinear patterns regarding the capsule and C/M junction. The cortices presented largely uniform texture with some increased echogenicity expected for this age patient. Medullary structure differed distinctly from that of the cortex and no evidence of pelvic dilation was present. The right kidney measured 3.96 cm. The left kidney measured 4.4 cm.

Adrenal Glands

The **adrenal glands** were not visualized.

Spleen

The **spleen** presented a smooth homogeneous parenchyma hyperechoic to liver and renal cortical parenchyma. The capsule was smooth without noticeable expansion or deviation from within the spleen or adjacent pathology. The splenic vasculature demonstrated normal volume without signs of congestion or thrombosis. No sonographic evidence of acute or chronic inflammatory, neoplastic, or infarctual changes was noted.

Liver

The **liver** presented mildly increased portal markings. The liver was normal in size, contour and vascularity. The gallbladder was slightly echogenic.

Gastrointestinal

There was retention of ingesta was noted in the **stomach**. Variable gastrointestinal wall thickening was noted with thickened transverse colon.



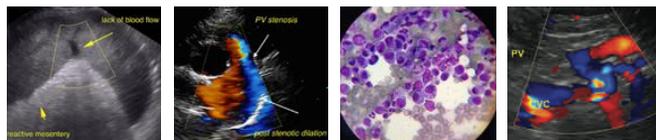

PATIENT

Pancreas

Charlie Reilly

The **pancreas** revealed mixed, hypoechoic, irregular parenchyma throughout the base and right limb of the pancreas. Enhanced surrounding mesentery was noted.

SPECIES

Canine

ULTRASONOGRAPHIC FINDINGS

Extensive pancreatitis with retention of ingesta.

BREED

Yorkie

Mild hepatic remodeling.

SEX

Neutered male

INTERPRETATION OF THE FINDINGS & FURTHER RECOMMENDATIONS

Aggressive treatment for pancreatitis is warranted. 24-hour n.p.o., plasma expanders, pain management and antibiotics are recommended. A recheck sonogram is recommended in 48-72 hours. There was no obvious evidence of neoplasia.

AGE

7 years

WEIGHT

13.6 lbs



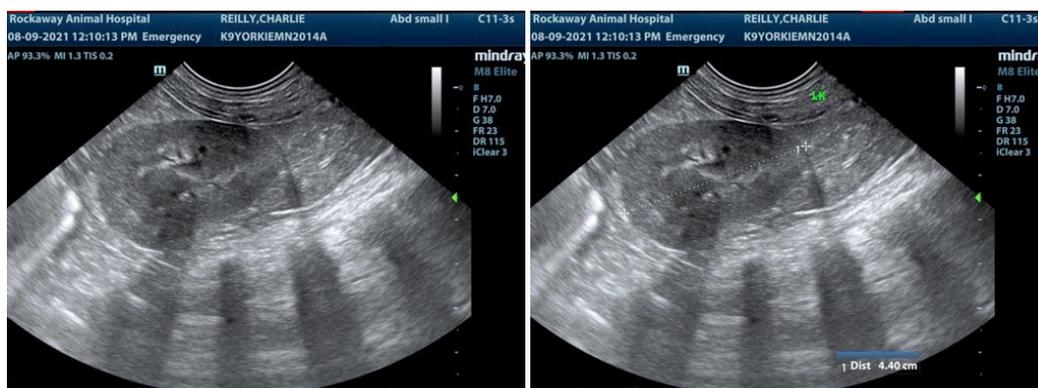

INTERPRETED BY

Eric Lindquist, DMV
DABVP, Cert. IVUSS

IMAGING PERFORMED BY

Jenn

HOSPITAL NAME

Rockaway AH



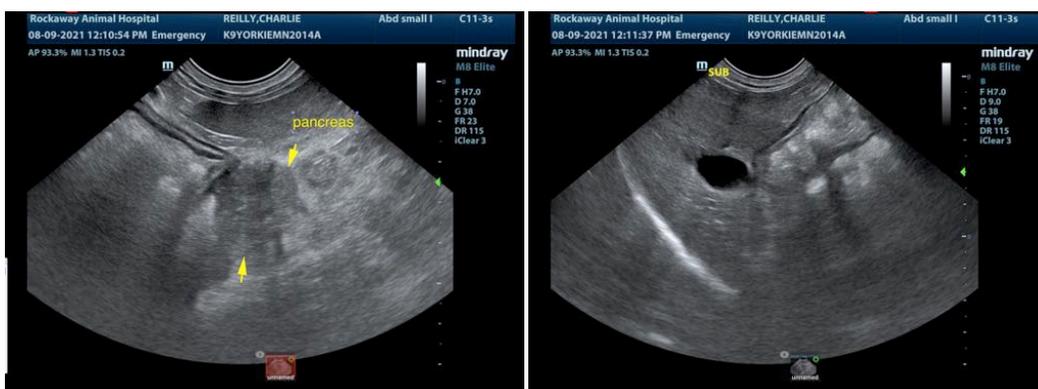

REFERRING VET

Dr. Maniar

INVOICE

91052

DATE

8/9/21



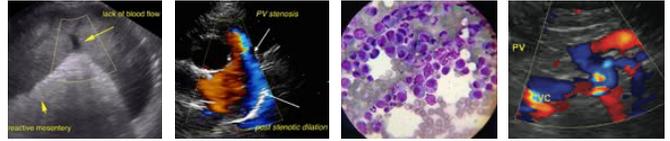

PATIENT

Charlie Reilly

SPECIES

Canine

BREED

Yorkie

SEX

Neutered male

AGE

7 years

WEIGHT

13.6 lbs

INTERPRETED BY

Eric Lindquist, DMV
DABVP, Cert. IVUSS

IMAGING PERFORMED BY

Jenn

HOSPITAL NAME

Rockaway AH

REFERRING VET

Dr. Maniar

INVOICE

91052

DATE

8/9/21



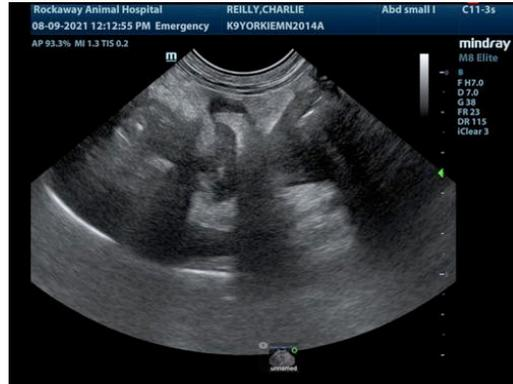

The information and recommendations provided are based on the images presented by the referring veterinarian. No evaluation can be communicated regarding pathology that was not visible in the image/video clips provided.

Thank you for this referral. If the clinical or image interpretation does not parallel your findings or if I can be of any further assistance please contact me.

Eric Lindquist, DMV, DABVP, Cert. IVUSS, CEO of SonoPath.com
info@SonoPath.com