



PATIENT

Sebastian Lentz

SPECIES

Feline

BREED

DSH

SEX

Neutered Male

AGE

10

WEIGHT

11.8

INTERPRETED BY

Eric Lindquist, DMV

DABVP, Cert. IVUSS

IMAGING PERFORMED BY

Jenn

HOSPITAL NAME

Rockaway AH

REFERRING VET

Dr. Maniar

INVOICE

44618

DATE

8/3/23

PRESENTING CLINICAL SIGNS

Recheck from 7/30 Hairball density in stomach.

LIMITED ULTRASONOGRAPHIC EXAMINATION

Gastrointestinal Tract

The stomach is empty. No evidence of mural lesions or hairball accumulation. The small intestine and colon were unremarkable.

ULTRASONOGRAPHIC FINDINGS

- Normalized GI tract

INTERPRETATION OF THE FINDINGS & FURTHER RECOMMENDATIONS

No evidence of residual hairball density or pathology.



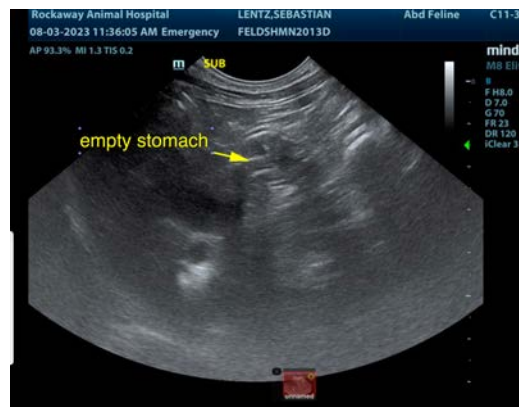

The information and recommendations provided are based on the images presented by the referring veterinarian/sonographer. No evaluation can be communicated regarding pathology that was not visible in the image/video clips provided.

Thank you for this referral. If the clinical or image interpretation does not parallel your findings or if I can be of any further assistance please contact me.

Eric Lindquist, DMV, DABVP, Cert. IVUSS, CEO of SonoPath.com

info@SonoPath.com