IMAGING PERFORMED BY

IntraPet.com



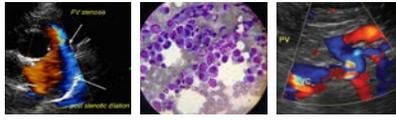

**DATE**

8/25/22

**PRESENTING CLINICAL SIGNS**

Shallow tracheal type cough for 2 days. Murmur increasing in intensity. Pt is still active and eating well at home, no other changes other than the new cough.

**PATIENT**

Cleo Jones

Current Medications: None listed.  
Radiographs: Trachea deviated to the right on V/D near mediastinum. Pleural effusion noted on the right.  
Date of Previous IntraPet Ultrasound: No previous.  
Sedation: Not required to complete full diagnostic ultrasound.  
Stat Report: Not requested.

**SPECIES**

Canine

**BREED**

Shih Tzu

**SEX**

Spayed Female

**AGE**

10/26/13

**WEIGHT**

13 Pounds

**LIMITED ULTRASONOGRAPHIC EXAMINATION**

The cardiac presentation presented alternative views of normal volume and contractility. Intercostal approaches to the chest were submitted. No pericardial or pleural effusion noted. Slight comet tail lung pattern noted in the right thorax with an adjacent lung consolidation and hepatization of the lung field.

**ULTRASONOGRAPHIC FINDINGS**

- Right thoracic lung consolidation

**INTERPRETATION OF THE FINDINGS & FURTHER RECOMMENDATIONS**

Ultrasound guided FNA warranted to assess for necrosis, pneumonia, or possible neoplasia, +/- culture. Chest CT evaluation would be ideal for potential surgical planning. If an abdominal sonogram has not been performed, I would recommend abdominal sonogram to assess for comorbidity.

**INTERPRETED BY**

Eric Lindquist, DMV  
DABVP, Cert. IVUSS

**IMAGING PERFORMED BY**

Stephanie Warga  
RDMS, RVT

**HOSPITAL NAME**

Bayside AMC

**REFERRING VET**

Dr. Sims

**INVOICE**

40789





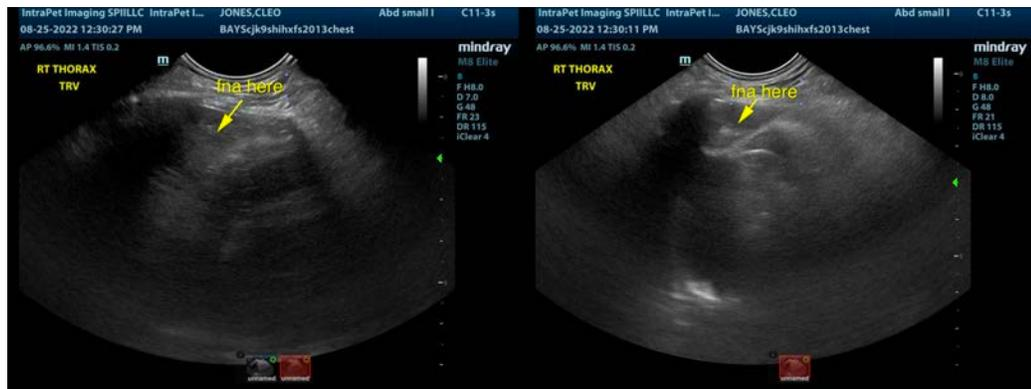

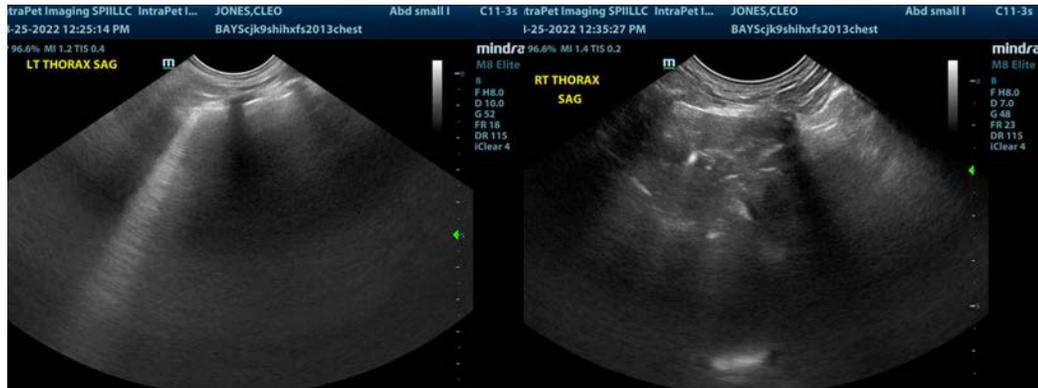

The information and recommendations provided are based on the images presented by the referring veterinarian/sonographer. No evaluation can be communicated regarding pathology that was not visible in the image/video clips provided.

Thank you for this referral. If the clinical or image interpretation does not parallel your findings or if I can be of any further assistance please contact me.

**Eric Lindquist**, DMV, DABVP, Cert. IVUSS, CEO of SonoPath.com  
[info@SonoPath.com](mailto:info@SonoPath.com)