



PATIENT PRESENTING CLINICAL SIGNS

China Doll Sanchez Pregnancy status check.

SPECIES ULTRASONOGRAPHIC EXAMINATION

Canine

Multiple fetuses approximately 6-8 live fetuses were noted in this patient with normal structure and amniotic fluid. The uterus and fetal tissues were normal. The fetal length was approximately 10.0 cm from head base to tail base. Viable heart beats were noted in all fetuses.

BREED

Mix

ULTRASONOGRAPHIC FINDINGS

SEX

Normal viable pregnancy.

Female

AGE

INTERPRETATION OF THE FINDINGS & FURTHER RECOMMENDATIONS

1 year

The patient is approximately 50-55 days of gestation.

INTERPRETED BY

Eric Lindquist, DMV
DABVP, Cert. IVUSS

IMAGING PERFORMED BY

Eric Lindquist, DMV
DABVP, Cert. IVUSS

HOSPITAL NAME

Rockaway AH

REFERRING VET

Dr. Maniar

INVOICE

91396

DATE

8/20/21

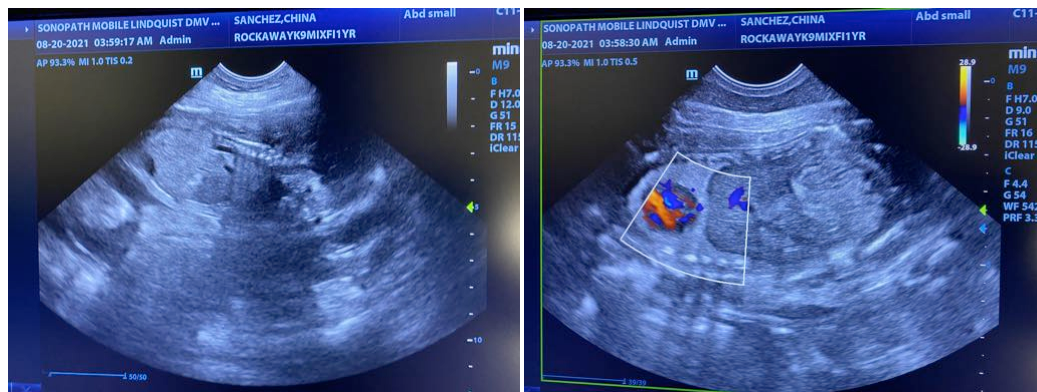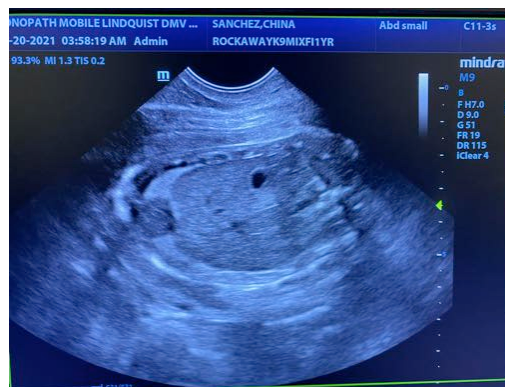



PATIENT

China Doll Sanchez

The information and recommendations provided are based on the images presented by the referring veterinarian. No evaluation can be communicated regarding pathology that was not visible in the image/video clips provided.

SPECIES

Canine

Thank you for this referral. If the clinical or image interpretation does not parallel your findings or if I can be of any further assistance please contact me.

BREED

Mix

Eric Lindquist, DMV, DABVP, Cert. IVUSS, CEO of SonoPath.com
Info@SonoPath.com

SEX

Female

AGE

1 year

INTERPRETED BY

Eric Lindquist, DMV
DABVP, Cert. IVUSS

**IMAGING
PERFORMED BY**

Eric Lindquist, DMV
DABVP, Cert. IVUSS

HOSPITAL NAME

Rockaway AH

REFERRING VET

Dr. Maniar

INVOICE

91396

DATE

8/20/21