



PATIENT

Tico Damasceno

SPECIES

Feline

BREED

DSH

SEX

Neutered Male

AGE

9 Years

WEIGHT

8 Pounds

INTERPRETED BY

Eric Lindquist, DMV
DABVP, Cert. IVUSS

IMAGING PERFORMED BY

Shari Reffi, CVT

HOSPITAL NAME

All Creatures Great
& Small Denville

REFERRING VET

Dr. Mitrovic

INVOICE

24615

DATE

8/13/21

PRESENTING CLINICAL SIGNS

Prev. dx-Pancreatitis by rDVM. Losing weight, decreased appetite and thirst. Lethargic.
Abnormal PE/Chem/CBC/UA Results: 6/30/21 amyl 1441, PSL 27 (26 H), TP 9.2, Alb 4.2, Alkp 5, Mag 3.2

ULTRASONOGRAPHIC EXAMINATION OF THE ABDOMEN

Urinary System

The **urinary bladder**, trigone, and pelvic urethra presented normal thicknesses and normal tone. The ureters were not visible which is normal. No uroliths or sediment were visualized and anechoic urine was present. No evidence of inflammatory or neoplastic changes were noted. Ureteral papillae were normal.

The **kidneys** revealed largely normal size and structure, corticomedullary definition and ratio (cortex 1/3 of medulla) were essentially maintained with some age-related loss of curvilinear patterns regarding the capsule and C/M junction. The cortices presented largely uniform texture with some increased echogenicity expected for his age patient. Medullary structure differed distinctly from that of the cortex and no evidence of pelvic dilation was present. The right kidney measured 3.68 cm. The left kidney measured 3.53 cm.

Adrenal Glands

Both **adrenal glands** were visualized and recognized as having normal shape, size, position and echogenicity for this breed. The phrenic vasculature, glandular echogenicity and detail were unremarkable. Capsule, cortex, and medullary definition were normal for this age patient. The left adrenal gland measured 0.34 cm. The right adrenal gland measured 0.29 cm.

Spleen

The **spleen** presented a smooth homogeneous parenchyma hyperechoic to liver and renal cortical parenchyma. The capsule was smooth without noticeable expansion or deviation from within the spleen or adjacent pathology. The splenic vasculature demonstrated normal volume without signs of congestion or thrombosis. No sonographic evidence of acute or chronic inflammatory, neoplastic, or infarctual changes were noted.

Liver

The **liver** was mildly hyperechoic to falciform fat. The gallbladder was unremarkable. Mild hepatic lipidosis pattern.

Gastrointestinal

The **stomach** itself was unremarkable. Minor small intestinal thickening noted with areas of hypertrophied muscularis, yet no neoplastic criteria present.

Pancreas

The **pancreas** is slightly hypoechoic to surrounding fat and mildly irregular, yet no evidence of significant inflammation. The left limb measured 7.0 mm in width.

ULTRASONOGRAPHIC FINDINGS

- Age related renal changes
- Minor irregular pancreas, no evidence of active disease
- Minor hepatic lipidosis pattern



PATIENT

- Minor intestinal thickening

Tico Damasceno

INTERPRETATION OF THE FINDINGS & FURTHER RECOMMENDATIONS

The abdomen appears stable from a sonographic perspective. Alkaline phosphatase and bilirubin values should be monitored.

SPECIES

Feline

BREED

DSH

SEX

Neutered Male

AGE

9 Years

WEIGHT

8 Pounds

INTERPRETED BY

Eric Lindquist, DMV
DABVP, Cert. IVUSS

IMAGING PERFORMED BY

Shari Reffi, CVT

HOSPITAL NAME

All Creatures Great
& Small Denville

REFERRING VET

Dr. Mitrovic

INVOICE

24615

DATE

8/13/21





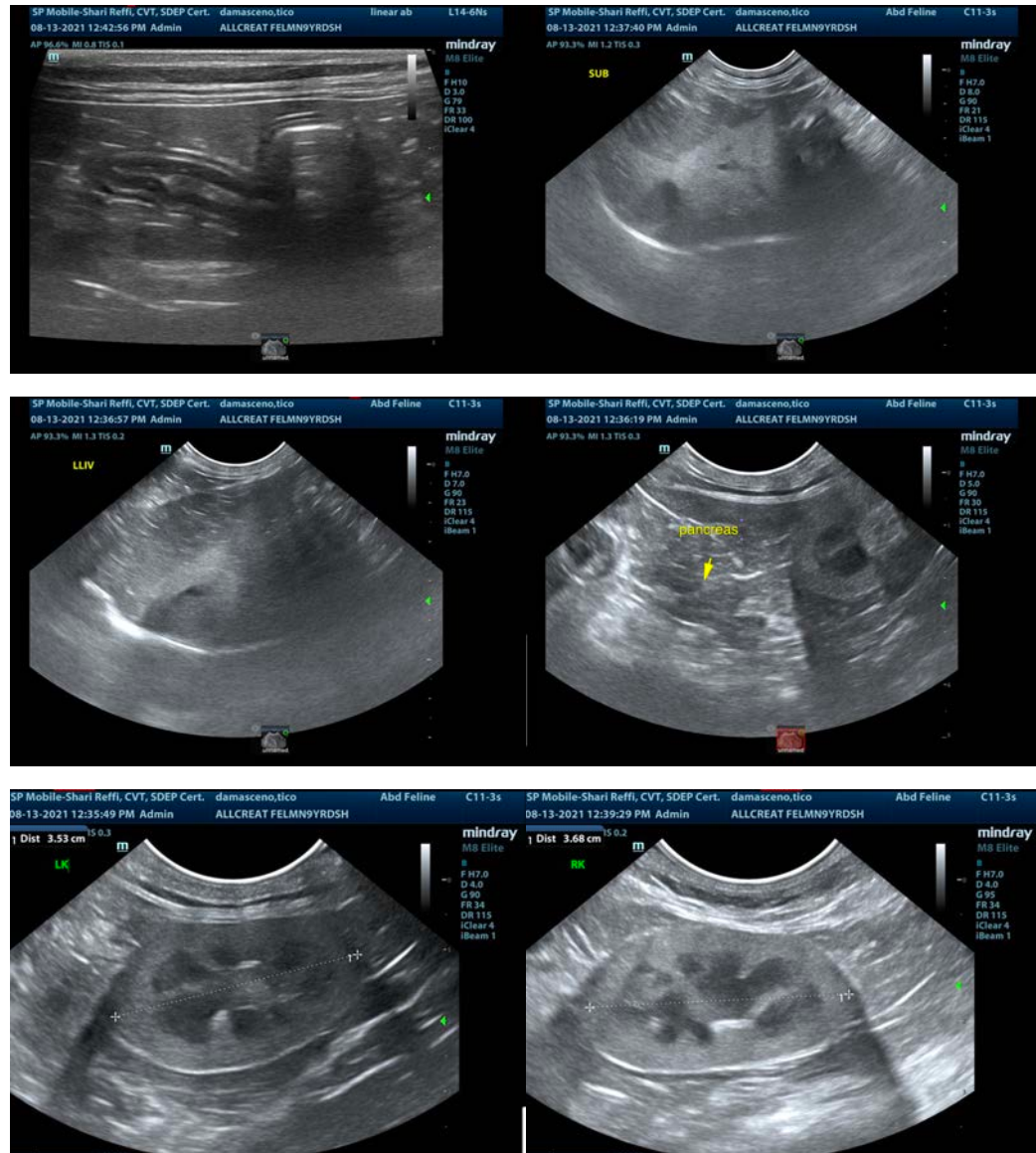

PATIENT

Tico Damasceno

SPECIES

Feline

BREED

DSH

SEX

Neutered Male

AGE

9 Years

WEIGHT

8 Pounds



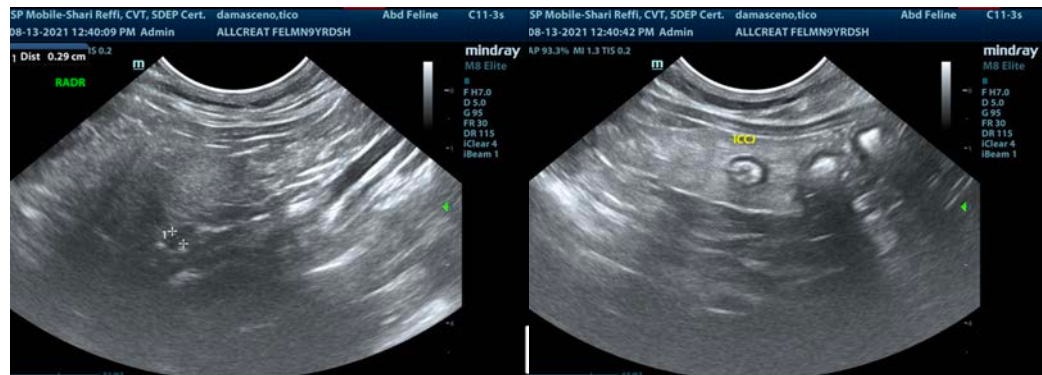

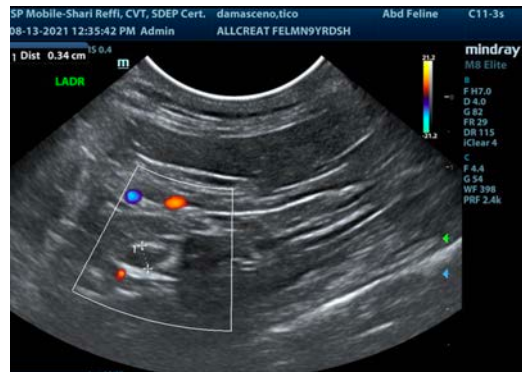

INTERPRETED BY

Eric Lindquist, DMV
DABVP, Cert. IVUSS

IMAGING PERFORMED BY

Shari Reffi, CVT

HOSPITAL NAME

All Creatures Great
& Small Denville

REFERRING VET

Dr. Mitrovic

INVOICE

24615

DATE

8/13/21

The information and recommendations provided are based on the images presented by the referring veterinarian. No evaluation can be communicated regarding pathology that was not visible in the image/video clips provided.

Thank you for this referral. If the clinical or image interpretation does not parallel your findings or if I can be of any further assistance please contact me.

Eric Lindquist, DMV, DABVP, Cert. IVUSS, CEO of SonoPath.com
info@SonoPath.com