



PATIENT

Zeus Blake

SPECIES

Canine

BREED

French Bulldog

SEX

MN

AGE

9yr

WEIGHT

26

INTERPRETED BY

Eric Lindquist, DMV
DABVP, Cert. IVUSS

IMAGING PERFORMED BY

Carter

HOSPITAL NAME

Willamette Veterinary
Hospital

REFERRING VET

Carter

INVOICE

14309ag

DATE

07/07/2023

PRESENTING CLINICAL SIGNS

PU, PD, urinating in house for about 4 months. Started after moving into new house. Hospitalized with pancreatitis end of June Last 4 months owner's have been setting a timer and taking him out every 90 min but he not asking to go out that often. Does make it through the night without accidents or asking to go outside. Checking size of adrenals for possible further workup for cushings

Abnormal PE/Chem/CBC/UA Results: Labs in April: albumin 4.6 (2.7-4.4) ALT 212 (12-118) ALP 184 (5-131) TG 566 (29-291) T4 0.7 (0.8-3.5) usg 1.019 (1.015-1.050) protein 1+ UCC 62 LDDST: pre cortisol 5.7 4 hr post 4.4 8 hr post 3.6 Internist said equivocal result June 27: ALT 346 ALP 346 today usg; 1.016

ULTRASONOGRAPHIC EXAMINATION OF THE ABDOMEN

Urinary System

The urinary bladder, trigone, and pelvic urethra presented normal thicknesses and normal tone. The ureters were not visible which is normal. No uroliths or sediment were visualized, and anechoic urine was present. No evidence of inflammatory or neoplastic changes were noted. Ureteral papillae were normal.

Adrenal Glands

Hypoechoic slightly swollen left adrenal gland. The left adrenal gland measured 2.67 cm in length by 0.81 cm caudal pole width by 0.73 cm cranial pole width. The right adrenal gland measured 2.66 cm in length by 0.88 cm caudal pole width by 0.59 cm cranial pole width.

ULTRASONOGRAPHIC FINDINGS

- Slightly swollen adrenal glands, technically within normal limits for size. Emerging PDH is likely.

INTERPRETATION OF THE FINDINGS & FURTHER RECOMMENDATIONS

Partial water deprivation test could be considered to assess ability to concentrate.





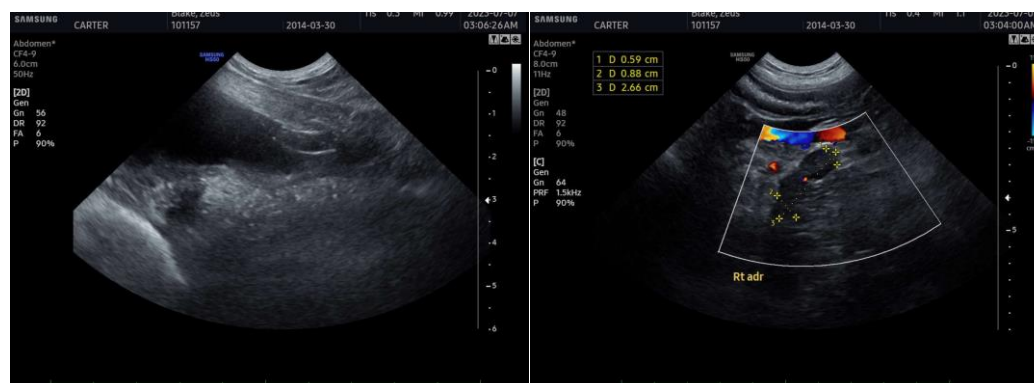

PATIENT

Zeus Blake

SPECIES

Canine

BREED

French Bulldog



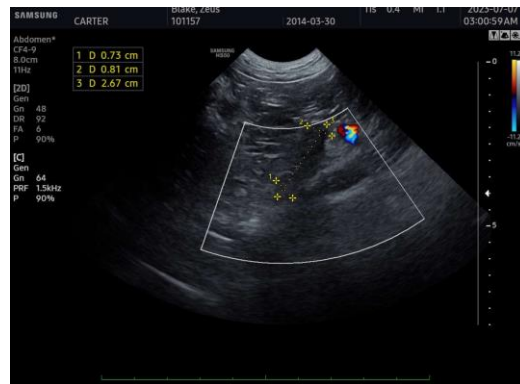

SEX

MN

The information and recommendations provided are based on the images presented by the referring veterinarian/sonographer. No evaluation can be communicated regarding pathology that was not visible in the image/video clips provided.

AGE

9yr

Thank you for this referral. If the clinical or image interpretation does not parallel your findings or if I can be of any further assistance, please contact me.

Eric Lindquist, DMV, DABVP, Cert. IVUSS, CEO of SonoPath.com
Eric.Lindquist@SonoPath.com

WEIGHT

26

INTERPRETED BY

Eric Lindquist, DMV
DABVP, Cert. IVUSS

IMAGING PERFORMED BY

Carter

HOSPITAL NAME

Willamette Veterinary
Hospital

REFERRING VET

Carter

INVOICE

14309ag

DATE

07/07/2023