



PATIENT

Bentley Hanna-Albanese

SPECIES

Canine

BREED

Goldendoodle

SEX

Neutered Male

AGE

10 Years

WEIGHT

88.2 Pounds

INTERPRETED BY

Eric Lindquist, DMV

DABVP, Cert. IVUSS

IMAGING PERFORMED BY

Shari Reffi, CVT

HOSPITAL NAME

AH of Roxbury

REFERRING VET

Dr. Elia

INVOICE

39864

DATE

7/27/22

PRESENTING CLINICAL SIGNS

Weight loss (13#), prior splenectomy 6/2020-low grade Stromal Carcinoma. Current meds: Sotalol
Abnormal PE/Chem/CBC/UA Results: Pending

ULTRASONOGRAPHIC EXAMINATION OF THE ABDOMEN

Urinary System

The **urinary bladder**, trigone, and pelvic urethra presented normal thicknesses and normal tone. The ureters were not visible which is normal. No uroliths or sediment were visualized and anechoic urine was present. No evidence of inflammatory or neoplastic changes were noted. Ureteral papillae were normal. The residual prostate was uniform at 0.95 cm.

The **kidneys** revealed largely normal size and structure, corticomedullary definition and ratio (cortex 1/3 of medulla) were essentially maintained with some age-related loss of curvilinear patterns regarding the capsule and C/M junction. The cortices presented largely uniform texture with some increased echogenicity expected for his age patient. Medullary structure differed distinctly from that of the cortex and no evidence of pelvic dilation was present. The right kidney measured 7.46 cm. An anechoic cyst was noted in the right kidney measuring 1.55 cm. The left kidney measured 8.07 cm.

Adrenal Glands

Both **adrenal glands** were visualized and recognized as having normal shape, size, position and echogenicity for this breed. The phrenic vasculature, glandular echogenicity and detail were unremarkable. Capsule, cortex, and medullary definition were normal for this age patient. The right adrenal gland measured 2.48 cm x 1.14 cm at the cranial pole and 0.67 cm at the caudal pole. The left adrenal gland measured 2.32 cm x 0.50 cm at the cranial pole and 0.55 cm at the caudal pole.

Spleen

The region of the **splenic fossa** was unremarkable.

Liver

The left **liver** revealed an expansive mixed echogenic mass measuring 6.6 cm with peripheral inflammation. The mass appears to be resectable. The remainder of the liver presented minor coarse architecture. No overt directly linked lesions. The portal hilus and gallbladder were free of evident pathology.

Gastrointestinal

Examination of the **gastrointestinal tract** revealed a stomach and intestine free of stasis, of normal wall thickness, acceptable curvilinear mural detail, and peristaltic activity. Small and large intestine demonstrated normal luminal chyme and stool consistency respectively. No obstructive or overt infiltrative disease was noted. No associated abnormal lymphatic activity was noted. The stomach was deviated dorsally owing to the mass effect by the liver.

Pancreas

The base and limbs of the **pancreas** were observed to be largely isoechoic to surrounding omental fat. Pancreatic duct and capsular contour were acceptably normal and parenchyma respected normal curvilinear patterns. No overt evidence of active inflammatory or neoplastic disease was noted.

Heart

Rapid view of the heart revealed no evident pathology.



PATIENT

Bentley Hanna-Albanese

SPECIES

Canine

BREED

Goldendoodle

SEX

Neutered Male

AGE

10 Years

WEIGHT

88.2 Pounds

INTERPRETED BY

Eric Lindquist, DMV
DABVP, Cert. IVUSS

IMAGING PERFORMED BY

Shari Reffi, CVT

HOSPITAL NAME

AH of Roxbury

REFERRING VET

Dr. Elia

INVOICE

39864

DATE

7/27/22

ULTRASONOGRAPHIC FINDINGS

- Left lateral liver mass – may be metastatic from the prior splenic pathology.

INTERPRETATION OF THE FINDINGS & FURTHER RECOMMENDATIONS

FNA could be considered or direct left lateral lobectomy. Either metastatic disease from the splenic pathology or primary hepatic carcinoma.





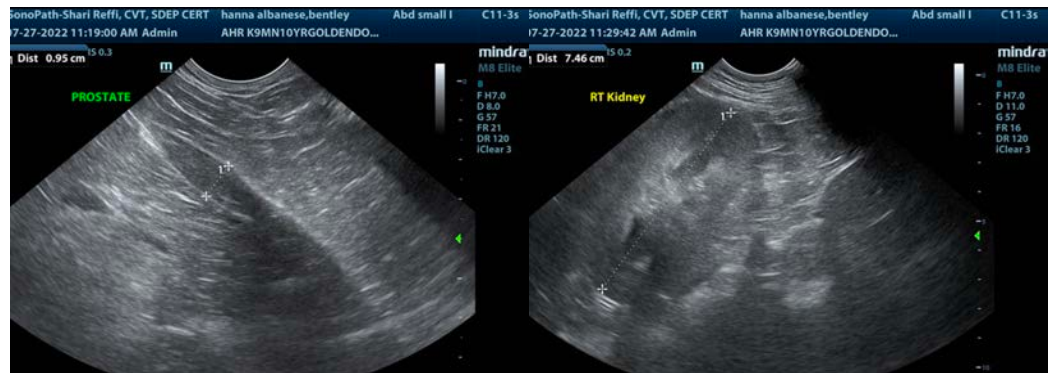

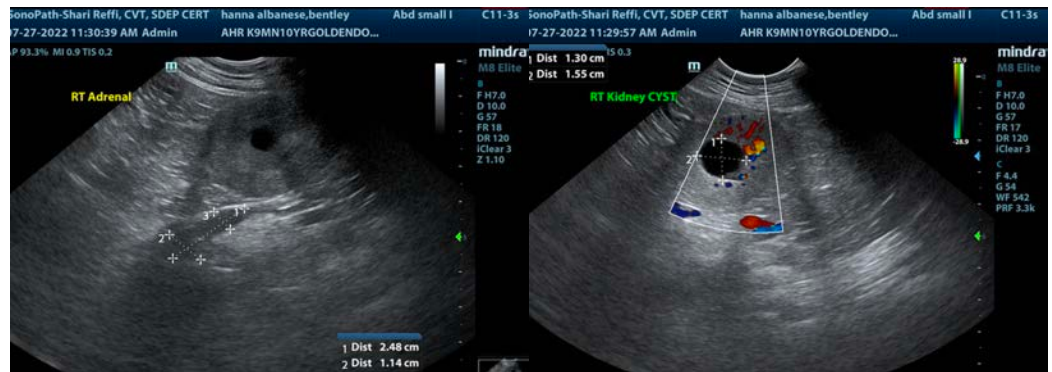

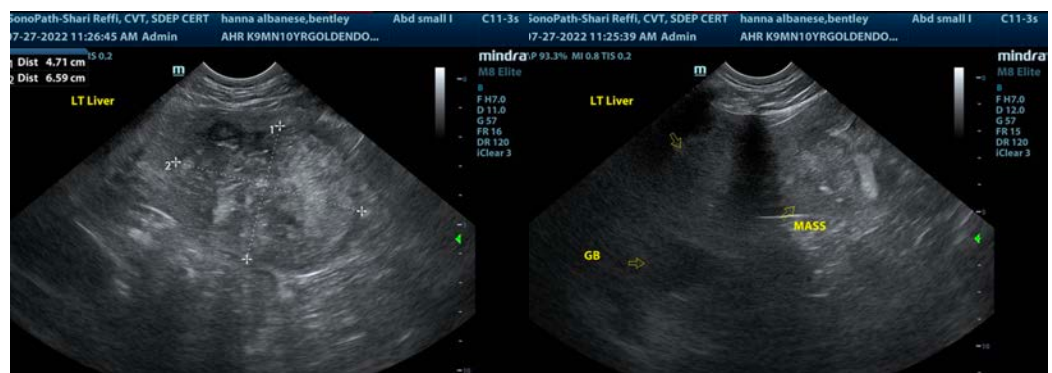

PATIENT

Bentley Hanna-Albanese

SPECIES

Canine

BREED

Goldendoodle

SEX

Neutered Male

AGE

10 Years

WEIGHT

88.2 Pounds

INTERPRETED BY

Eric Lindquist, DMV
DABVP, Cert. IVUSS

IMAGING PERFORMED BY

Shari Reffi, CVT

HOSPITAL NAME

AH of Roxbury

REFERRING VET

Dr. Elia

INVOICE

39864

DATE

7/27/22



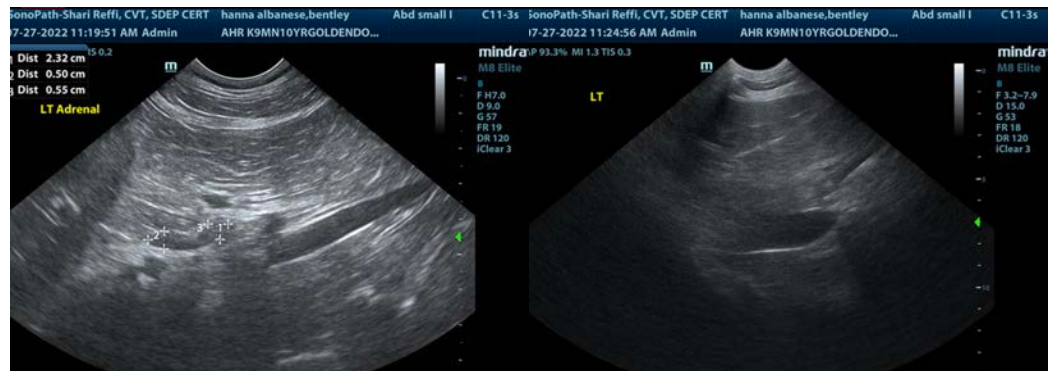

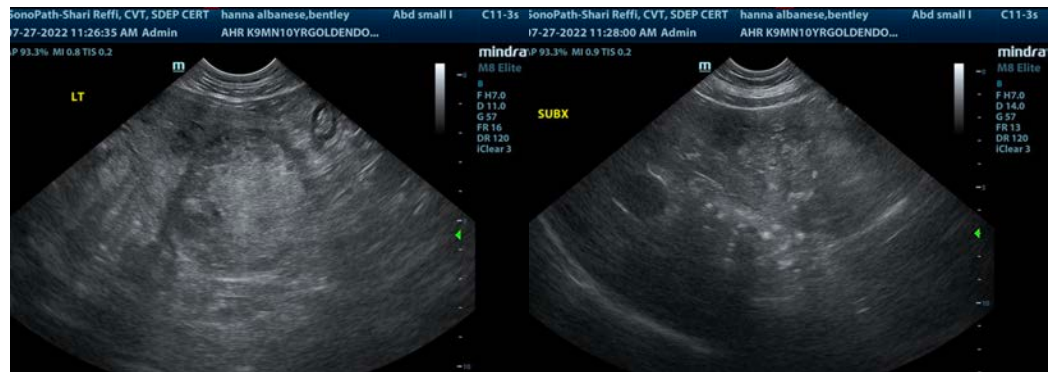

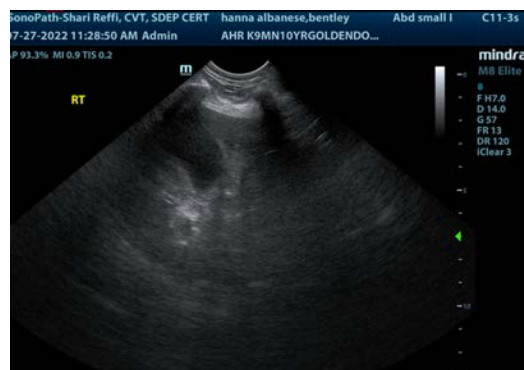

The information and recommendations provided are based on the images presented by the referring veterinarian/sonographer. No evaluation can be communicated regarding pathology that was not visible in the image/video clips provided.

Thank you for this referral. If the clinical or image interpretation does not parallel your findings or if I can be of any further assistance please contact me.

Eric Lindquist, DMV, DABVP, Cert. IVUSS, CEO of SonoPath.com

info@SonoPath.com