IMAGING PERFORMED BY

IntraPet.com

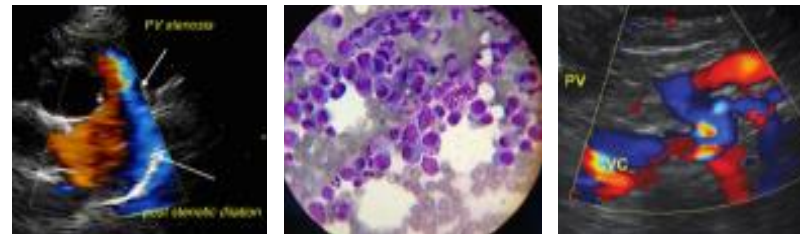

SonoPath
Clinical Sonography & Telecytology
EDUCATIONAL TELECONSULTATION SERVICES™
1-800-838-4268 info@sonopath.com SonoPath.com

DATE

7/17/23

PATIENT

Gwen Delair

SPECIES

Feline

BREED

DSH

SEX

Spayed Female

AGE

1/24/17

WEIGHT

8.4 Pounds

INTERPRETED BY

Eric Lindquist, DMV
DABVP, Cert. IVUSS

HOSPITAL NAME

Pleasantville AH of
Fallston

REFERRING VET

Dr. Gounaris

INVOICE

23427

PRESENTING CLINICAL SIGNS

History: Chronic GI signs of inappetence, vomiting, very intermittent, responds sometimes to Cerenia. Blood tests October 2022 normal.

Current Medications: Cerenia 4mg 7/15/23.
Radiographs: See attached.
Date of Previous IntraPet Ultrasound: No previous.
Sedation: Not required to complete full diagnostic ultrasound.
Stat Report: Not requested.
Imaging Performed By: Rachel Brilhart, RDMS.

ULTRASONOGRAPHIC EXAMINATION OF THE ABDOMEN

Urinary System

The **urinary bladder**, trigone, and pelvic urethra presented normal thicknesses and normal tone. The ureters were not visible which is normal. No uroliths or sediment were visualized and anechoic urine was present. No evidence of inflammatory or neoplastic changes were noted. Ureteral papillae were normal.

The **kidneys** revealed normal size and structure, corticomedullary definition and ratio for this age. The cortices presented largely uniform texture with normal echogenic relationship to liver and spleen. Medullary structure differed distinctly from the cortex and no evidence of pelvic dilation was present. The capsules were acceptably uniform without significant irregularities. The right kidney measured 3.52 cm. The left kidney measured 4.05 cm.

Adrenal Glands

The **left adrenal gland** was visualized and recognized as having normal shape, size, position and echogenicity for this breed. The phrenic vasculature, glandular echogenicity and detail were unremarkable. Capsule, cortex, and medullary definition were normal for this age patient. The left adrenal gland measured 0.43 cm.

The region of the **right adrenal gland** revealed no evident pathology.

Spleen

The **spleen** presented a smooth homogeneous parenchyma hyperechoic to liver and renal cortical parenchyma. The capsule was smooth without noticeable expansion or deviation from within the spleen or adjacent pathology. The splenic vasculature demonstrated normal volume without signs of congestion or thrombosis. No sonographic evidence of acute or chronic inflammatory, neoplastic, or infarctual changes were noted.

Liver

The **liver** images submitted revealed subjectively normal liver size, contour, and structure. Parenchymal echogenicity was naturally coarse and hypoechoic to the spleen. Vascular and biliary tracts were of normal volume with no evidence of congestion. The gallbladder presented acceptably thin walls with primarily anechoic content. The cystic and common bile ducts were normal. No pathological hepatic lymphadenopathy was evident. No overt structural evidence of inflammatory, infiltrative or regenerative pathology was evident.

Gastrointestinal

The **gastrointestinal** presentation revealed mild uniform prominence of the gastric mucosa as well as areas of "ropey" small intestinal wall. Muscularis/mucosal ratio was 1:1. Intestinal wall thickness measured up to 0.36 cm. The intestinal submucosa was slightly irregular, thickened and hyperechoic suggestive of low grade, chronic disease. No concerning lymphadenopathy was visible. No evidence of obstruction was present. Chronic inflammatory bowel disease is likely with a low possibility of an early neoplastic event such as lymphoma. Full thickness tissue biopsies via open laparotomy, ideally guided by intraoperative ultrasound in order to obtain the most representative mural sample, would be necessary to rule out this possibility.

Pancreas

The **pancreas** was enlarged, hypoechoic and irregular with dilated duct at 0.12 cm. The left limb of the pancreas measured 1.28 cm. Coarse architecture was noted. Mild enhanced mesentery was noted around the pancreas.

Free Abdomen

The mesenteric **lymph nodes** (an example measured 1.4 cm x 0.45 cm) presented normal length to width ratio with slight, swollen contour. There was no loss of parenchymal detail. This is most consistent with reactive lymphadenitis or lymphatic hyperplasia.

ULTRASONOGRAPHIC FINDINGS

- Diffuse intestinal thickening without neoplastic criteria. Hypertrophied muscularis.
- Reactive mesenteric lymph nodes
- Prominent irregular pancreas

INTERPRETATION OF THE FINDINGS & FURTHER RECOMMENDATIONS

Inflammatory bowel/pancreatitis is likely. Full thickness GI biopsies would be ideal for further definition if clinical signs are resistant to medical management. A clinical trial of the following may prove effective. Pain management is warranted if discomfort is present upon digital palpation in the subxiphoid region. Underlying infectious agents such as toxoplasmosis and bartonella should be evaluated.

Triaditis/Pancreatitis protocol

Part or all of this protocol may be considered based on your clinical impression of the patient:
Recommend pain management when anorexic with **Buprenorphine** (0.01-0.02 mg/kg IM or SC), clinical trial of **Zithromax** (50 mg sid/cat x 10 days, 3 weeks if bartonella +), **Prednisolone** (0.5-2 mg/kg tapering over 1 week to minimal effective dose), and **B12 injections** if weight loss (Cyanobalamine 250 mcg sub-q once-weekly x six weeks, then every other week for six weeks and then once-monthly, long-term if necessary), **novel-protein or hydrolyzed diet (***Hydrolyzed diets have been shown to be more effective in dietary intolerance case management compared to hypoallergenic diets***)** or the **magical Purina DM** (changing protein source is crucial and may need rotation every 6 months if clinical signs recur) Diet trials is a whatever works phenomenon. If vomiting becomes a persistent issue then endoscopy would be warranted and/or recheck sonogram to assess more emerging disease. One diet does not work for all patients so different trials may be necessary or protein source rotation every 6 months as new sensitivities develop.

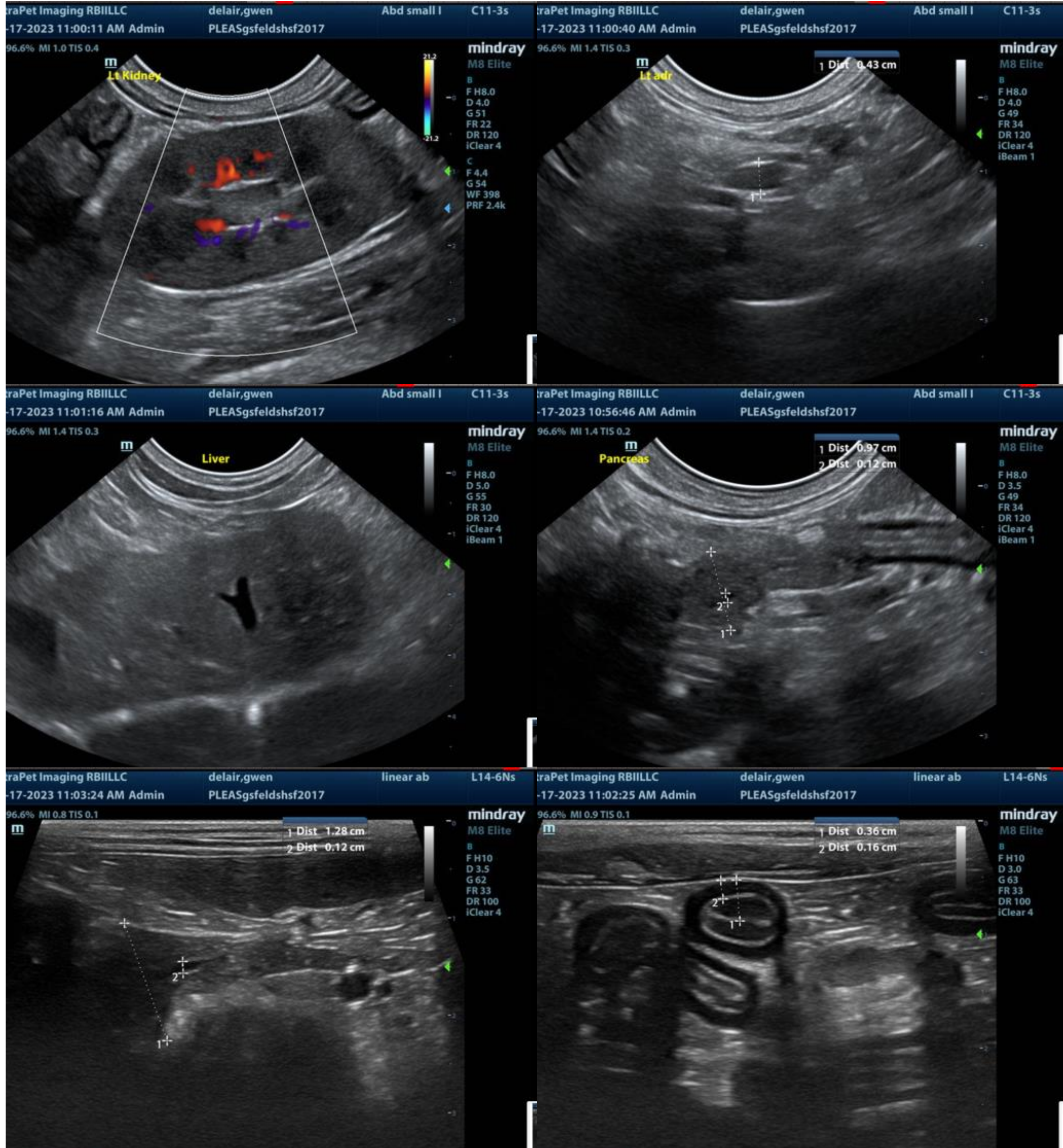

traPet Imaging RBIILLC
delair,gwen
Abd small I
C11-3s
-17-2023 11:00:11 AM Admin
PLEASgsfeldshsf2017
mindray
M8 Elite
Lt Kidney
-17-2023 11:00:40 AM Admin
Lt adr
1 Dist 0.43 cm
-17-2023 11:01:16 AM Admin
Liver
-17-2023 10:56:46 AM Admin
Pancreas
1 Dist 0.97 cm
2 Dist 0.12 cm
linear ab
L14-6Ns
-17-2023 11:03:24 AM Admin
1 Dist 1.28 cm
2 Dist 0.12 cm
-17-2023 11:02:25 AM Admin
1 Dist 0.36 cm
2 Dist 0.16 cm

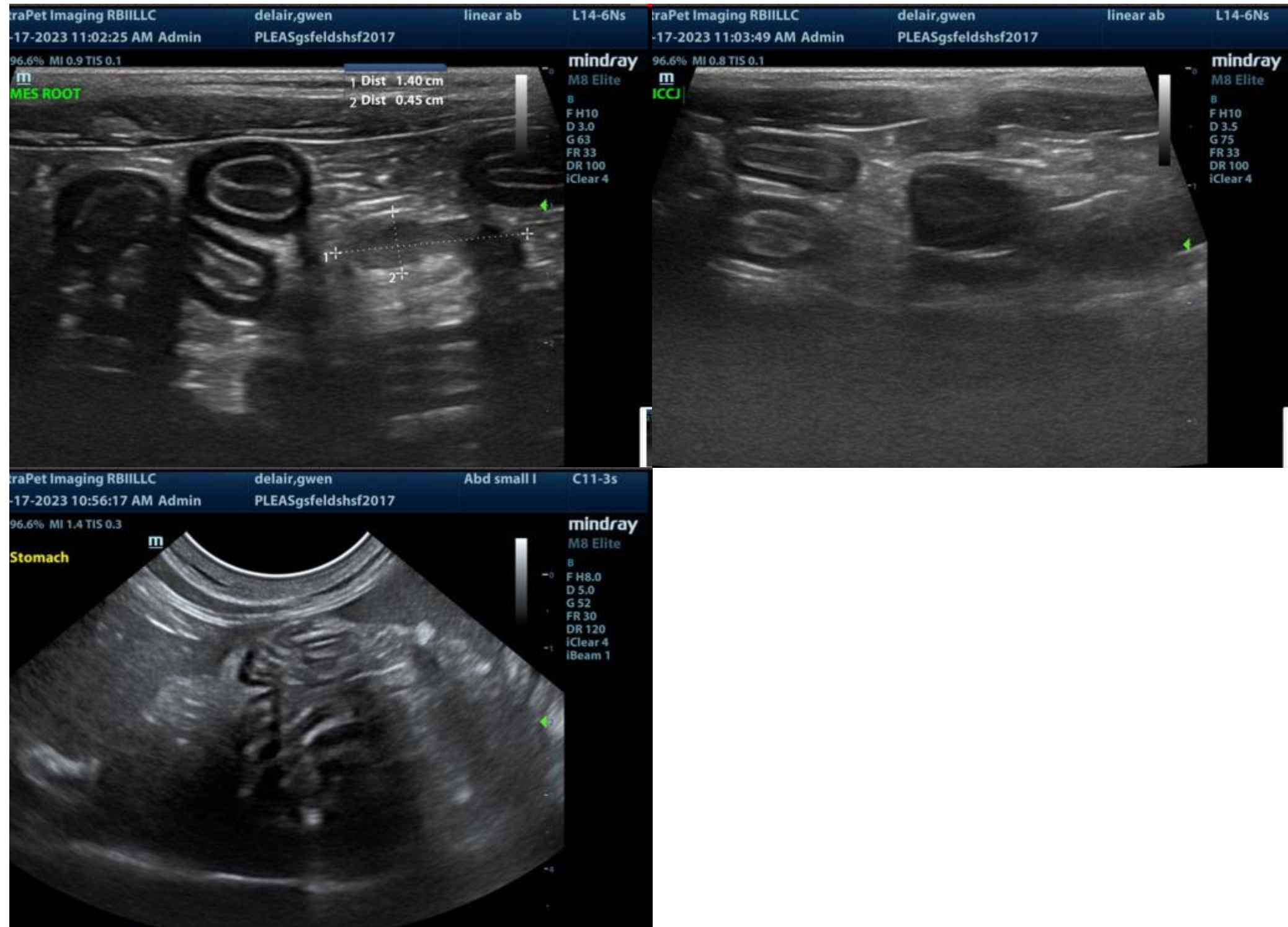

The information and recommendations provided are based on the images presented by the referring veterinarian/sonographer. No evaluation can be communicated regarding pathology that was not visible in the image/video clips provided.

Thank you for this referral. If the clinical or image interpretation does not parallel your findings or if I can be of any further assistance please contact me.

Eric Lindquist, DMV, DABVP, Cert. IVUSS, CEO of SonoPath.com
info@SonoPath.com