



PATIENT

Brobee Romaniuk

SPECIES

Feline

BREED

DSH

SEX

Neutered Male

AGE

7 Years 10 Months

WEIGHT

18.3 Pounds

INTERPRETED BY

Eric Lindquist, DMV,
DABVP (Canine &
Feline), Cert. IVUSS

IMAGING PERFORMED BY

Rebecca Hamilton

HOSPITAL NAME

Rondout Valley AH, NY

REFERRING VET

Dr. Laux

INVOICE

37334

DATE

6/3/26

PRESENTING CLINICAL SIGNS

History: Pleural and abdominal effusion. No cardiac murmur or arrhythmia heard. Anorexia. Blood Pressure 150, 160, 158

Abnormal PE/Chem/CBC/UA Results: HCT 25, WBC 17.2, Neut 11.6, Gluc 210

ULTRASONOGRAPHIC EXAMINATION OF THE ABDOMEN

Urinary System

The **urinary bladder**, trigone, and pelvic urethra presented normal thicknesses and normal tone. The ureters were not visible which is normal. No uroliths or sediment were visualized and anechoic urine was present. No evidence of inflammatory or neoplastic changes was noted. Ureteral papillae were normal.

The **kidneys** revealed normal size and structure, corticomedullary definition and ratio for this age. The cortices presented largely uniform texture with normal echogenic relationship to liver and spleen. Medullary structure differed distinctly from the cortex, and no evidence of pelvic dilation was present. The capsules were acceptably uniform without significant irregularities. The left kidney measured 4.0 cm. The right kidney measured 4.2 cm.

Adrenal Glands

Both **adrenal glands** were visualized and recognized as having normal shape, size, position and echogenicity for this breed. The phrenic vasculature, glandular echogenicity and detail were unremarkable. Capsule, cortex, and medullary definition were normal for this age patient. The left adrenal gland measured 0.33 cm. The right adrenal gland measured 0.46 cm.

Spleen

The **spleen** was enlarged, hypoechoic and folded upon itself. Mild free fluid was noted adjacent to the spleen. The spleen measured 1.2 cm in width.

Liver

The **liver** was swollen and revealed coarse architecture. The gallbladder and common bile duct were unremarkable.

Gastrointestinal

Variable **gastrointestinal** thickening was noted.

Pancreas

The base and limbs of the **pancreas** were observed to be largely isoechoic to surrounding omental fat. Pancreatic duct and capsular contour were acceptably normal and parenchyma respected normal curvilinear patterns. No overt evidence of active inflammatory or neoplastic disease was noted.

Free Abdomen



PATIENT

Brobee Romaniuk

SPECIES

Feline

BREED

DSH

SEX

Neutered Male

AGE

7 Years 10 Months

WEIGHT

18.3 Pounds

INTERPRETED BY

Eric Lindquist, DMV,
DABVP (Canine & Feline), Cert. IVUSS

IMAGING PERFORMED BY

Rebecca Hamilton

HOSPITAL NAME

Rondout Valley AH, NY

REFERRING VET

Dr. Laux

INVOICE

37334

DATE

6/3/26

A mild amount of **free fluid** was noted in the abdomen. Some nodular omental changes were noted. An undifferentiated **mass** was noted in the mid abdomen, measuring up to 4.0 cm.

Other

A large amount of **pleural effusion** was noted with lung consolidations and an overt lung mass.

ULTRASONOGRAPHIC FINDINGS

- Multicentric neoplasia involving undifferentiated abdominal mass, likely of lymph node origin.
- Irregular spleen
- Pleural effusion and ascites
- Overt lung mass
- Swollen liver with coarse architecture
- Variable GI thickening

INTERPRETATION OF THE FINDINGS & FURTHER RECOMMENDATIONS

Prognosis is poor. FNA of the mass and spleen and pleurocentesis and cytospin are indicated.





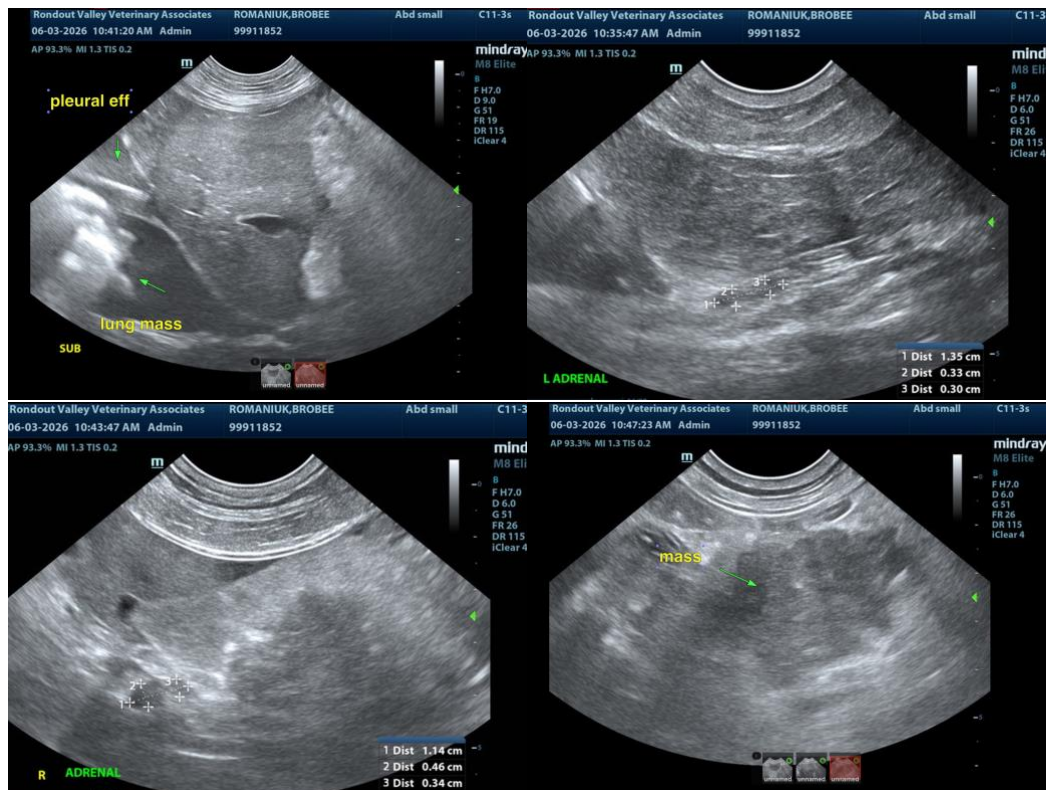

PATIENT

Brobee Romaniuk

SPECIES

Feline

BREED

DSH

SEX

Neutered Male

AGE

7 Years 10 Months

WEIGHT

18.3 Pounds

INTERPRETED BY

Eric Lindquist, DMV,
 DABVP (Canine &
 Feline), Cert. IVUSS

IMAGING PERFORMED BY

Rebecca Hamilton

HOSPITAL NAME

Rondout Valley AH, NY

REFERRING VET

Dr. Laux

INVOICE

37334

DATE

6/3/26



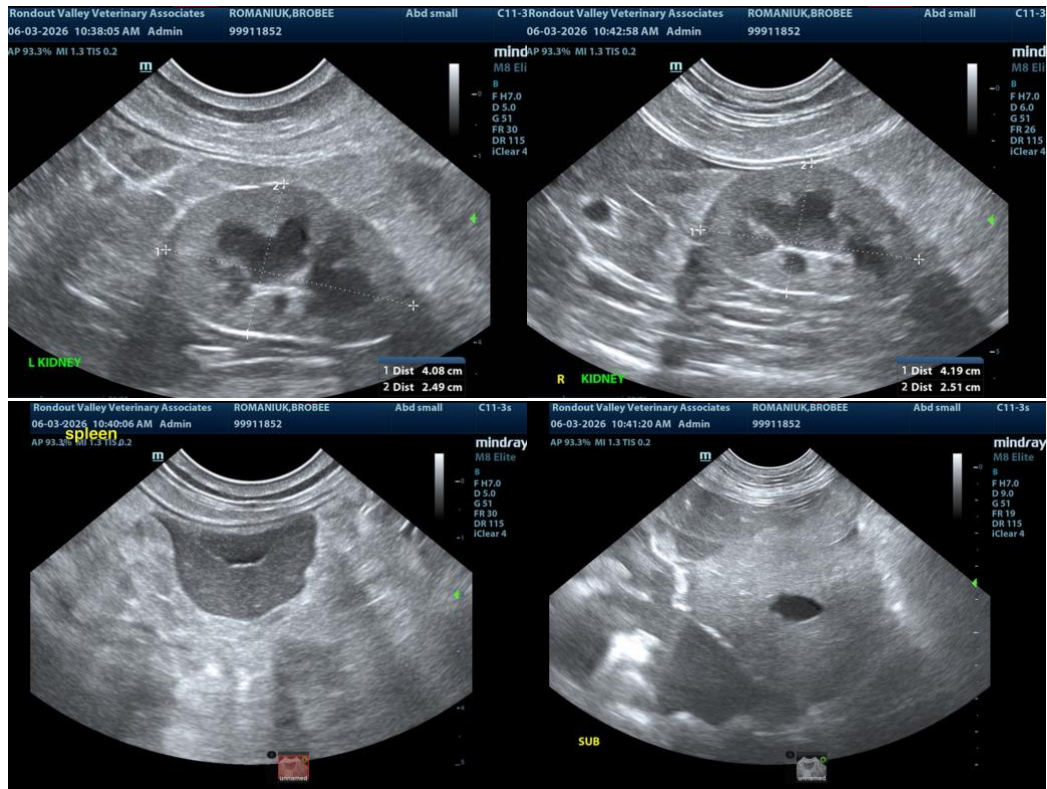

The information and recommendations provided are based on the images presented by the referring veterinarian/sonographer. No evaluation can be communicated regarding pathology that was not visible in the image/video clips provided.

Thank you for this referral. If the clinical or image interpretation does not parallel your findings or if I can be of any further assistance please contact me.

Eric Lindquist, DMV, DABVP(CFM), Cert. IVUSS,
 CEO, Owner, Founder -- SonoPath.com
info@SonoPath.com