



PATIENT PRESENTING CLINICAL SIGNS

Mimi Guay Inappetence and lethargy. On Prednisolone EOD, Mirtazapine and SQ fluids SID.
Abnormal PE/Chem/CBC/UA Results: PE: BCS 4/9 RADS: stomach appears full but owner reports pet isn't eating. R side of liver appears enlarged. CBC/Chem/T-4 (5/19/22): Plt 134k, Lipase slt elevated. cPLI: Abnormal

SPECIES

Feline

ULTRASONOGRAPHIC EXAMINATION OF THE ABDOMEN

BREED *Urinary System*

DSH

The **urinary bladder**, trigone, and pelvic urethra presented normal thicknesses and normal tone. The ureters were not visible which is normal. No uroliths or sediment were visualized and anechoic urine was present. No evidence of inflammatory or neoplastic changes were noted. Ureteral papillae were normal. The pelvic urethra was imaged 2.0 cm beyond the cystourethral junction.

SEX

Spayed Female

The **kidneys** revealed largely normal size and structure, corticomedullary definition and ratio (cortex 1/3 of medulla) were essentially maintained with some age-related loss of curvilinear patterns regarding the capsule and C/M junction. The cortices presented largely uniform texture with some increased echogenicity expected for his age patient. Medullary structure differed distinctly from that of the cortex and no evidence of pelvic dilation was present. The left kidney measured 3.93 cm with pinpoint mineralizations. The right kidney measured 4.03 cm.

AGE

14 Years

WEIGHT

8.5 Pounds

Adrenal Glands

Both **adrenal glands** were visualized and recognized as having normal shape, size, position and echogenicity for this breed. The phrenic vasculature, glandular echogenicity and detail were unremarkable. Capsule, cortex, and medullary definition were normal for this age patient. The left adrenal gland measured 0.30 cm. The right adrenal gland measured 0.40 cm.

INTERPRETED BY

Eric Lindquist, DMV

Spleen

DABVP, Cert. IVUSS

The **spleen** was mildly enlarged with slight scalloping contour, measuring 1.1 cm.

IMAGING PERFORMED BY

Dr. Ebersole

Liver

The **liver** was uniform, slightly enlarged. The gallbladder and common bile duct were unremarkable.

HOSPITAL NAME

Scanvet

Gastrointestinal

The **stomach** itself was unremarkable. Variable minor intestinal thickening noted. Areas of minor muscularis hypertrophy present. The transverse colon revealed wall thickness of 0.67 cm with loss of mural detail.

REFERRING VET

Dr. Giroux

Pancreas

The base and limbs of the **pancreas** were observed to be largely isoechoic to surrounding omental fat. Some parenchymal remodeling, however, with mild deviation from curvilinear normalcy was observed. Pancreatic duct and capsular irregularities were present consistent with age related changes. If pain upon imaging (+ Murphy sign) was present or if the patient is focally painful in subxyphoid palpation then low-grade smoldering chronic pancreatitis should be suspected.

INVOICE

39121

PRIMARY FINDINGS

DATE

6/29/22

- Minor intestinal and colonic thickening
- Splenic enlargement



PATIENT

- Slight hepatic enlargement

Mimi Guay

SECONDARY FINDINGS

- Age related renal and pancreatic changes

SPECIES

Feline

BREED

DSH

SEX

Spayed Female

AGE

14 Years

WEIGHT

8.5 Pounds



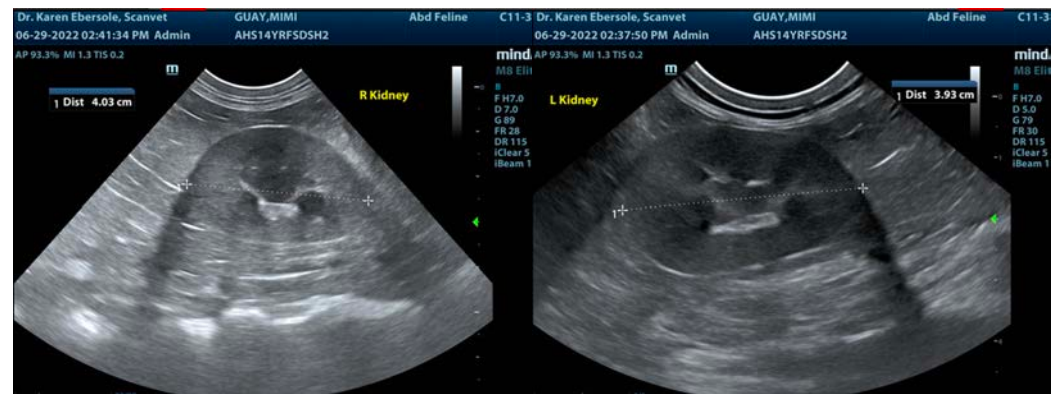

INTERPRETED BY

Eric Lindquist, DMV

DABVP, Cert. IVUSS



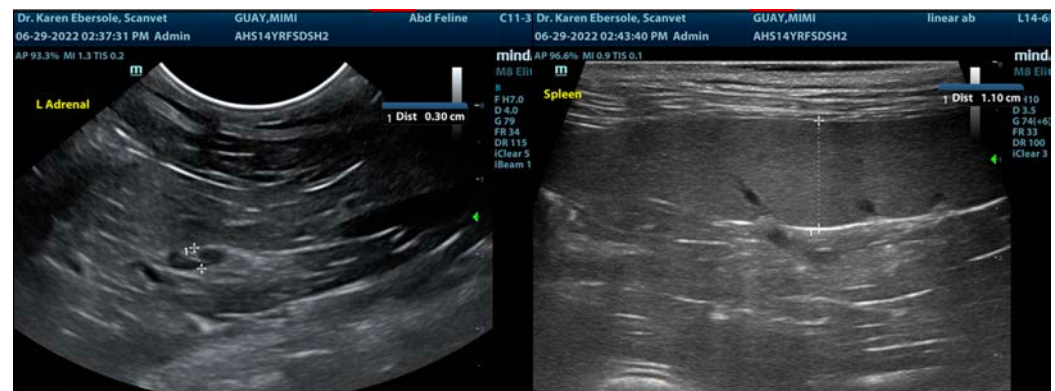

IMAGING PERFORMED BY

Dr. Ebersole

HOSPITAL NAME

Scanvet

REFERRING VET

Dr. Giroux



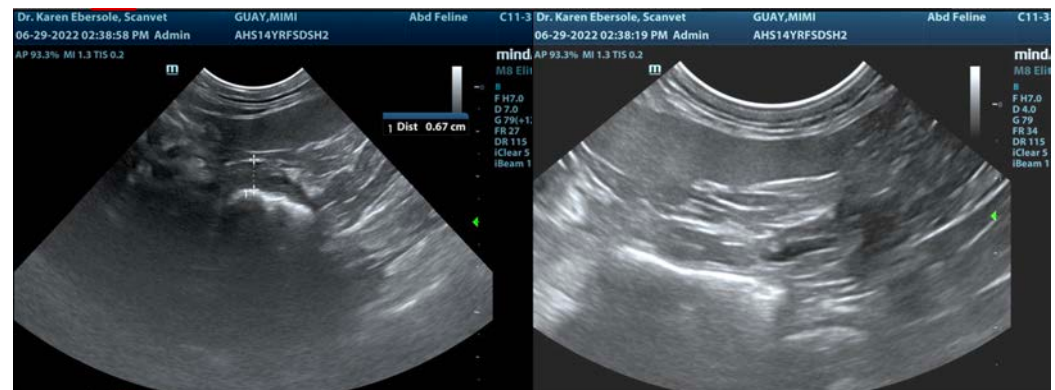

INVOICE

39121

DATE

6/29/22



PATIENT

Mimi Guay

SPECIES

Feline

BREED

DSH

SEX

Spayed Female

AGE

14 Years

WEIGHT

8.5 Pounds

INTERPRETED BY

Eric Lindquist, DMV

DABVP, Cert. IVUSS

IMAGING PERFORMED BY

Dr. Ebersole

HOSPITAL NAME

Scanvet

REFERRING VET

Dr. Giroux

INVOICE

39121

DATE

6/29/22



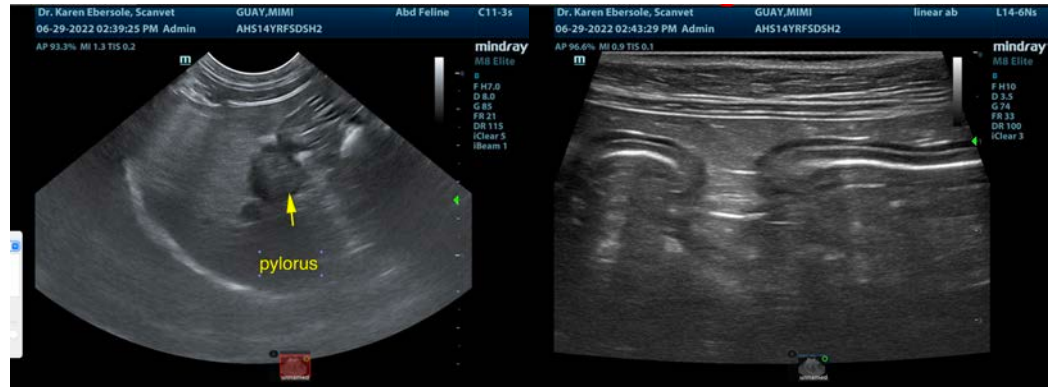

The information and recommendations provided are based on the images presented by the referring veterinarian/sonographer. No evaluation can be communicated regarding pathology that was not visible in the image/video clips provided.

Thank you for this referral. If the clinical or image interpretation does not parallel your findings or if I can be of any further assistance please contact me.

Eric Lindquist, DMV, DABVP, Cert. IVUSS, CEO of SonoPath.com

info@SonoPath.com