



**PATIENT**

Boomer Patton

**SPECIES**

Canine

**BREED**

Walker Hound

**SEX**

Neutered male

**AGE**

5 years

**WEIGHT**

65 lbs

**PRESENTING CLINICAL SIGNS**

History: ventral cervical swelling - R side  
 Abnormal PE/Chem/CBC/UA Results: submitted sample for culture and sens cytology - pyogranulomatous inflammation

**ULTRASONOGRAPHIC EXAMINATION**

A 5.0 x 5.0 cm, fluid filled, echogenic viscus was noted with granulation bed. This is consistent with abscessation. The visible thyroid lobes were unremarkable. The trachea and esophagus were unremarkable. Echogenic foci are present within the abscess. This may represent partially disruptive foreign matter. The abscess appears to be localized in the subcutaneous space and does not appear to involve any major organ.

**ULTRASONOGRAPHIC FINDINGS**

Subcutaneous abscessation with minor, echogenic foci, possible degenerating foreign matter may be present.

**INTERPRETATION OF THE FINDINGS & FURTHER RECOMMENDATIONS**

I recommend surgical intervention with complete aperture and abscessation curettage or surgical removal of the abscess. There is no suspicion of neoplasia.

**INTERPRETED BY**

Eric Lindquist, DMV  
 DABVP, Cert. IVUSS

**IMAGING PERFORMED BY**

Dr. Waffle

**HOSPITAL NAME**

Torch Lake VC

**REFERRING VET**

Dr. Waffle

**INVOICE**

31341

**DATE**

6/29/22

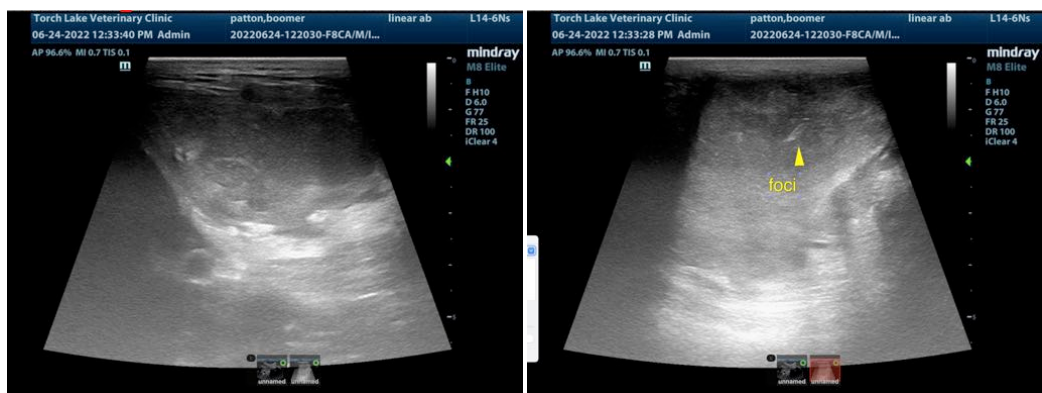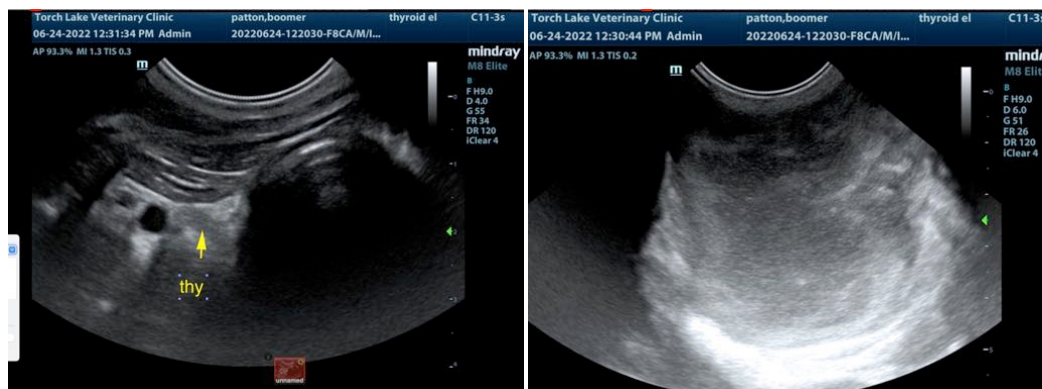



**PATIENT**

Boomer Patton

**SPECIES**

Canine

**BREED**

Walker Hound

**SEX**

Neutered male

**AGE**

5 years

**WEIGHT**

65 lbs

**INTERPRETED BY**

Eric Lindquist, DMV  
DABVP, Cert. IVUSS

**IMAGING  
PERFORMED BY**

Dr. Waffle

**HOSPITAL NAME**

Torch Lake VC

**REFERRING VET**

Dr. Waffle

**INVOICE**

31341

**DATE**

6/29/22

The information and recommendations provided are based on the images presented by the referring veterinarian/sonographer. No evaluation can be communicated regarding pathology that was not visible in the image/video clips provided.

Thank you for this referral. If the clinical or image interpretation does not parallel your findings or if I can be of any further assistance please contact me.

**Eric Lindquist**, DMV, DABVP, Cert. IVUSS, CEO of SonoPath.com  
info@SonoPath.com