



PATIENT PRESENTING CLINICAL SIGNS

Bentley Russo History: check for testicles

SPECIES ULTRASONOGRAPHIC EXAMINATION OF THE ABDOMEN

Canine Images of the inguinal region revealed normal fat and iliac trifurcation. There was no evidence of retained testicles.

BREED

Golden Retriever

SEX

Male

AGE

11 months

WEIGHT

77.5 lbs



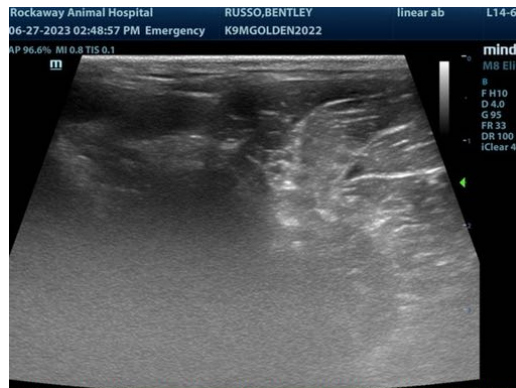

INTERPRETED BY

Eric Lindquist, DMV
DABVP, Cert. IVUSS

IMAGING PERFORMED BY

Jenn

The information and recommendations provided are based on the images presented by the referring veterinarian/sonographer. No evaluation can be communicated regarding pathology that was not visible in the image/video clips provided.

Thank you for this referral. If the clinical or image interpretation does not parallel your findings or if I can be of any further assistance please contact me.

Eric Lindquist, DMV, DABVP, Cert. IVUSS, CEO of SonoPath.com
info@SonoPath.com

HOSPITAL NAME

Rockaway AH

REFERRING VET

Dr. Maniar

INVOICE

47976

DATE

6/27/23