

PATIENT

Bubs Lenehan

PRESENTING CLINICAL SIGNS

History: History of Urethral Blockage and uroabdomen.

SPECIES

Feline

ULTRASONOGRAPHIC EXAMINATION OF THE ABDOMEN

Urinary System

BREED

Domestic Shorthair

The **urinary bladder**, trigone, and pelvic urethra presented normal thicknesses and normal tone. No uroliths or sediment were visualized and anechoic urine was present. No evidence of inflammatory or neoplastic changes was noted. Ureteral papillae were normal. Some side lobar artifact was noted in the far field and not pathological.

SEX

Neutered male

The left **kidney** presented moderate hydronephrosis with ureteral stricture. Hydronephrosis measured 4.0 cm. The left kidney measured 3.9 cm with hydronephrosis of 2.5 cm. The right kidney was structurally unremarkable with slight mineralization. The right kidney measured 4.37 cm.

AGE

1 year

ULTRASONOGRAPHIC FINDINGS

Left ureteral stricture with secondary hydronephrosis. No visible calculi.

WEIGHT

9.8 lbs

Normal lower urinary tract.

INTERPRETED BY

Eric Lindquist, DMV
DABVP, Cert. IVUSS

INTERPRETATION OF THE FINDINGS & FURTHER RECOMMENDATIONS

Referral for surgical intervention, potential stent or SUB placement would be appropriate. The left kidney likely has significant function as significant relatively normal cortices were present.

IMAGING PERFORMED BY

Erin Baum LVT

HOSPITAL NAME

Brunswick VH

REFERRING VET

Dr. Lamora

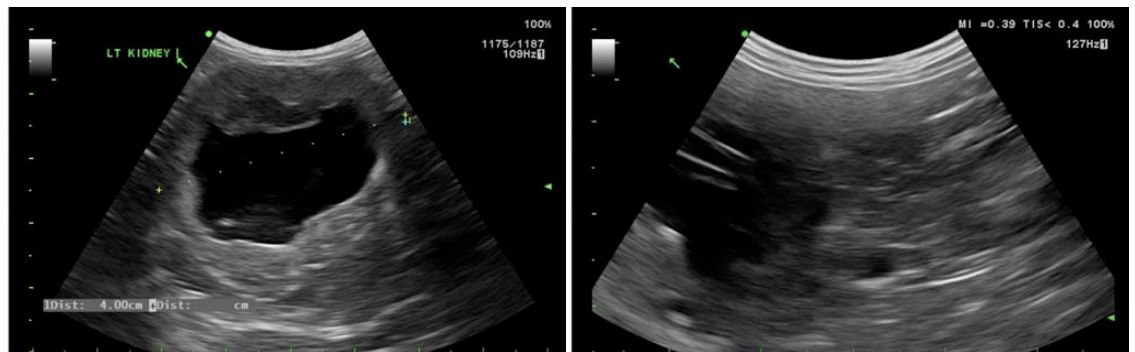

INVOICE

31143

DATE

6/21/22



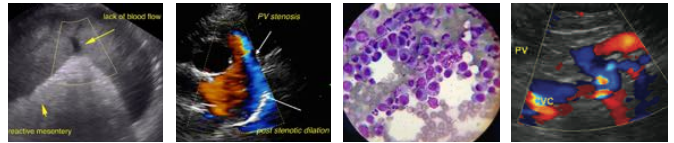

PATIENT

Bubs Lenehan

SPECIES

Feline

BREED

Domestic Shorthair

SEX

Neutered male

AGE

1 year

WEIGHT

9.8 lbs



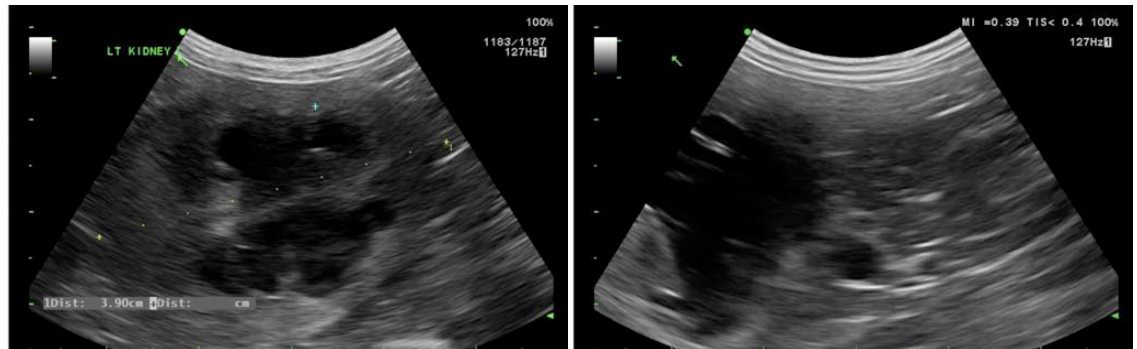

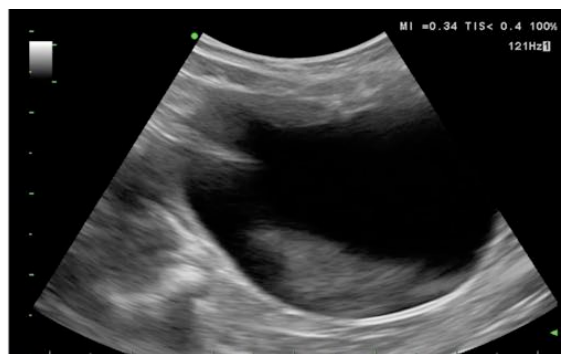

INTERPRETED BY

Eric Lindquist, DMV
DABVP, Cert. IVUSS

IMAGING PERFORMED BY

Erin Baum LVT

HOSPITAL NAME

Brunswick VH

REFERRING VET

Dr. Lamora

INVOICE

31143

DATE

6/21/22

The information and recommendations provided are based on the images presented by the referring veterinarian/sonographer. No evaluation can be communicated regarding pathology that was not visible in the image/video clips provided.

Thank you for this referral. If the clinical or image interpretation does not parallel your findings or if I can be of any further assistance please contact me.

Eric Lindquist, DMV, DABVP, Cert. IVUSS, CEO of SonoPath.com
info@SonoPath.com