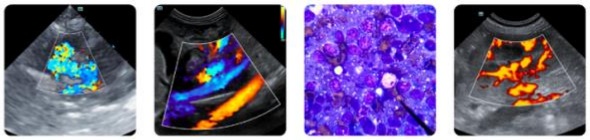

PATIENT

Elvis Curry

SPECIES

Canine

BREED

Dachshund

SEX

Neutered Male

AGE

Not Provided

WEIGHT

18 Pounds

INTERPRETED BY

Eric Lindquist, DMV, DABVP (Canine & Feline), Cert. IVUSS

IMAGING PERFORMED BY

Bill McGee, DVM, DABVP

HOSPITAL NAME

Bridgeport AH, PLLC

REFERRING VET

Jeff Harrison, DVM

INVOICE

37008

DATE

5/8/26

PRESENTING CLINICAL SIGNS

History: Presented 2 days ago in respiratory distress to the rDVM. Grade 5/6 murmur, started on pimobendan and furosemide 2 days ago. Much improved with medication. The owner did not give it this am.

ULTRASONOGRAPHIC EXAMINATION OF THE HEART

CANINE CARDIAC PARAMETERS	**MR VMAX** (m/s)	**TR VMAX** (m/s)	**LA/AO** (M-Mode)	**LA/AO** (Heart Base; Swe)	**FS** (%)	**EF** (%)	**EPSS** (cm)
NORMAL PARAMETER	4.5-5.5	<2.7	1.3	Up to 1.6	28-40	40-100	<0.6
PATIENT	5.0	--	NM	2.4	46	78	0.7
CANINE CARDIAC PARAMETERS	**HR** (BPM)	**AV VMAX** (m/s)	**PV MAX** (m/s)	**BODY WEIGHT** (lbs)	**LAD** LA MAX 4 Chamber	**LVIDd** Avg; 2D and m-mode short axis (cm)	**LVIDs** Avg; 2D and m-mode short axis (cm)
NORMAL PARAMETER	50-100	0.7-1.7	0.7-1.6				
PATIENT	178	1.10	.78	18	4.1	3.7	--

Cardiac Presentation

The echocardiogram in this patient demonstrated enlarged **left atrial** size based on 3 different LA measurement methods. Chamber volumes and echogenicity were normal. The cranial and caudal **mitral** valve leaflets presented vegetative thickening consistent with endocardiosis. Doppler indicated measurable insufficiency. The **left ventricle** presented normal thicknesses with linear contour and was not dilated nor restricted. The **myocardium** presented normal echogenicity without subjective evidence of significant fibrotic or ischemic disease. **Contractility** of the ventricular walls was adequate and in normal range for this patient evidenced by the fractional shortening measurement and subjective evaluation of the different regions of the myocardium. The **left ventricular outflow** tract demonstrated normal laminar flow and subjective structural integrity. The **right atrium** and auricle revealed normal size, structure and content. No evidence of masses was noted or chamber overload. **Tricuspid** valvular assessment demonstrated adequate linear morphology. The **right ventricle** was of normal size (1/3 diameter of LV), chordae structure, myocardial echogenicity and thickness. **Pulmonic** tract assessment revealed normal valve structure, laminar flow, and diameter (approx.1:1 pa/ao ratio). No visible **pericardial** or free pleura fluid was noted. No echographically detectable evidence of infiltrative disease was visible. The cranial **mediastinum and pericardial regions** were free of masses in the visible window.

PATIENT

Elvis Curry

SPECIES

Canine

BREED

Dachshund

SEX

Neutered Male

AGE

Not Provided

WEIGHT

18 Pounds

INTERPRETED BY

Eric Lindquist, DMV, DABVP (Canine & Feline), Cert. IVUSS

IMAGING PERFORMED BY

Bill McGee, DVM, DABVP

HOSPITAL NAME

Bridgeport AH, PLLC

REFERRING VET

Jeff Harrison, DVM

INVOICE

37008

DATE

5/8/26

ULTRASONOGRAPHIC FINDINGS

- Partially compensated stage C-1 valvular disease

INTERPRETATION OF THE FINDINGS & FURTHER RECOMMENDATIONS

Recommend continuation on Pimobendan, ensuring that pimobendan is BID dosing at 0.3 mg/kg BID and furosemide at a dose of likely 1-2 mg/kg BID (however, this should be adjusted based on clinical presentation. ACE inhibitor should be added at a dose of 0.5 mg/kg SID, progressing to BID and spironolactone at a dose of 1-2 mg/kg SID.

The heart is in a somewhat precarious state with volume overload and a heart that is working to compensate for the valvular insufficiency. Target respiratory rate is < 20 resp/minute after therapy. After initiating therapy, I recommend recheck on the clinical exam, BUN, Creatinine, USG, Chest radiographs & Blood pressure in 5-7 days. Recheck echo in 1 month. Earlier if clinical decompensation is occurring. I do not recommend anesthesia at this time until stabilization has occurred on the recommended medications. Repeat preanesthetic echo is ideal if anesthesia is eventually necessary.

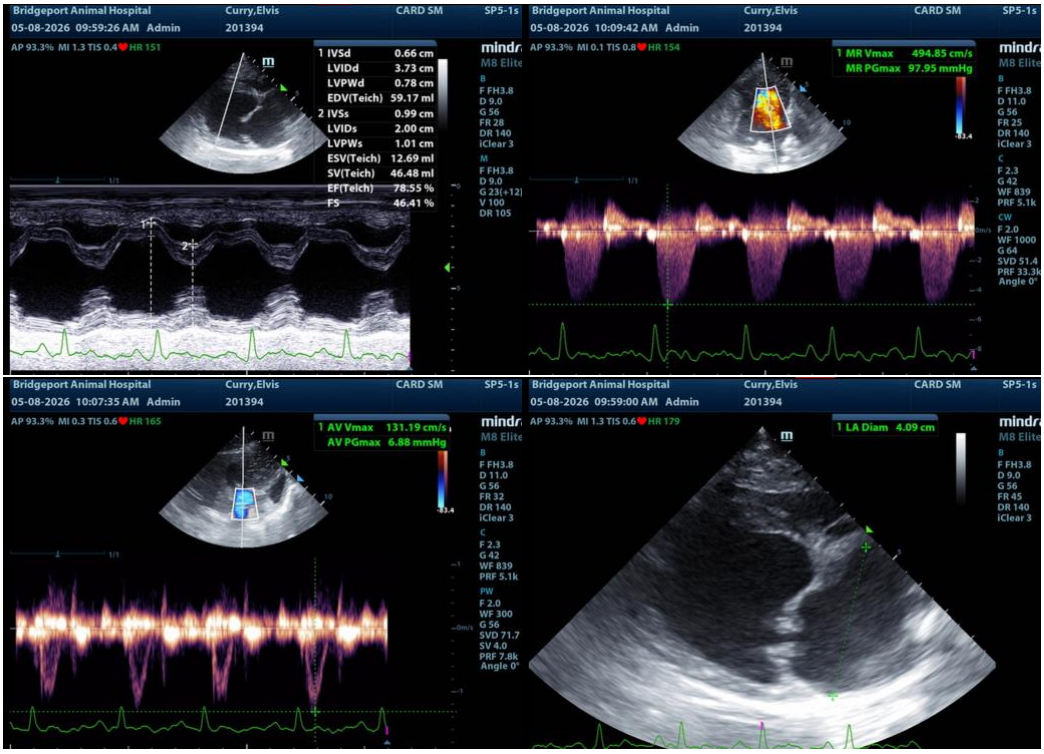

PATIENT

Elvis Curry

SPECIES

Canine

BREED

Dachshund

SEX

Neutered Male

AGE

Not Provided

WEIGHT

18 Pounds

INTERPRETED BY

Eric Lindquist, DMV, DABVP (Canine & Feline), Cert. IVUSS

IMAGING PERFORMED BY

Bill McGee, DVM, DABVP

HOSPITAL NAME

Bridgeport AH, PLLC

REFERRING VET

Jeff Harrison, DVM

INVOICE

37008

DATE

5/8/26

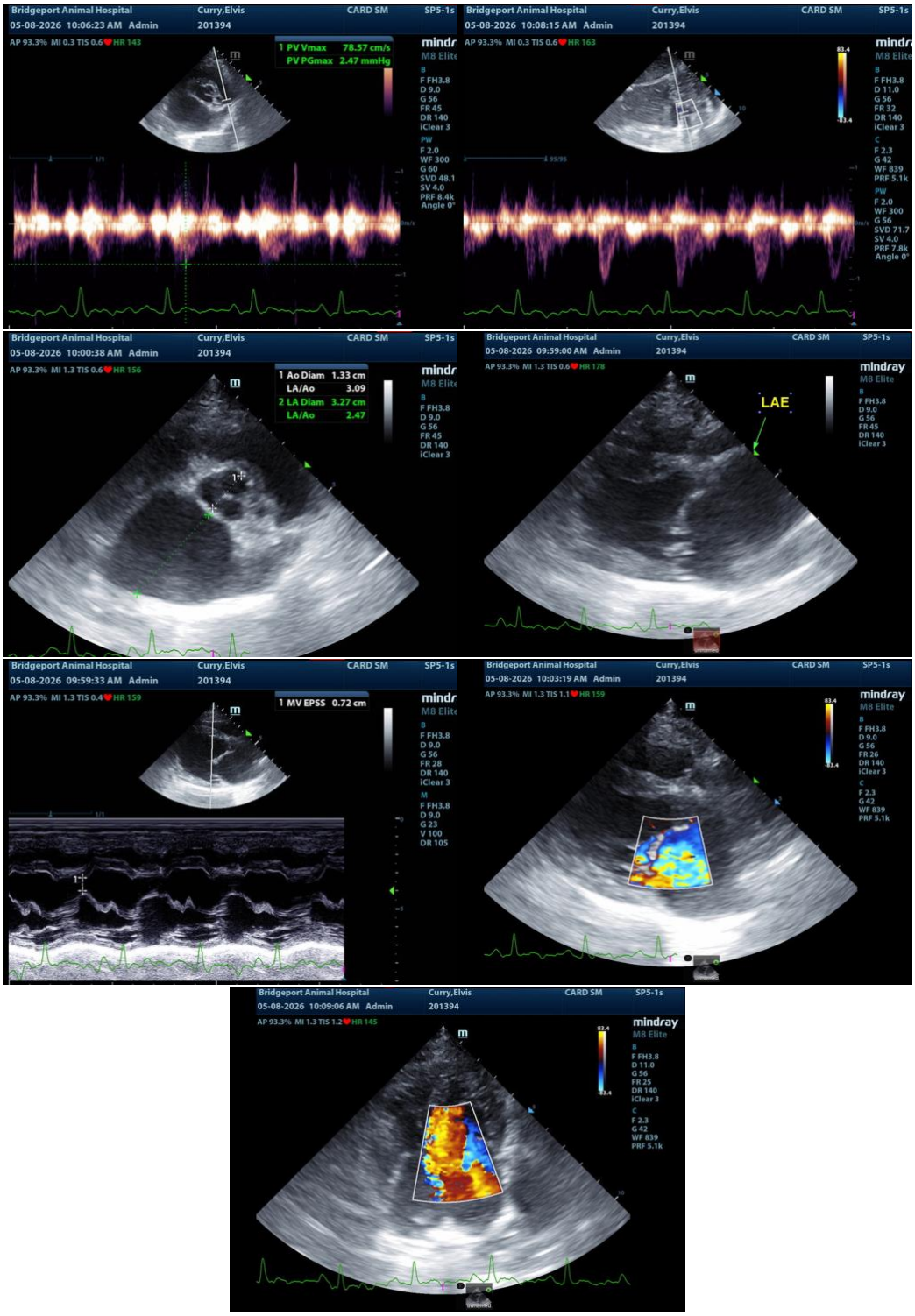

The information and recommendations provided are based on the images presented by the

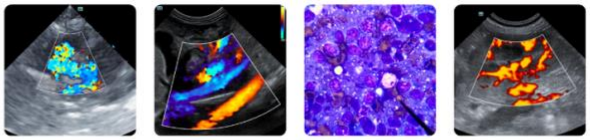

PATIENT

Elvis Curry

SPECIES

Canine

BREED

Dachshund

SEX

Neutered Male

AGE

Not Provided

WEIGHT

18 Pounds

INTERPRETED BY

Eric Lindquist, DMV, DABVP (Canine & Feline), Cert. IVUSS

IMAGING PERFORMED BY

Bill McGee, DVM, DABVP

HOSPITAL NAME

Bridgeport AH, PLLC

REFERRING VET

Jeff Harrison, DVM

INVOICE

37008

DATE

5/8/26

referring veterinarian/sonographer. No evaluation can be communicated regarding pathology that was not visible in the image/video clips provided.

Thank you for this referral. If the clinical or image interpretation does not parallel your findings or if I can be of any further assistance please contact me.

Eric Lindquist, DMV, DABVP(CFM), Cert. IVUSS,
CEO, Owner, Founder -- SonoPath.com
info@SonoPath.com