



PATIENT

Bam Bam Arthur

SPECIES

Canine

BREED

Yorkie Mix

SEX

Neutered Male

AGE

15 Years

WEIGHT

~ 7 kg

INTERPRETED BY

Eric Lindquist, DMV,
 DABVP(CFM), Cert.
 IVUSS

IMAGING PERFORMED BY

Crystal Hill

HOSPITAL NAME

The Collegewat Animal
 Hospital

REFERRING VET

Dr. Hanna

INVOICE

15862

DATE

05/06/26

PRESENTING CLINICAL SIGNS

Left hind leg swelling with bruising on inner thigh, severe hard swelling with firmness. Noted a few days ago. Has been on Meloxicam SID and Vetoryl 20mg 2 caps SID.

LIMITED ULTRASONOGRAPHIC EXAMINATION

A **leg mass** was imaged in this patient, measuring approximately 5.7 cm x 5.1 cm with hypoechoic proliferative tissue. This is strongly consistent with sarcoma. Regional inflammation was noted as well. The margins were ill-defined with regional fascial escape and may be resectable, however the mass is not completely encapsulated with margins of approximately 7.0 cm to 8.0 cm. The mass appeared to be muscle based.

ULTRASONOGRAPHIC FINDINGS

- Muscle based mass- suspect sarcoma.

INTERPRETATION OF THE FINDINGS & FURTHER RECOMMENDATIONS

FNA could be considered with CT for surgical planning or limb amputation. Abdominal sonogram is recommended to assess for metastatic disease as well as chest radiographs. Bone involvement does not appear to be an issue.

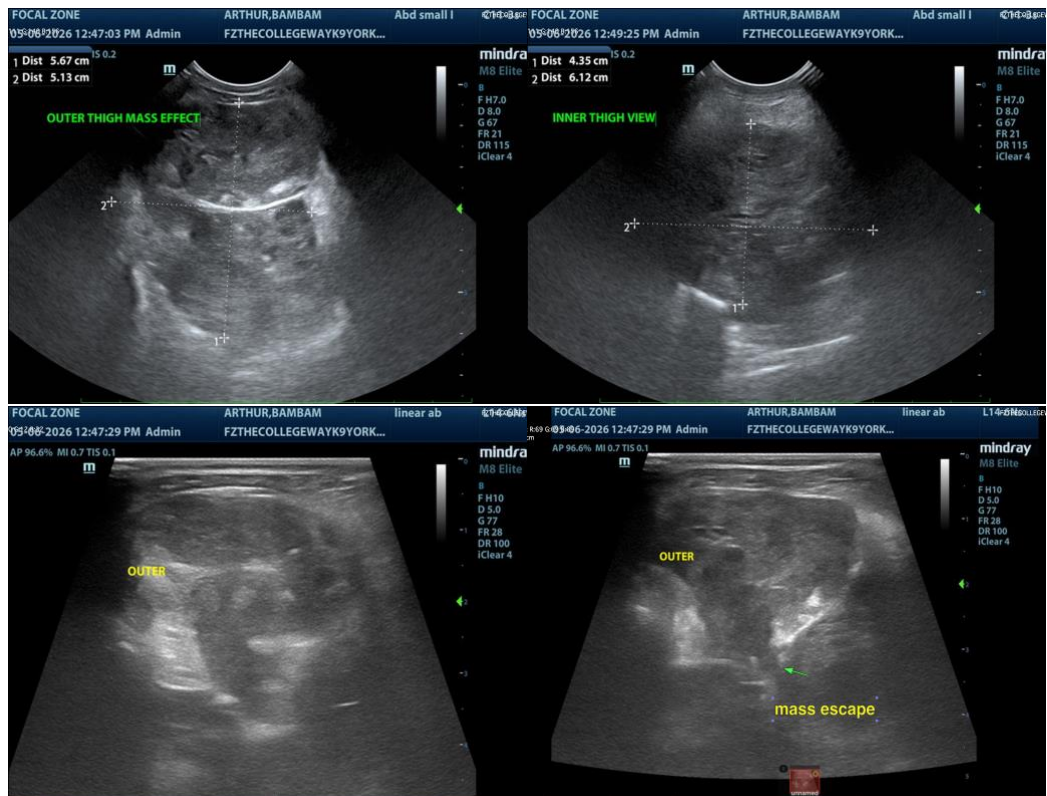

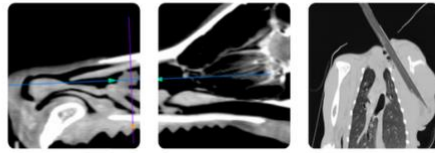

PATIENT

Bam Bam Arthur

SPECIES

Canine

BREED

Yorkie Mix

SEX

Neutered Male

AGE

15 Years

WEIGHT

~ 7 kg

INTERPRETED BY

Eric Lindquist, DMV,
DABVP(CFM), Cert.
IVUSS

**IMAGING
PERFORMED BY**

Crystal Hill

HOSPITAL NAME

The Collegewat Animal
Hospital

REFERRING VET

Dr. Hanna

INVOICE

15862

DATE

05/06/26

The information and recommendations provided are based on the images presented by the referring veterinarian/sonographer. No evaluation can be communicated regarding pathology that was not visible in the image/video clips provided.

Thank you for this referral. If the clinical or image interpretation does not parallel your findings or if I can be of any further assistance, please contact me.

Eric Lindquist, DMV, DABVP(CFM), Cert. IVUSS,

CEO, Owner, Founder -- SonoPath.com

info@SonoPath.com