



## PATIENT

Violet Domantay

## SPECIES

Feline

## BREED

DSH

## SEX

Spayed Female

## AGE

12

## WEIGHT

5.7

## INTERPRETED BY

Eric Lindquist, DMV,  
DABVP (CFM), Cert.  
IVUSS

## IMAGING PERFORMED BY

Jenn

## HOSPITAL NAME

Rockaway Animal  
Hospital

## REFERRING VET

Dr. Maniar

## INVOICE

75541

## DATE

5/29/26

## PRESENTING CLINICAL SIGNS

Recheck prev u/s 5/25/26

## ULTRASONOGRAPHIC EXAMINATION OF THE ABDOMEN

### *Urinary System*

The **urinary bladder**, trigone, and pelvic urethra presented normal thicknesses and normal tone. The ureters were not visible which is normal. No uroliths or sediment were visualized and anechoic urine was present. No evidence of inflammatory or neoplastic changes were noted. Ureteral papillae were normal.

The **kidneys** revealed largely normal size and structure, corticomedullary definition and ratio (cortex 1/3 of medulla) were essentially maintained with some age-related loss of curvilinear patterns regarding the capsule and C/M junction. The cortices presented largely uniform texture with some increased echogenicity expected for his age patient. Medullary structure differed distinctly from that of the cortex. Slight pyelectasia noted. Left kidney measured 4.16 cm. Right kidney measured 4.35 cm.

### *Adrenal Glands*

The regions of the **adrenal glands** were unremarkable.

### *Spleen*

The **spleen** presented a smooth homogeneous parenchyma hyperechoic to liver and renal cortical parenchyma. The capsule was smooth without noticeable expansion or deviation from within the spleen or adjacent pathology. The splenic vasculature demonstrated normal volume without signs of congestion or thrombosis. No sonographic evidence of acute or chronic inflammatory, neoplastic, or infarctual changes were noted.

### *Liver*

The **liver** presented coarse architecture with mild swelling. Hepatic vein dilation noted. Hepatic lymph nodes were enlarged.

### *Gastrointestinal*

Examination of the **gastrointestinal tract** revealed a stomach and intestine free of stasis, of normal wall thickness, acceptable curvilinear mural detail, and peristaltic activity. Small and large intestine demonstrated normal luminal chyme and stool consistency respectively. No obstructive or overt infiltrative disease was noted. No associated abnormal lymphatic activity was noted.

### *Pancreas*

The **pancreas** was enlarged up to 1.7 cm. Persistent mixed hypoechoic irregular parenchymal changes noted throughout the parenchyma with cystic changes. Enhanced mesentery noted with remodeling.

### *Other*

Pleural effusion has increased compared to the prior sonogram. Rapid view of the heart revealed no significant volume overload.



## PATIENT

Violet Domantay

## SPECIES

Feline

## BREED

DSH

## SEX

Spayed Female

## AGE

12

## WEIGHT

5.7

## INTERPRETED BY

Eric Lindquist, DMV,  
DABVP (CFM), Cert.  
IVUSS

## IMAGING PERFORMED BY

Jenn

## HOSPITAL NAME

Rockaway Animal  
Hospital

## REFERRING VET

Dr. Maniar

## INVOICE

75541

## DATE

5/29/26

## ULTRASONOGRAPHIC FINDINGS

- Persistent irregular, nodular pancreatic changes with reactive mesentery.
- Age related renal changes.
- Hepatic swelling and enlarged hepatic lymph nodes.
- Progressed pleural effusion.

## INTERPRETATION OF THE FINDINGS & FURTHER RECOMMENDATIONS

Pleurocentesis and cytospin recommended in this patient to assess for exfoliating neoplasia. Prognosis is guarded. Recommend shifting investigative focus to the thorax.





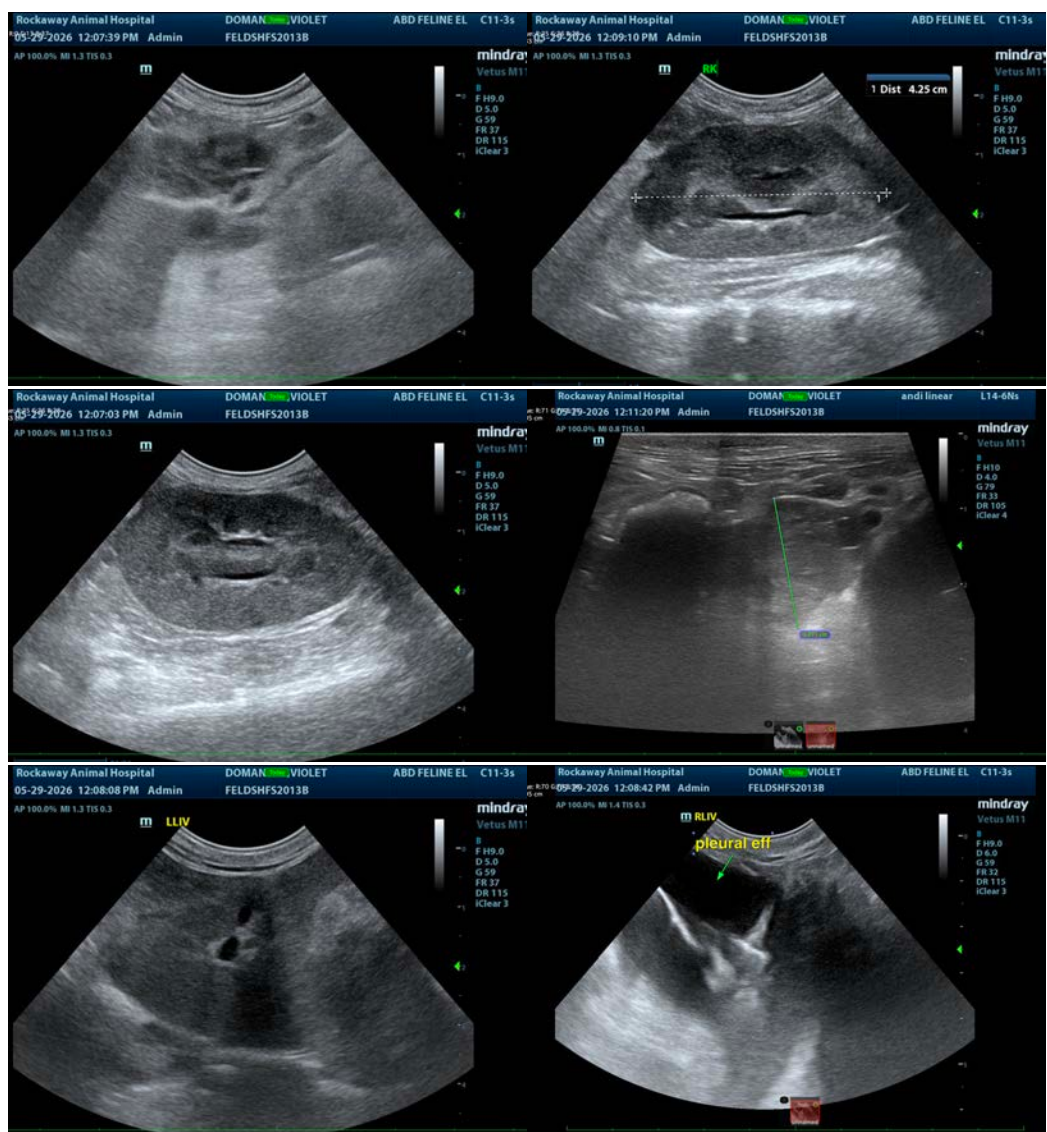

## PATIENT

Violet Domantay

## SPECIES

Feline

## BREED

DSH

## SEX

Spayed Female

## AGE

12

## WEIGHT

5.7

## INTERPRETED BY

Eric Lindquist, DMV,  
DABVP (CFM), Cert.  
IVUSS

## IMAGING PERFORMED BY

Jenn

## HOSPITAL NAME

Rockaway Animal  
Hospital

## REFERRING VET

Dr. Maniar

## INVOICE

75541

## DATE

5/29/26



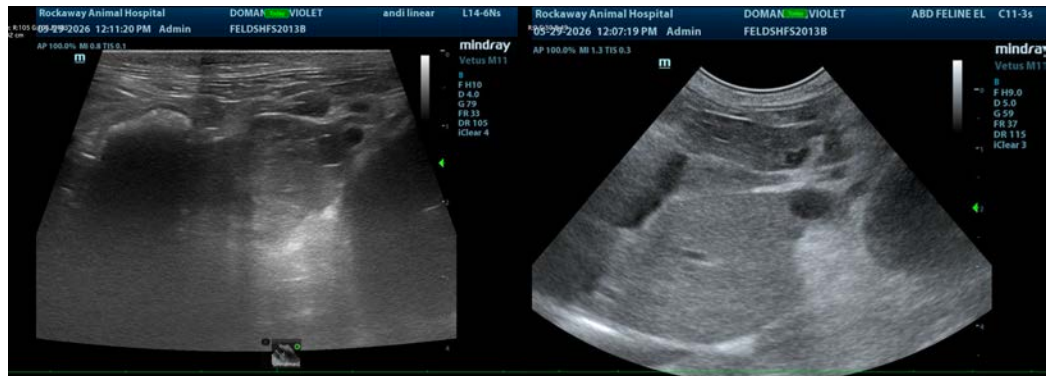

The information and recommendations provided are based on the images presented by the referring veterinarian/sonographer. No evaluation can be communicated regarding pathology that was not visible in the image/video clips provided.

Thank you for this referral. If the clinical or image interpretation does not parallel your findings or if I can be of any further assistance please contact me.

**Eric Lindquist**, DMV, DABVP(CFM), Cert. IVUSS,  
CEO, Owner, Founder -- SonoPath.com  
[info@SonoPath.com](mailto:info@SonoPath.com)