



PATIENT

Mort Dehann

PRESENTING CLINICAL SIGNS

History: Please refer to previous ultrasound submission and Sonopath report.

SPECIES

Canine

ULTRASONOGRAPHIC EXAMINATION OF THE ABDOMEN

Adrenal Glands

The right adrenal gland was clearly visualized in this patient and measured 1.0 cm at the cranial pole and 0.56 cm at the caudal pole. There was no evidence of caval invasion or capsular escape.

BREED

Australian Cattle Dog

SEX

Neutered male

AGE

10 years

WEIGHT

13.2 kg



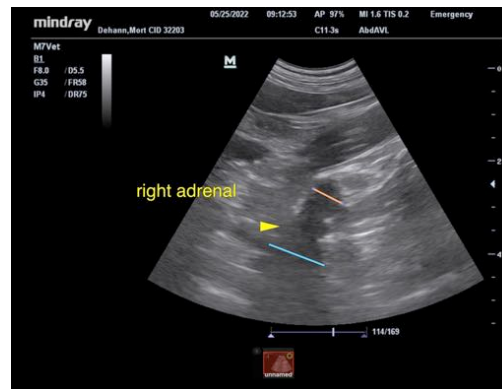

INTERPRETED BY

Eric Lindquist, DMV
DABVP, Cert. IVUSS

The information and recommendations provided are based on the images presented by the referring veterinarian/sonographer. No evaluation can be communicated regarding pathology that was not visible in the image/video clips provided.

IMAGING PERFORMED BY

Alejandro Bargas
Lumbreras RVT

Thank you for this referral. If the clinical or image interpretation does not parallel your findings or if I can be of any further assistance please contact me.

Eric Lindquist, DMV, DABVP, Cert. IVUSS, CEO of SonoPath.com
info@SonoPath.com

HOSPITAL NAME

Central Island VEH

REFERRING VET

Dr. Bell

INVOICE

30728

DATE

5/25/22