



PATIENT

Kit Kat Long

SPECIES

Feline

BREED

DSH

SEX

Male

AGE

2 Years

WEIGHT

6.9 kg

INTERPRETED BY

Eric Lindquist, DMV,
DABVP(CFM), Cert.
IVUSS

IMAGING PERFORMED BY

Dr. Laura De Cordon

HOSPITAL NAME

Lakeview Animal
Hospital

REFERRING VET

Dr. Katherine
Hatzigiannakis

INVOICE

16495

DATE

05/23/26

PRESENTING CLINICAL SIGNS

Intermittent emesis from Tuesday to today, decreased appetite, painful on left upper quadrant

Abnormal PE/Chem/CBC/UA Results: mild ALT elevation

ULTRASONOGRAPHIC EXAMINATION OF THE ABDOMEN

Urinary System

The **urinary bladder**, trigone, and pelvic urethra presented normal thicknesses and normal tone. The ureters were not visible which is normal. No uroliths or sediment were visualized, and anechoic urine was present. No evidence of inflammatory or neoplastic changes were noted. Ureteral papillae were normal.

The **kidneys** revealed normal size and structure, corticomedullary definition and ratio for this age. The cortices presented largely uniform texture with normal echogenic relationship to liver and spleen. Medullary structure differed distinctly from the cortex and no evidence of pelvic dilation was present. The capsules were acceptably uniform without significant irregularities. The left kidney measured 3.68 cm in length. The right kidney measured 3.88 cm in length.

Adrenal Glands

The regions of the **adrenal glands** were imaged with no evident pathology.

Spleen

The **spleen** in this patient was uniform, yet volume contracted. Hydration status should be assessed.

Liver

The **liver** images submitted revealed subjectively normal liver size, contour, and structure. Parenchymal echogenicity was naturally coarse and hypoechoic to the spleen. Vascular and biliary tracts were of normal volume with no evidence of congestion. The gallbladder was bi-lobed. No pathological hepatic lymphadenopathy was evident. No overt structural evidence of inflammatory, infiltrative or regenerative pathology was evident.

Gastrointestinal

Examination of the **gastrointestinal tract** revealed a stomach and intestine free of stasis, of normal wall thickness, acceptable curvilinear mural detail, and peristaltic activity. Small intestine was empty. No obstructive or overt infiltrative disease was noted. No associated abnormal lymphatic activity was noted. The stomach was empty. The colon contained normal stool.

Pancreas

The **pancreas** presented with hyperechoic mixed echogenic parenchymal changes around the pancreas base. The bright mesentery all around the base of the pancreas suggests pancreatitis/steatitis.

ULTRASONOGRAPHIC FINDINGS

- Hyperechoic parenchymal changes in the pancreas.
- Empty GI tract.



PATIENT

Kit Kat Long

SPECIES

Feline

BREED

DSH

SEX

Male

AGE

2 Years

WEIGHT

6.9 kg

INTERPRETED BY

Eric Lindquist, DMV,
DABVP(CFM), Cert.
IVUSS

IMAGING PERFORMED BY

Dr. Laura De Cordon

HOSPITAL NAME

Lakeview Animal
Hospital

REFERRING VET

Dr. Katherine
Hatzigiannakis

INVOICE

16495

DATE

05/23/26

INTERPRETATION OF THE FINDINGS & FURTHER RECOMMENDATIONS

IV fluid support, GI protectants, pain management, broad-spectrum antibiotics are all indicated.
Recheck sonogram in 48-72 hours, earlier if clinical decline is occurring.





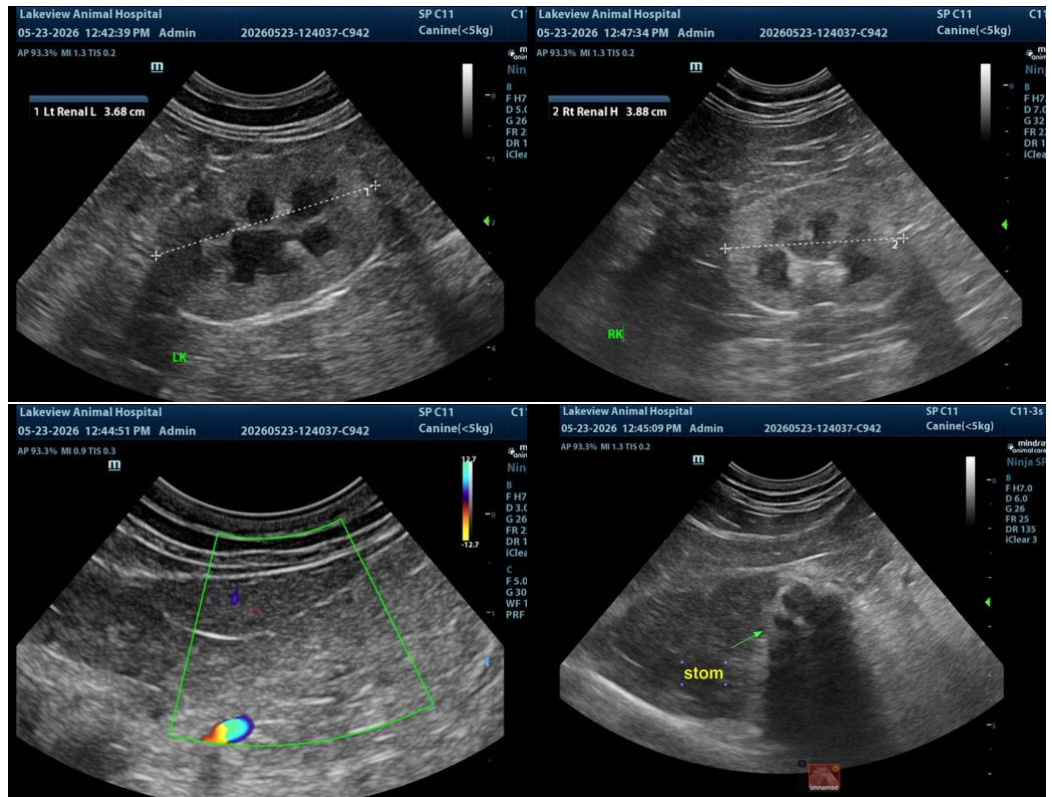

PATIENT

Kit Kat Long

SPECIES

Feline

BREED

DSH

SEX

Male

AGE

2 Years

WEIGHT

6.9 kg

INTERPRETED BY

Eric Lindquist, DMV,
DABVP(CFM), Cert.
IVUSS

IMAGING PERFORMED BY

Dr. Laura De Cordon

HOSPITAL NAME

Lakeview Animal
Hospital

REFERRING VET

Dr. Katherine
Hatzigiannakis

INVOICE

16495

DATE

05/23/26



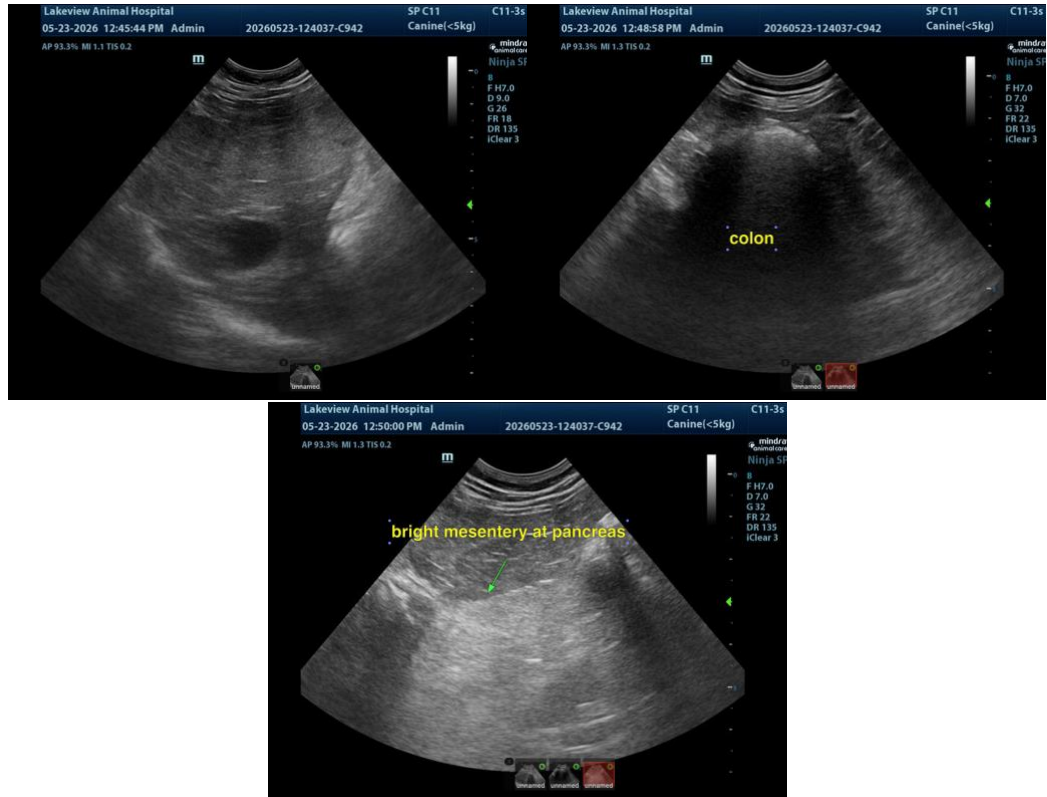

The information and recommendations provided are based on the images presented by the referring veterinarian/sonographer. No evaluation can be communicated regarding pathology that was not visible in the image/video clips provided.

Thank you for this referral. If the clinical or image interpretation does not parallel your findings or if I can be of any further assistance, please contact me.

Eric Lindquist, DMV, DABVP(CFM), Cert. IVUSS,

CEO, Owner, Founder -- SonoPath.com

info@SonoPath.com