



PATIENT

Teddy Lockman

SPECIES

Canine

BREED

Shih Tzu

SEX

Neutered Male

AGE

13 Years 2 Months

WEIGHT

10 lbs

INTERPRETED BY

Eric Lindquist, DMV,
DABVP(CFM), Cert.
IVUSS

IMAGING PERFORMED BY

Chloe Lowe CVT

HOSPITAL NAME

Budd Lake Animal
Hospital

REFERRING VET

Dr. Horn

INVOICE

16261

DATE

05/15/26

PRESENTING CLINICAL SIGNS

History of straining to defecate, poor appetite, elevated ALT. Grade 5/6 left systolic murmur. Unremarkable physical exam. Was on Entyce and milk thistle, metronidazole, and Clavamox - finished all.

Abnormal PE/Chem/CBC/UA Results: Alt 1324 to 114 (normal at last check)

ULTRASONOGRAPHIC EXAMINATION OF THE HEART & ABDOMEN

CANINE CARDIAC PARAMETERS	MR VMAX (m/s)	TR VMAX (m/s)	LA/AO (M-Mode)	LA/AO (Heart Base; Swe)	FS (%)	EF (%)	EPSS (cm)
NORMAL PARAMETER	4.5-5.5	<2.7	1.3	Up to 1.6	28-40	40-100	<0.6
PATIENT	5.5	2.0	1.17	1.17	32	62	0.1
CANINE CARDIAC PARAMETERS	HR (BPM)	AV VMAX (m/s)	PV MAX (m/s)	BODY WEIGHT (lbs)	LAD LA MAX 4 Chamber	LVIDd Avg; 2D and m-mode short axis (cm)	LVIDs Avg; 2D and m-mode short axis (cm)
NORMAL PARAMETER	50-100	0.7-1.7	0.7-1.6				
PATIENT	90	1.5	0.53	10	3.39	2.06	--

Cardiac Presentation

The echocardiogram in this patient demonstrated normal **left atrial** size based on 3 different LA measurement methods. Chamber volumes and echogenicity were normal. The cranial and caudal **mitral** valve leaflets presented vegetative thickening consistent with endocardiosis. Doppler indicated measurable insufficiency. The **left ventricle** presented normal thicknesses with linear contour and was not dilated nor restricted. The **myocardium** presented normal echogenicity without subjective evidence of significant fibrotic or ischemic disease. **Contractility** of the ventricular walls was adequate and in normal range for this patient evidenced by the fractional shortening measurement and subjective evaluation of the different regions of the myocardium. The **right atrium** and auricle revealed normal size, structure and content. No evidence of masses was noted or chamber overload. **Tricuspid** valvular assessment demonstrated adequate linear morphology. The **right ventricle** was of normal size (1/3 diameter of LV), chordae structure, myocardial echogenicity and thickness. **Pulmonic** tract assessment revealed normal valve structure, laminar flow, and diameter (approx.1:1 pa/ao ratio). No visible **pericardial** or free pleura fluid was noted. No echographically detectable evidence of infiltrative disease was visible. The cranial **mediastinum and pericardial regions** were free of masses in the visible window. Aortic insufficiency was noted.

Urinary System



PATIENT

Teddy Lockman

The **urinary bladder**, trigone, and pelvic urethra to a depth of 3.0 cm presented normal thicknesses and normal tone. The ureters were not visible which is normal. No uroliths or sediment were visualized, and anechoic urine was present. No evidence of inflammatory or neoplastic changes were noted. Ureteral papillae were normal.

SPECIES

Canine

The residual prostate measured 5.0 mm.

BREED

Shih Tzu

The **kidneys** revealed largely normal size and structure, corticomedullary definition and ratio (cortex 1/3 of medulla) were essentially maintained with some mild age-related loss of curvilinear patterns regarding the capsule and C/M junction. The cortices presented largely uniform texture with some increased echogenicity expected for his age patient. Medullary structure differed distinctly from that of the cortex and no evidence of pelvic dilation was present. The left kidney measured 3.46 cm in length. The right kidney measured 3.52 cm in length.

SEX

Neutered Male

Adrenal Glands

AGE

13 Years 2 Months

Both **adrenal glands** were visualized and recognized as having normal shape, size, position and echogenicity for this breed. The phrenic vasculature, glandular echogenicity and detail were unremarkable. Capsule, cortex, and medullary definition were normal for this age patient. The left adrenal gland measured 1.7 cm x 0.47 cm width at the cranial pole and 0.48 cm width at the caudal pole. The right adrenal gland measured 1.0 cm x 0.52 cm width at the cranial pole and 0.30 cm width at the caudal pole.

WEIGHT

10 lbs

Spleen

INTERPRETED BY

Eric Lindquist, DMV,
DABVP(CFM), Cert.
IVUSS

The **spleen** presented a smooth homogeneous parenchyma hyperechoic to liver and renal cortical parenchyma. The capsule was smooth without noticeable expansion or deviation from within the spleen or adjacent pathology. The splenic vasculature demonstrated normal volume without signs of congestion or thrombosis. No sonographic evidence of acute or chronic inflammatory, neoplastic, or infarctual changes were noted.

IMAGING PERFORMED BY

Chloe Lowe CVT

Liver

HOSPITAL NAME

Budd Lake Animal
Hospital

The **liver** images submitted revealed subjectively normal liver size, contour, and structure. Parenchymal echogenicity was naturally coarse and hypoechoic to the spleen. Vascular and biliary tracts were of normal volume with no evidence of congestion. The gallbladder presented acceptably thin walls with primarily anechoic content. The cystic and common bile ducts were normal. No pathological hepatic lymphadenopathy was evident. No overt structural evidence of inflammatory, infiltrative or regenerative pathology was evident.

REFERRING VET

Dr. Horn

Gastrointestinal

INVOICE

16261

Examination of the **gastrointestinal tract** revealed a stomach and intestine free of stasis, of normal wall thickness, acceptable curvilinear mural detail, and peristaltic activity. Small and large intestine demonstrated normal luminal chyme and stool consistency respectively. No obstructive or overt infiltrative disease was noted. No associated abnormal lymphatic activity was noted.

DATE

05/15/26

Pancreas

The base and limbs of the **pancreas** were observed to be largely isoechoic to surrounding omental fat. Pancreatic duct and capsular contour were acceptably normal and parenchyma respected normal curvilinear patterns. No overt evidence of active inflammatory or neoplastic disease was noted.



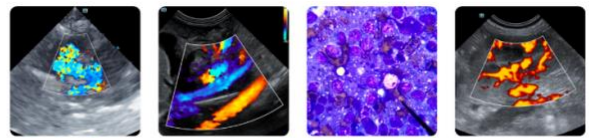

PATIENT **ULTRASONOGRAPHIC FINDINGS**

Teddy Lockman

- Stage B1 valvular disease.
- Age-related renal changes.
- Nonspecific inflammatory hepatopathy without significant parenchyma remodeling.

SPECIES

Canine

INTERPRETATION OF THE FINDINGS & FURTHER RECOMMENDATIONS

BREED

Shih Tzu

The heart is stable without clinical disease. No overt contraindication for anesthesia of brief to moderate duration. I suggest Torbutrol premed, Propofol induction, Isoflor maintenance or similar protocol if anesthesia is desired. Blood pressure, EKG and chest radiographs are recommended if not already performed. Target white coat negative systolic pressure of < 160 mmHg. If higher than this ACE-inhibitor is suggested to reach this level. Recheck echocardiogram is recommended in 6-12 months, earlier if murmur grade increases or clinical signs initiate.

SEX

Neutered Male

Recommend ultrasound guided FNA of the liver. Leptospirosis titers are indicated. Broad spectrum antibiotics such as ampicillin, Clavamox, or similar is recommended with reassessment of the liver values and sonogram in 3-4 weeks.

AGE

13 Years 2 Months

WEIGHT

10 lbs

INTERPRETED BY

Eric Lindquist, DMV,
DABVP(CFM), Cert.
IUUSS

IMAGING PERFORMED BY

Chloe Lowe CVT

HOSPITAL NAME

Budd Lake Animal
Hospital

REFERRING VET

Dr. Horn

INVOICE

16261

DATE

05/15/26





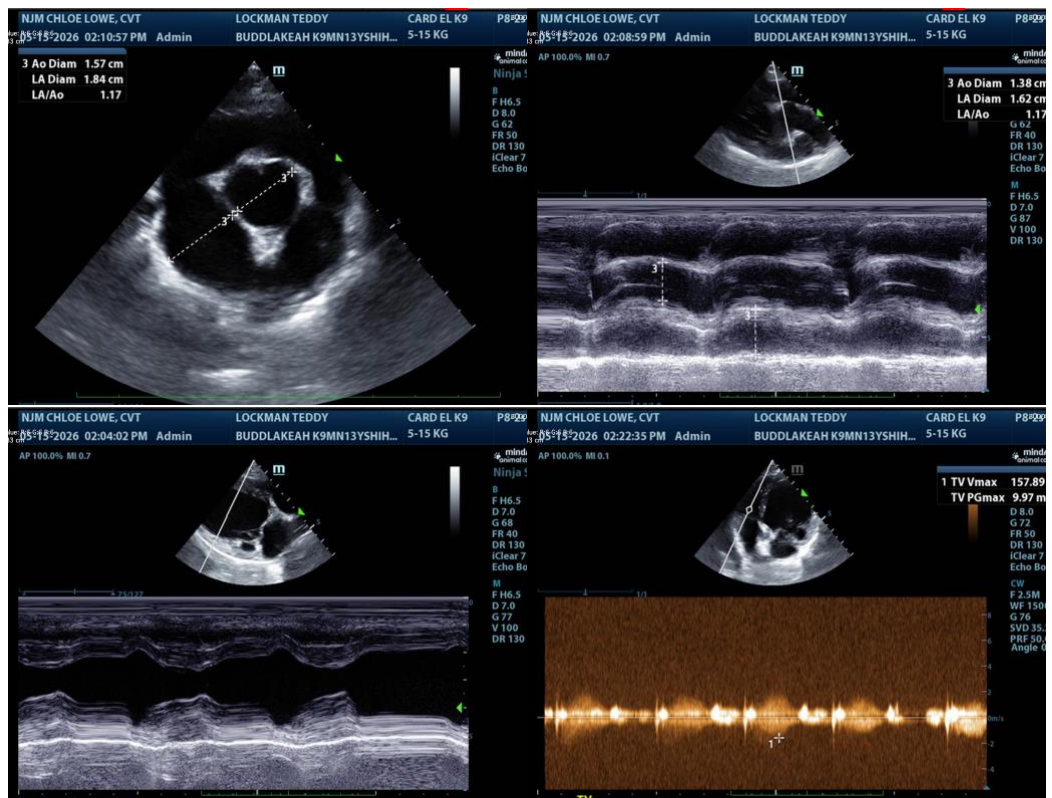

PATIENT

Teddy Lockman

SPECIES

Canine

BREED

Shih Tzu

SEX

Neutered Male

AGE

13 Years 2 Months

WEIGHT

10 lbs

INTERPRETED BY

Eric Lindquist, DMV,
 DABVP(CFM), Cert.
 IUUSS

IMAGING PERFORMED BY

Chloe Lowe CVT

HOSPITAL NAME

Budd Lake Animal
 Hospital

REFERRING VET

Dr. Horn

INVOICE

16261

DATE

05/15/26





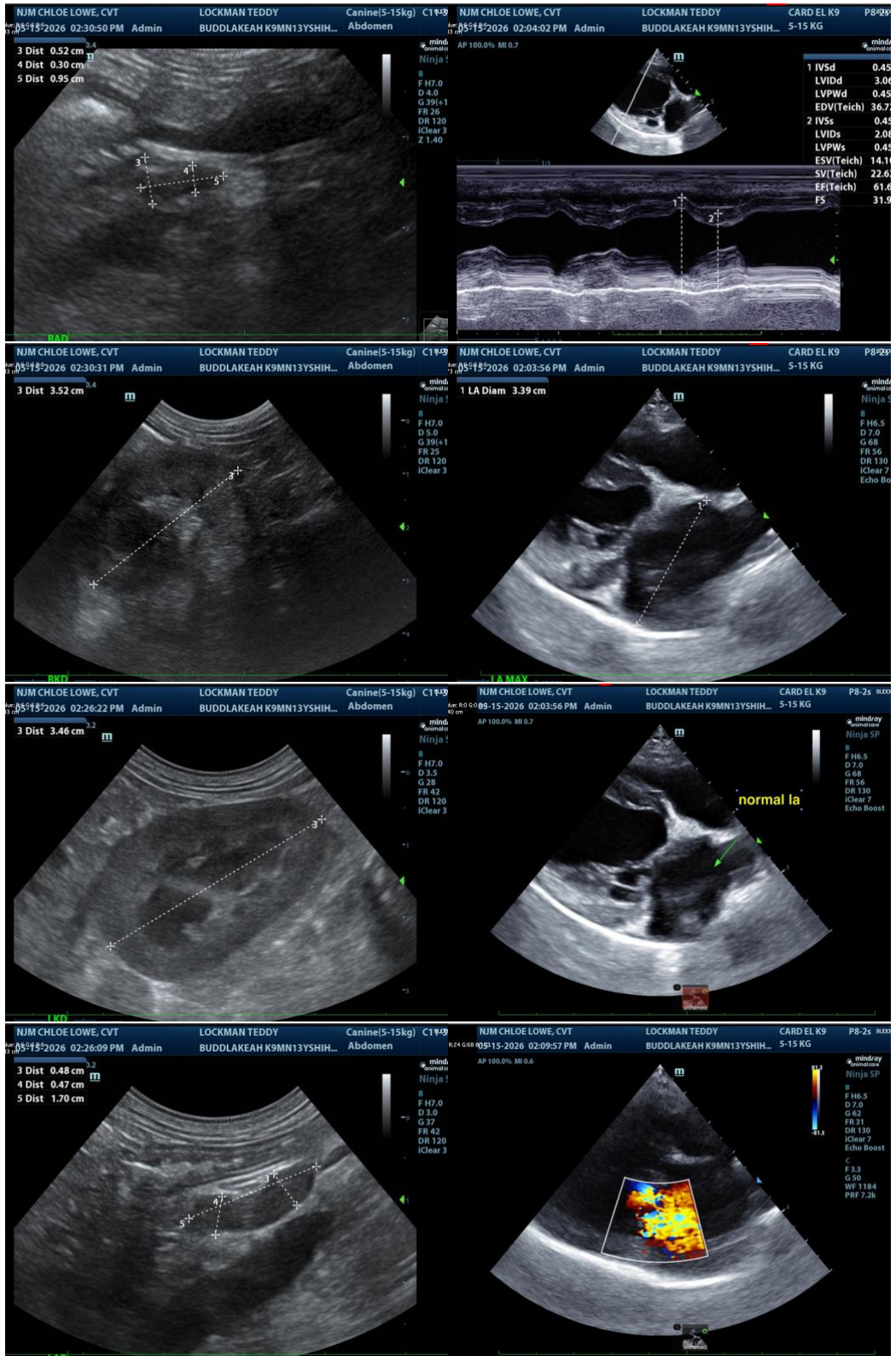

PATIENT

Teddy Lockman

SPECIES

Canine

BREED

Shih Tzu

SEX

Neutered Male

AGE

13 Years 2 Months

WEIGHT

10 lbs

INTERPRETED BY

Eric Lindquist, DMV,
 DABVP(CFM), Cert.
 IVUSS

IMAGING PERFORMED BY

Chloe Lowe CVT

HOSPITAL NAME

Budd Lake Animal
 Hospital

REFERRING VET

Dr. Horn

INVOICE

16261

DATE

05/15/26



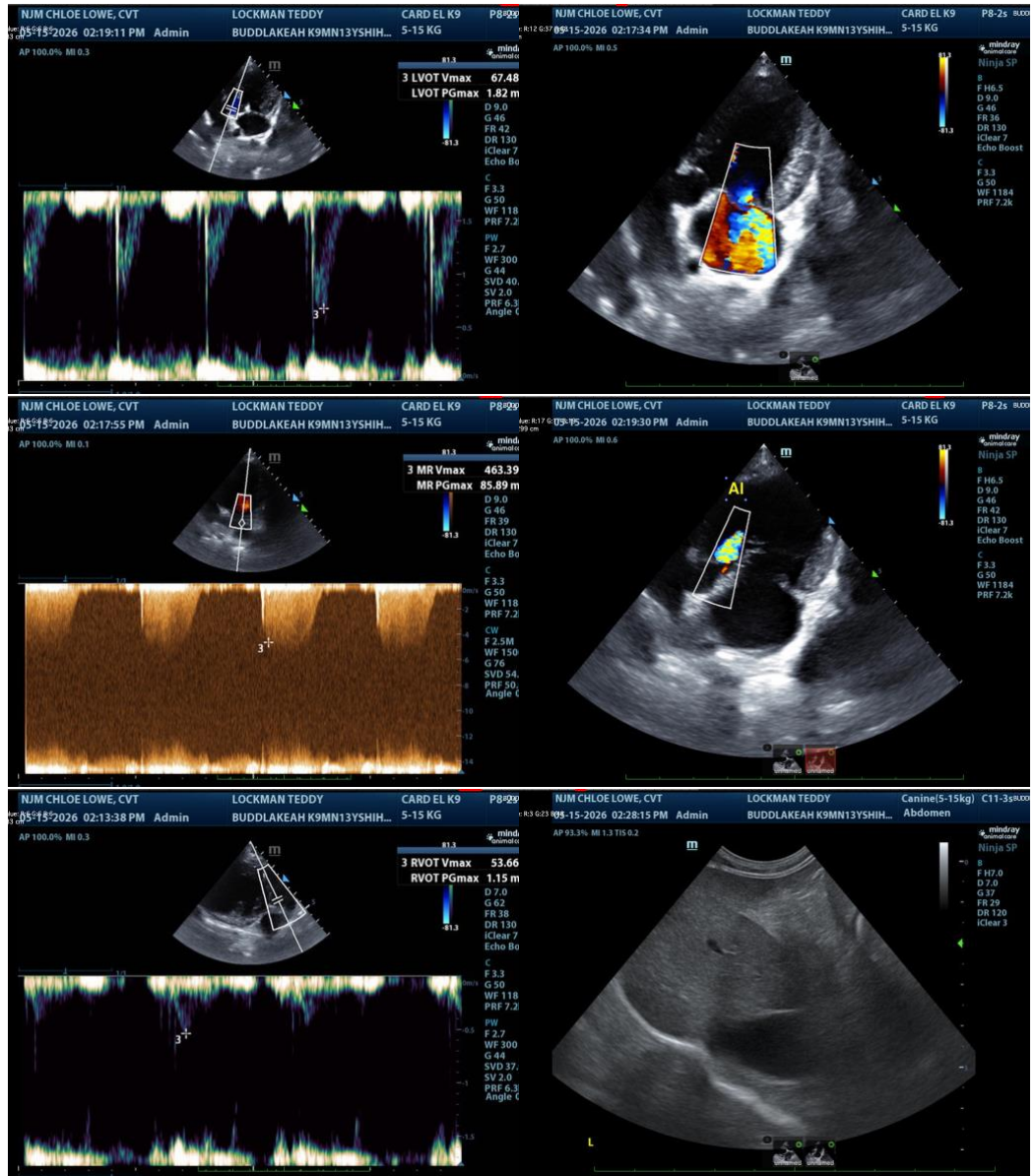

The information and recommendations provided are based on the images presented by the referring veterinarian/sonographer. No evaluation can be communicated regarding pathology that was not visible in the image/video clips provided.

Thank you for this referral. If the clinical or image interpretation does not parallel your findings or if I can be of any further assistance, please contact me.

Eric Lindquist, DMV, DABVP(CFM), Cert. IVUSS,

CEO, Owner, Founder -- SonoPath.com

info@SonoPath.com



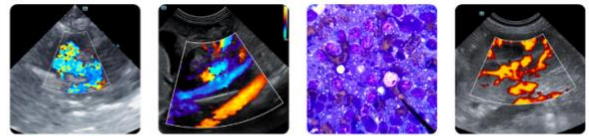

PATIENT

Teddy Lockman

SPECIES

Canine

BREED

Shih Tzu

SEX

Neutered Male

AGE

13 Years 2 Months

WEIGHT

10 lbs

INTERPRETED BY

Eric Lindquist, DMV,
DABVP(CFM), Cert.
IVUSS

**IMAGING
PERFORMED BY**

Chloe Lowe CVT

HOSPITAL NAME

Budd Lake Animal
Hospital

REFERRING VET

Dr. Horn

INVOICE

16261

DATE

05/15/26