



## PATIENT

Oakley Hillier

## SPECIES

Canine

## BREED

Miniature Dachshund

## SEX

Neutered male

## AGE

11 years

## WEIGHT

12.6 lbs

## INTERPRETED BY

Eric Lindquist, DMV  
DABVP, Cert. IVUSS

## IMAGING PERFORMED BY

Dr. Sims

## HOSPITAL NAME

Perry Veterinary Clinic  
PLLC

## REFERRING VET

Dr. Sims

## INVOICE

74172

## DATE

4/4/26

## PRESENTING CLINICAL SIGNS

- Patient presented for annual wellness and a new grade IV/V murmur was detected. It was a high pitch systolic, soft diastolic murmur. Not on any medications other than monthly preventatives.
- 4DX test negative
- No other clinical abnormalities
- BP in R lateral with butorphanol IM for procedural sedation 207/64

## ULTRASONOGRAPHIC EXAMINATION OF THE HEART

The echocardiogram in this patient demonstrated enlarged **left atrial** size based on 3 different LA measurement methods. Chamber volumes and echogenicity were normal. The cranial and caudal **mitral** valve leaflets presented vegetative thickening consistent with endocardiosis. Slight prolapse of the anterior mitral valve leaflet was noted. Doppler indicated measurable insufficiency. The **left ventricle** presented normal thicknesses with linear contour and was not dilated nor restricted. The **myocardium** presented normal echogenicity without subjective evidence of significant fibrotic or ischemic disease. **Contractility** of the ventricular walls was adequate and in normal range for this patient evidenced by the fractional shortening measurement and subjective evaluation of the different regions of the myocardium. The **left ventricular outflow** tract demonstrated normal laminar flow and subjective structural integrity. The **right atrium** and auricle revealed normal size, structure and content. No evidence of masses was noted or chamber overload. **Tricuspid** insufficiency was noted. The **right ventricle** was of normal size (1/3 diameter of LV), chordae structure, myocardial echogenicity and thickness. **Pulmonic** tract assessment revealed normal valve structure, laminar flow, and diameter (approx. 1:1 pa/ao ratio). No visible **pericardial** or free pleura fluid was noted. No echographically detectable evidence of infiltrative disease was visible. The cranial **mediastinum and pericardial regions** were free of masses in the visible window.

CANINE CARDIAC PARAMETERS	MR VMAX (m/s)	TR VMAX (m/s)	LA/AO	LA/AO (Heart Base)	FS (%)	EF (%)	EPSS (cm)
NORMAL PARAMETER	4.5-5.5	<2.7	1.3	<1.6	28-40	40-100	<0.6
PATIENT	NM	NM	1.4	1.9	50	90	0.2
CANINE CARDIAC PARAMETERS	HR (BPM)	AV VMAX (m/s)	PV MAX (m/s)	BODY WEIGHT	LA 2D short axis Base view (cm)	LVIDd Avg; 2D and m-mode short axis (cm)	LVIDs Avg; 2D and m-mode short axis (cm)
NORMAL PARAMETER	50-100	0.7-1.7	0.7-1.6	BELOW	BELOW	BELOW	BELOW
PATIENT	90	NM	1.0	12.6 lbs	3.5	2.8	



## PATIENT

Oakley Hillier

## SPECIES

Canine

## BREED

Miniature Dachshund

## SEX

Neutered male

## AGE

11 years

## WEIGHT

12.6 lbs

## INTERPRETED BY

Eric Lindquist, DMV  
DABVP, Cert. IVUSS

## IMAGING PERFORMED BY

Dr. Sims

## HOSPITAL NAME

Perry Veterinary Clinic  
PLLC

## REFERRING VET

Dr. Sims

## INVOICE

74172

## DATE

4/4/26

## ULTRASONOGRAPHIC FINDINGS

Stage B2 valvular disease, early phase.

Mitral and tricuspid insufficiency.

Mild left atrial enlargement.

## INTERPRETATION OF THE FINDINGS & FURTHER RECOMMENDATIONS

I recommend initiating Pimobendan at 0.3 mg/kg b.i.d.

The heart has minor volume overload and is working to compensate for the valvular insufficiency. Target respiratory rate is < 20 resp/minute after therapy. After initiating or adjusting therapy, I recommend recheck on the clinical exam, BUN, Creatinine, USG, Chest radiographs & Blood pressure in 5-7 days. Recheck echo in 3-6 months, earlier if clinical decompensation is occurring. Minor anesthetic risk for a brief procedure at this time. Repeat preanesthetic echo is ideal if anesthesia is eventually necessary. A suggested anesthetic combination would involve Torbutrol premed, propofol induction, Isoflurane maintenance or equivalent protocol.





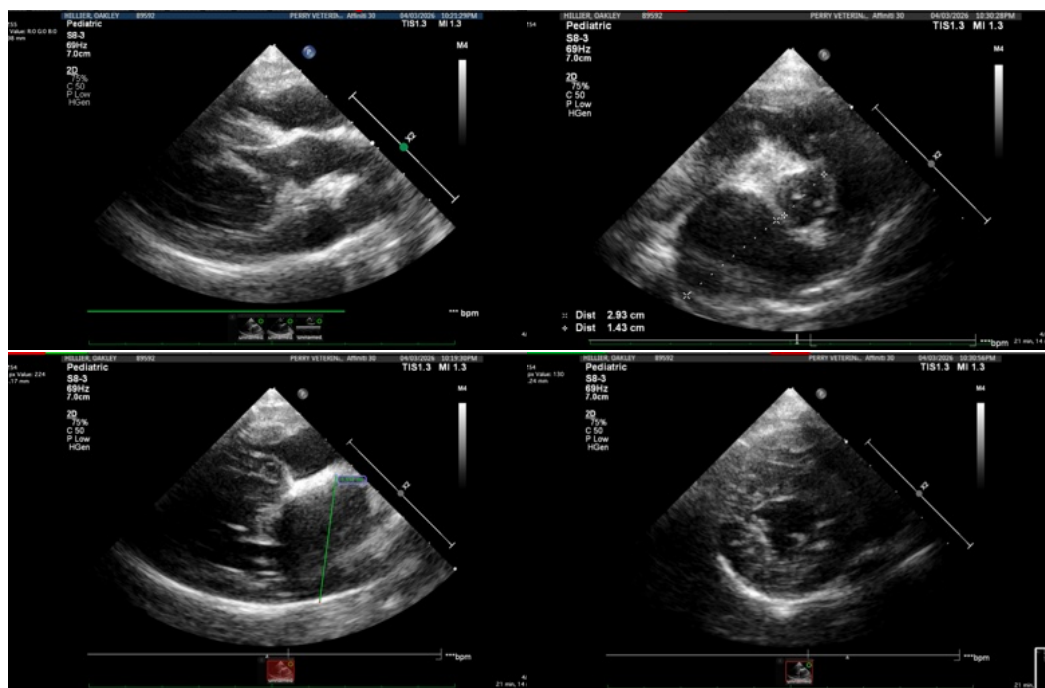

**PATIENT**

Oakley Hillier

**SPECIES**

Canine

**BREED**

Miniature Dachshund

**SEX**

Neutered male

**AGE**

11 years

**WEIGHT**

12.6 lbs

**INTERPRETED BY**

Eric Lindquist, DMV  
DABVP, Cert. IVUSS

**IMAGING PERFORMED BY**

Dr. Sims

**HOSPITAL NAME**

Perry Veterinary Clinic  
PLLC

**REFERRING VET**

Dr. Sims

**INVOICE**

74172

**DATE**

4/4/26





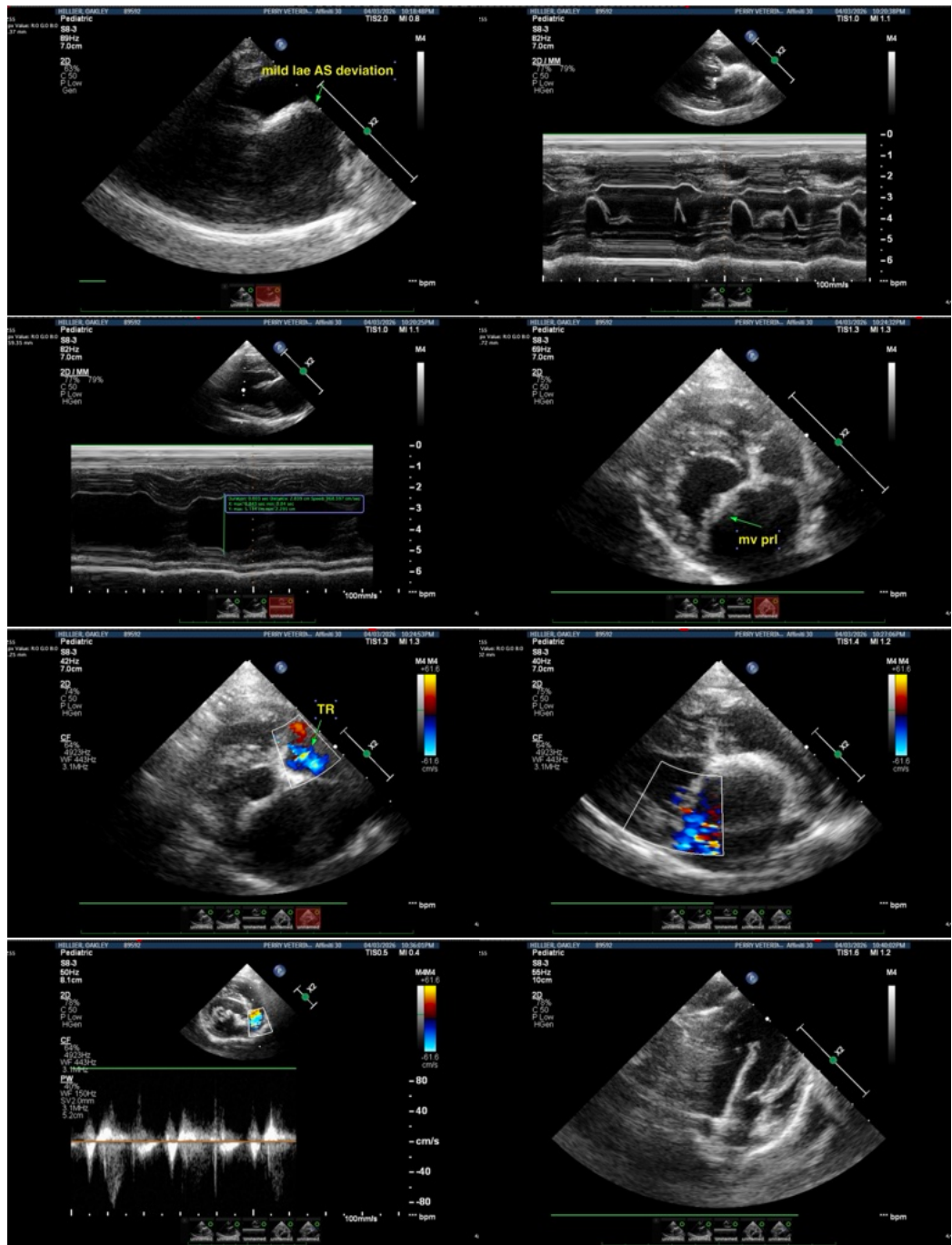

## PATIENT

Oakley Hillier

## SPECIES

Canine

## BREED

Miniature Dachshund

## SEX

Neutered male

## AGE

11 years

## WEIGHT

12.6 lbs

## INTERPRETED BY

Eric Lindquist, DMV  
DABVP, Cert. IVUSS

## IMAGING PERFORMED BY

Dr. Sims

## HOSPITAL NAME

Perry Veterinary Clinic  
PLLC

## REFERRING VET

Dr. Sims

## INVOICE

74172

## DATE

4/4/26



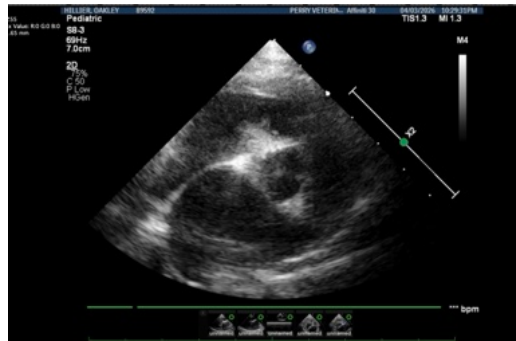

The information and recommendations provided are based on the images presented by the referring veterinarian/sonographer. No evaluation can be communicated regarding pathology that was not visible in the image/video clips provided.

Thank you for this referral. If the clinical or image interpretation does not parallel your findings or if I can be of any further assistance please contact me.

Eric Lindquist, DMV, DABVP (CFM), Cert. IVUSS, CEO of SonoPath.com

[info@SonoPath.com](mailto:info@SonoPath.com)