



PATIENT

Gator Foster

SPECIES

Feline

BREED

Domestic Medium Hair

SEX

Neutered male

AGE

1 year

WEIGHT

3.8 kg

INTERPRETED BY

Eric Lindquist, DMV
DABVP, Cert. IVUSS

IMAGING PERFORMED BY

Dr. Trudeau

HOSPITAL NAME

Vetcetera AH

REFERRING VET

Dr. Trudeau

INVOICE

75056

DATE

4/30/26

PRESENTING CLINICAL SIGNS

History: as a kitten he was always clumsy; about 2-3 mos ago the owner noticed it was progressing; Feb he was Slightly ataxic - will sway when he walks and when he is tracking objects. CP difficult to determine

Went to the neurologist and DDx: polyneuropathy vs myasthenia gravis (acquired r/o); despite 5 mg pred daily no improvement and has gotten worse

Abnormal PE/Chem/CBC/UA Results: toxo- neg CBC - NSF Chem - stress hyperglycemia u/A : dipstick - leukocytes, blood glucose; USG 1.045 urine cytology - NSF

ULTRASONOGRAPHIC EXAMINATION OF THE ABDOMEN

Urinary System

The **urinary bladder**, trigone, and pelvic urethra presented normal thicknesses and normal tone. The ureters were not visible which is normal. No uroliths or sediment were visualized and anechoic urine was present. No evidence of inflammatory or neoplastic changes was noted. Ureteral papillae were normal.

The **kidneys** revealed normal size and structure, corticomedullary definition and ratio for this age. The cortices presented largely uniform texture with normal echogenic relationship to liver and spleen. Medullary structure differed distinctly from the cortex and no evidence of pelvic dilation was present. The capsules were acceptably uniform without significant irregularities. The left kidney measured 3.7 cm. The right kidney measured 3.1 cm.

Adrenal Glands

Both **adrenal glands** were visualized and recognized as having normal shape, size, position and echogenicity for this breed. The phrenic vasculature, glandular echogenicity and detail were unremarkable. Capsule, cortex, and medullary definition were normal for this age patient.

Spleen

The **spleen** was slightly enlarged and measured 1.05 cm.

Liver

The **liver** revealed slight coarse architecture and mildly increased portal markings. Normal vascular volume was noted. There was no evidence of macroscopic shunting. The liver was normal in size. The gallbladder presented acceptably thin walls with primarily anechoic content. The cystic and common bile ducts were normal. No pathological hepatic lymphadenopathy was evident.



PATIENT

Gator Foster

SPECIES

Feline

BREED

Domestic Medium Hair

SEX

Neutered male

AGE

1 year

WEIGHT

3.8 kg

INTERPRETED BY

Eric Lindquist, DMV
DABVP, Cert. IVUSS

IMAGING PERFORMED BY

Dr. Trudeau

HOSPITAL NAME

Vetcetera AH

REFERRING VET

Dr. Trudeau

INVOICE

75056

DATE

4/30/26

Gastrointestinal

Examination of the **gastrointestinal tract** revealed a stomach and intestine free of stasis, of normal wall thickness, acceptable curvilinear mural detail, and peristaltic activity. Mild, fluid filled gastric lumen was noted. Small and large intestine demonstrated normal luminal chyme and stool consistency respectively. No obstructive or overt infiltrative disease was noted. No associated abnormal lymphatic activity was noted.

Pancreas

The base and limbs of the **pancreas** were observed to be largely isoechoic to surrounding omental fat. Pancreatic duct and capsular contour were acceptably normal and parenchyma respected normal curvilinear patterns. No overt evidence of active inflammatory or neoplastic disease was noted.

ULTRASONOGRAPHIC FINDINGS

Structurally unremarkable abdomen.

Slightly enlarged spleen.

INTERPRETATION OF THE FINDINGS & FURTHER RECOMMENDATIONS

Given the patient's history, skull and cervical CT are warranted if not already performed. The Prednisone may be suppressing a more significant presentation. The spleen is slightly enlarged. If round cell neoplasia is suspected then FNA +/- PARR or PCR would be appropriate.





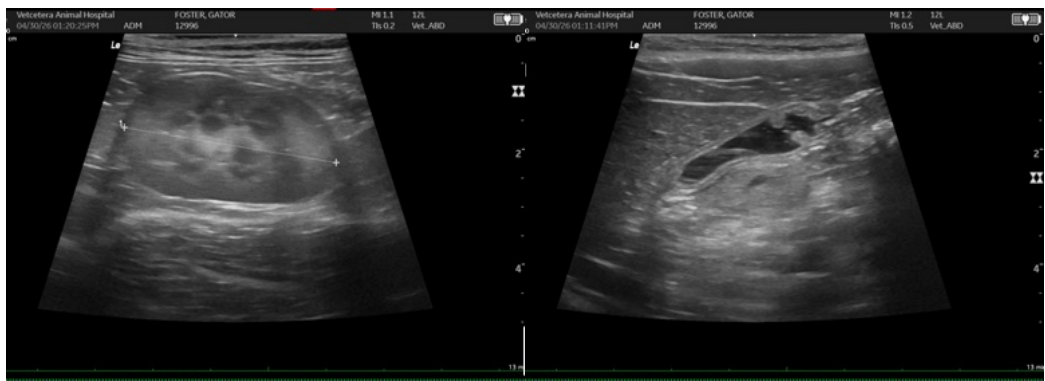

PATIENT

Gator Foster

SPECIES

Feline

BREED

Domestic Medium Hair

SEX

Neutered male

AGE

1 year

WEIGHT

3.8 kg

INTERPRETED BY

Eric Lindquist, DMV
DABVP, Cert. IVUSS

IMAGING PERFORMED BY

Dr. Trudeau

HOSPITAL NAME

Vetcetera AH

REFERRING VET

Dr. Trudeau

INVOICE

75056

DATE

4/30/26



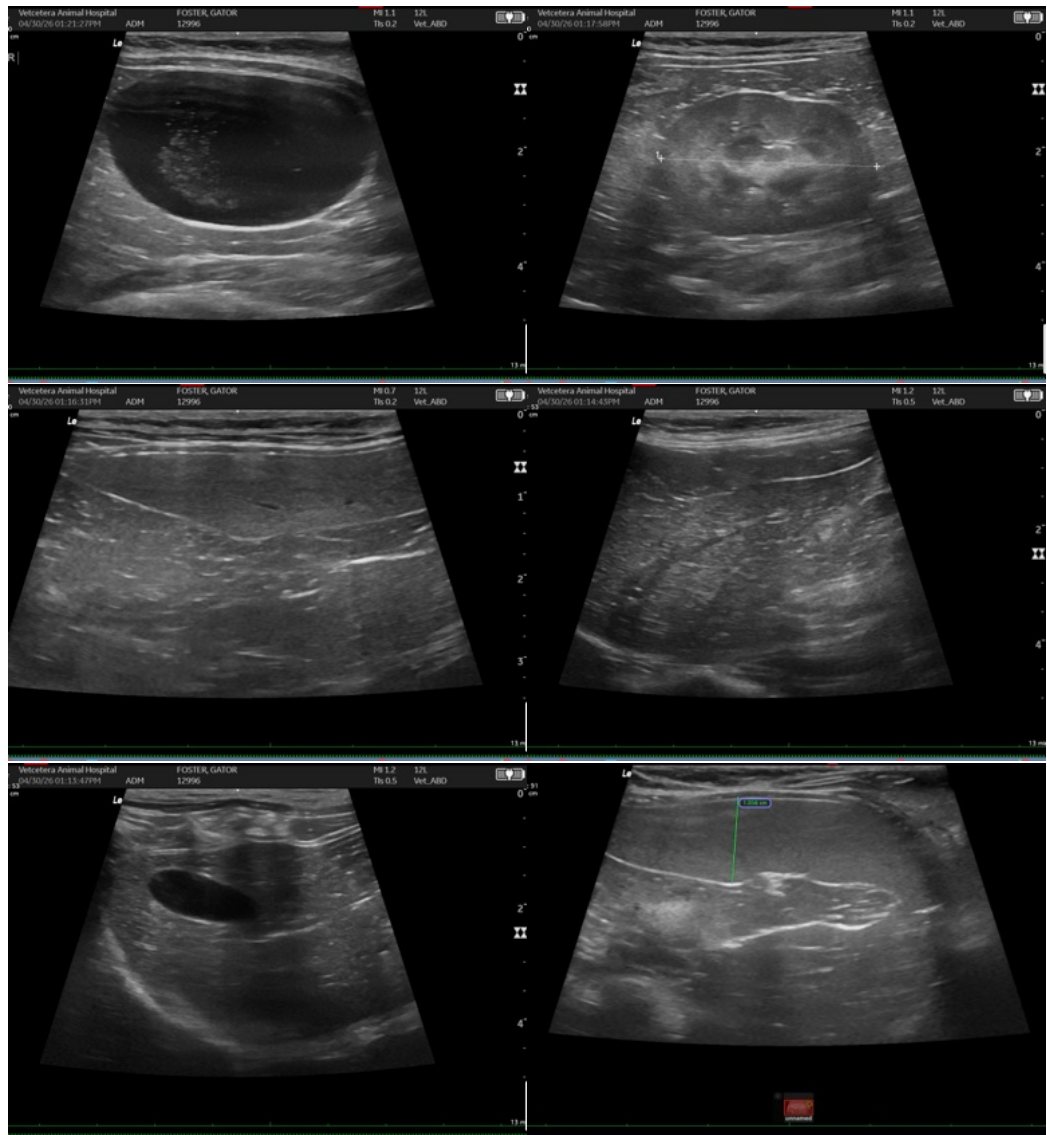

The information and recommendations provided are based on the images presented by the referring veterinarian/sonographer. No evaluation can be communicated regarding pathology that was not visible in the image/video clips provided.

Thank you for this referral. If the clinical or image interpretation does not parallel your findings or if I can be of any further assistance please contact me.

Eric Lindquist, DMV, DABVP (CFM), Cert. IVUSS, CEO of SonoPath.com

info@SonoPath.com