



PATIENT

Boomer Coffey

SPECIES

Canine

BREED

Bernese Mountain
Dog

SEX

MI

AGE

7yr

WEIGHT

39.6kg

INTERPRETED BY

Eric Lindquist, DMV
DABVP, Cert. IVUSS

IMAGING PERFORMED BY

Kathleen Byrnes,
DVM

HOSPITAL NAME

Byrnes Veterinary
Relief Services PC

REFERRING VET

Animal Emergency
Clinic of the High
Country

INVOICE

13652ag

PRESENTING CLINICAL SIGNS

P presented on 4/29 9:30am. P started acting differently yesterday. Has been losing weight and slowing down, will go off a lay alone, not eating since yesterday, labored breathing and swollen RF leg

Abnormal PE/Chem/CBC/UA Results: CBC HCT 31 (37-61), WBC 24 (5-16), Neu 20 (2.9-11), PLT 112 (148-484) Chem TP 4.1 (5.2-8.2), ALB 1.5 (2.3-4), Tbil 1.2 (0-0.9)

LIMITED ULTRASONOGRAPHIC EXAMINATION OF THE ABDOMEN

Rapid view of the abdomen revealed multiple disruptive mixed hypoechoic masses with irregular contour.

Regional abdominal free fluid and target type lesions were noted.

Enhanced surrounding mesentery and multiple enlarged hypoechoic irregular lymph nodes were present with peripheral inflammation.

Free fluid was noted in the chest, likely owing to metastatic disease.

ULTRASONOGRAPHIC FINDINGS

- Multifocal lymphoproliferative pattern involving lymph nodes, liver and thorax.

INTERPRETATION OF THE FINDINGS & FURTHER RECOMMENDATIONS

Multicentric round cell neoplasia such as histiocytic sarcoma or lymphoma is likely.

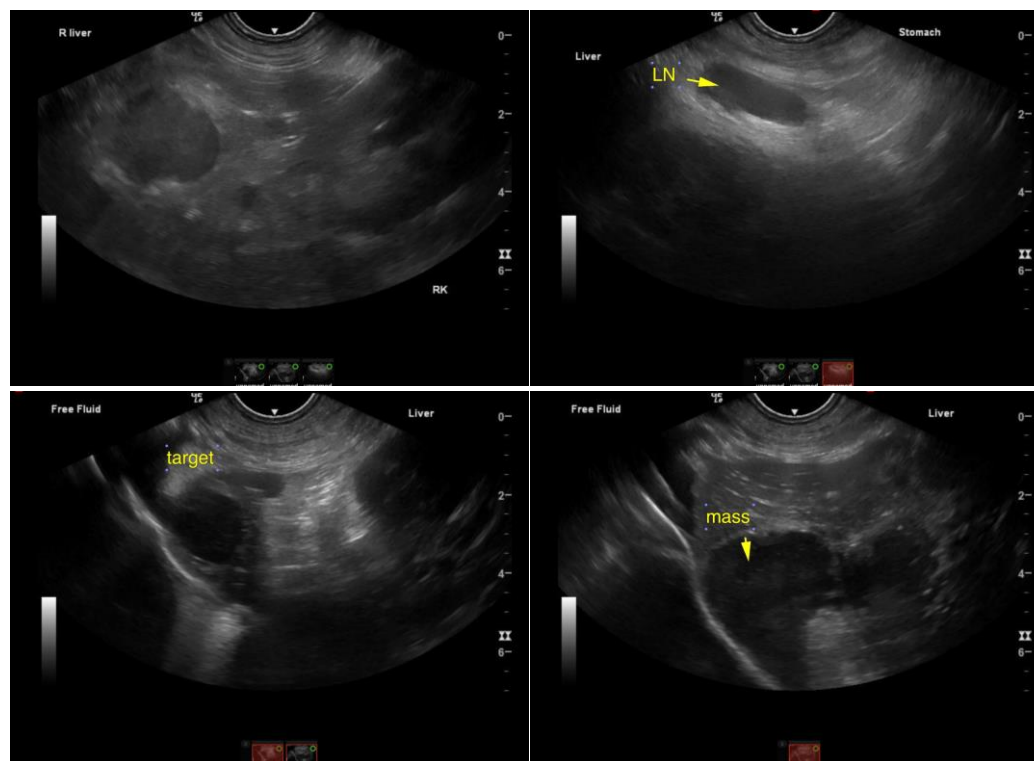

DATE

04/29/2023

The information and recommendations provided are based on the images presented by the referring



PATIENT

Boomer Coffey

veterinarian/sonographer. No evaluation can be communicated regarding pathology that was not visible in the image/video clips provided.

SPECIES

Canine

Thank you for this referral. If the clinical or image interpretation does not parallel your findings or if I can be of any further assistance, please contact me.

Eric Lindquist, DMV, DABVP, Cert. IVUSS, CEO of SonoPath.com
Eric.Lindquist@SonoPath.com

BREED

Bernese Mountain
Dog

SEX

MI

AGE

7yr

WEIGHT

39.6kg

INTERPRETED BY

Eric Lindquist, DMV
DABVP, Cert. IVUSS

**IMAGING
PERFORMED BY**

Kathleen Byrnes,
DVM

HOSPITAL NAME

Byrnes Veterinary
Relief Services PC

REFERRING VET

Animal Emergency
Clinic of the High
Country

INVOICE

13652ag

DATE

04/29/2023