



PATIENT

Harley Bowiman

SPECIES

Canine

BREED

Pitbull Mix

SEX

Female

AGE

2024

WEIGHT

85 Pounds

INTERPRETED BY

Eric Lindquist, DMV,
DABVP (Canine &
Feline), Cert. IVUSS

IMAGING PERFORMED BY

Denise Bruno, RDMS,
LVT

HOSPITAL NAME

Ideal Pet Vet Clinic

REFERRING VET

Dr. Kolta

INVOICE

36872

DATE

4/28/26

PRESENTING CLINICAL SIGNS

History: Pregnancy check + viability. Ltd study

ULTRASONOGRAPHIC EXAMINATION OF THE ABDOMEN

6 still images were submitted in this patient. Viable fetuses appeared to be present without complication based on the still image. Doppler assessment allowed for positive heartbeats. Fetal length was approximately 4.0 cm.

ULTRASONOGRAPHIC FINDINGS

- Viable pregnancy (5 viable fetuses were imaged)
- No gross pathology

INTERPRETATION OF THE FINDINGS & FURTHER RECOMMENDATIONS

The gestation is grossly approximately 35-45 days of gestation.

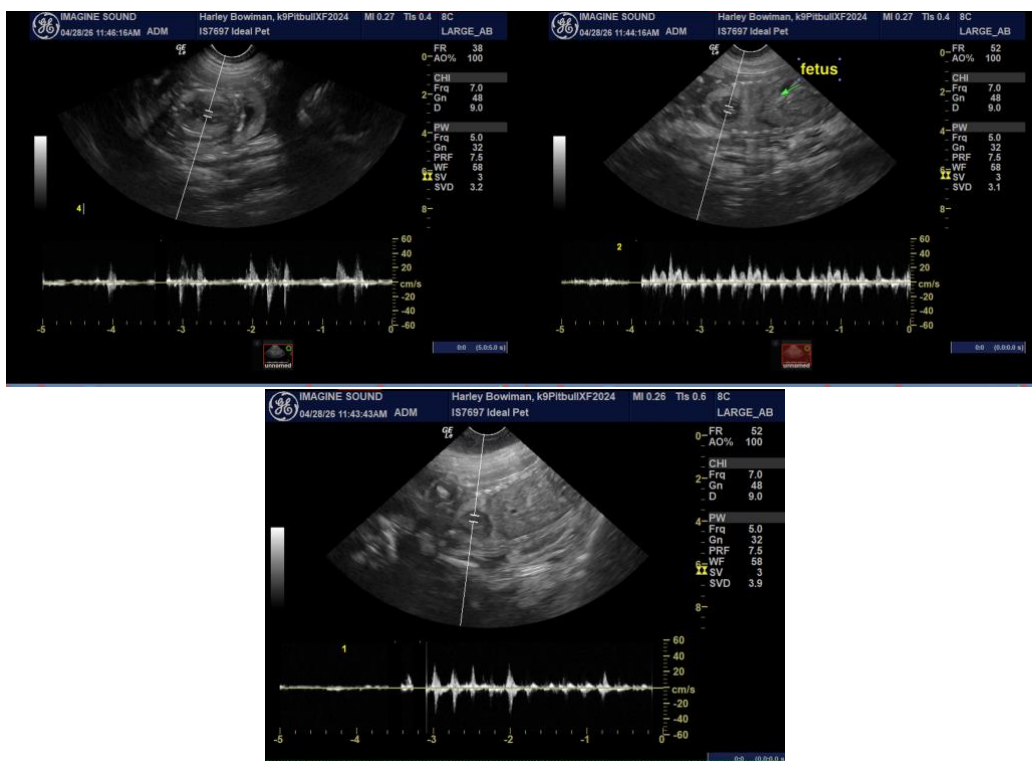

The information and recommendations provided are based on the images presented by the referring veterinarian/sonographer. No evaluation can be communicated regarding pathology that was not visible in the image/video clips provided.

Thank you for this referral. If the clinical or image interpretation does not parallel your findings or if I can be of any further assistance please contact me.



PATIENT

Harley Bowiman

Eric Lindquist, DMV, DABVP(CFM), Cert. IVUSS,
CEO, Owner, Founder -- SonoPath.com

info@SonoPath.com

SPECIES

Canine

BREED

Pitbull Mix

SEX

Female

AGE

2024

WEIGHT

85 Pounds

INTERPRETED BY

Eric Lindquist, DMV,
DABVP (Canine &
Feline), Cert. IVUSS

IMAGING PERFORMED BY

Denise Bruno, RDMS,
LVT

HOSPITAL NAME

Ideal Pet Vet Clinic

REFERRING VET

Dr. Kolta

INVOICE

36872

DATE

4/28/26