



PATIENT

Diaco Schell

SPECIES

Canine

BREED

Labrador Retriever

SEX

Neutered Male

AGE

13 Years

WEIGHT

87.2 pounds

INTERPRETED BY

Eric Lindquist, DMV,
DABVP(CFM), Cert.
IVUSS

IMAGING PERFORMED BY

Jill Rumachik

HOSPITAL NAME

Clarity Imaging LLC

REFERRING VET

Dr. Kara Hutter

INVOICE

15521

DATE

04/28/26

PRESENTING CLINICAL SIGNS

Intermittent vomiting; lethargy; inappetence for past week or two (worsening). Not responding well to Cerenia, gabapentin, omeprazole, bland diet. Occasionally groaning in pain.

Abnormal PE/Chem/CBC/UA Results: 4/27/26 - ALB = 2.1; ALP = 156; NA+ 137; HCT = 35.8%.

ULTRASONOGRAPHIC EXAMINATION OF THE ABDOMEN

Urinary System

The **bladder** in this patient was mildly thickened with slight echogenic mural changes. No calculi or masses were noted. Slight micropolypoid changes were noted. This is a frequent finding in older animals and may be linked to a history of chronic urinary tract infection or active urinary tract infection. Urinalysis would be recommended with culture if any evidence of inflammatory sediment is present. The region of the trigone and visible pelvic urethra were normal.

The **kidneys** revealed largely normal size and structure, corticomedullary definition and ratio (cortex 1/3 of medulla) were essentially maintained with some mild age-related loss of curvilinear patterns regarding the capsule and C/M junction. The cortices presented largely uniform texture with some increased echogenicity expected for his age patient. Medullary structure differed distinctly from that of the cortex and no evidence of pelvic dilation was present. The left kidney measured 6.3 cm in length. The right kidney measured 5.5 cm in length.

Adrenal Glands

Both **adrenal glands** were not visualized.

Spleen

The **spleen** revealed subtle micronodular changes with enhanced surrounding mesentery and irregular contour.

Liver

The **liver** presented mildly swollen with irregular contour and hepatic lymphadenopathy. The hepatic lymph nodes measured up to 3.0 cm. The gallbladder and common bile duct were unremarkable.

Gastrointestinal

Variable areas of **intestinal** thickening were present with reactive surrounding mesentery. The stomach and colon were unremarkable. A mixed hypoechoic irregular mod abdominal mass was present in this patient with surrounding enhanced mesentery. The mass appears to be intestinal in origin.

Pancreas

Heterogenous mixed hypoechoic parenchymal changes were noted throughout the **pancreas**.

Free Abdomen

Rapid view of the **heart** revealed no evident pathology.

ULTRASONOGRAPHIC FINDINGS



PATIENT

Diaco Schell

SPECIES

Canine

BREED

Labrador Retriever

SEX

Neutered Male

AGE

13 Years

WEIGHT

87.2 pounds

INTERPRETED BY

Eric Lindquist, DMV,
DABVP(CFM), Cert.
IVUSS

IMAGING PERFORMED BY

Jill Rumachik

HOSPITAL NAME

Clarity Imaging LLC

REFERRING VET

Dr. Kara Hutter

INVOICE

15521

DATE

04/28/26

-
- Multicentric aggressive round cell neoplastic pattern involving intestinal mass.
- Infiltrative splenic and hepatic patterns.
- Heterogenous pancreas.
- Age-related renal changes.
- Urinary bladder thickening.

INTERPRETATION OF THE FINDINGS & FURTHER RECOMMENDATIONS

FNA of the intestinal mass, spleen, liver are all indicated for staging purposes. Chemotherapeutic intervention is recommended based on cytology results.





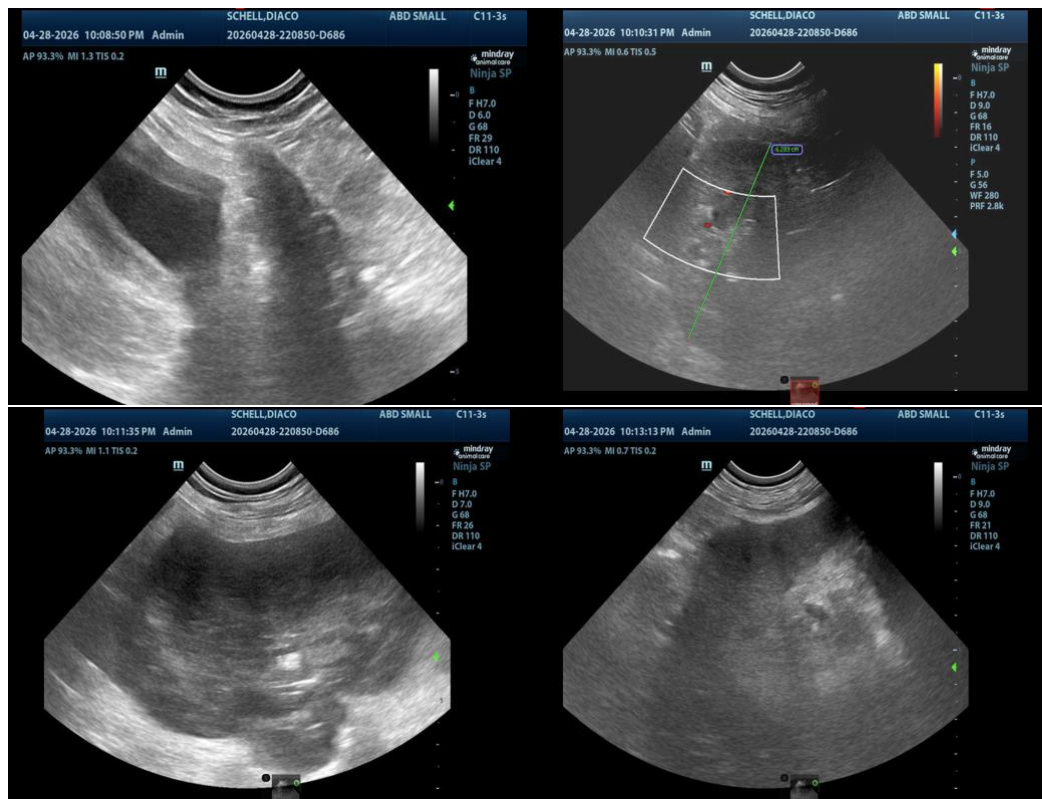

PATIENT

Diaco Schell

SPECIES

Canine

BREED

Labrador Retriever

SEX

Neutered Male

AGE

13 Years

WEIGHT

87.2 pounds

INTERPRETED BY

Eric Lindquist, DMV,
DABVP(CFM), Cert.
IVUSS

IMAGING PERFORMED BY

Jill Rumachik

HOSPITAL NAME

Clarity Imaging LLC

REFERRING VET

Dr. Kara Hutter

INVOICE

15521

DATE

04/28/26



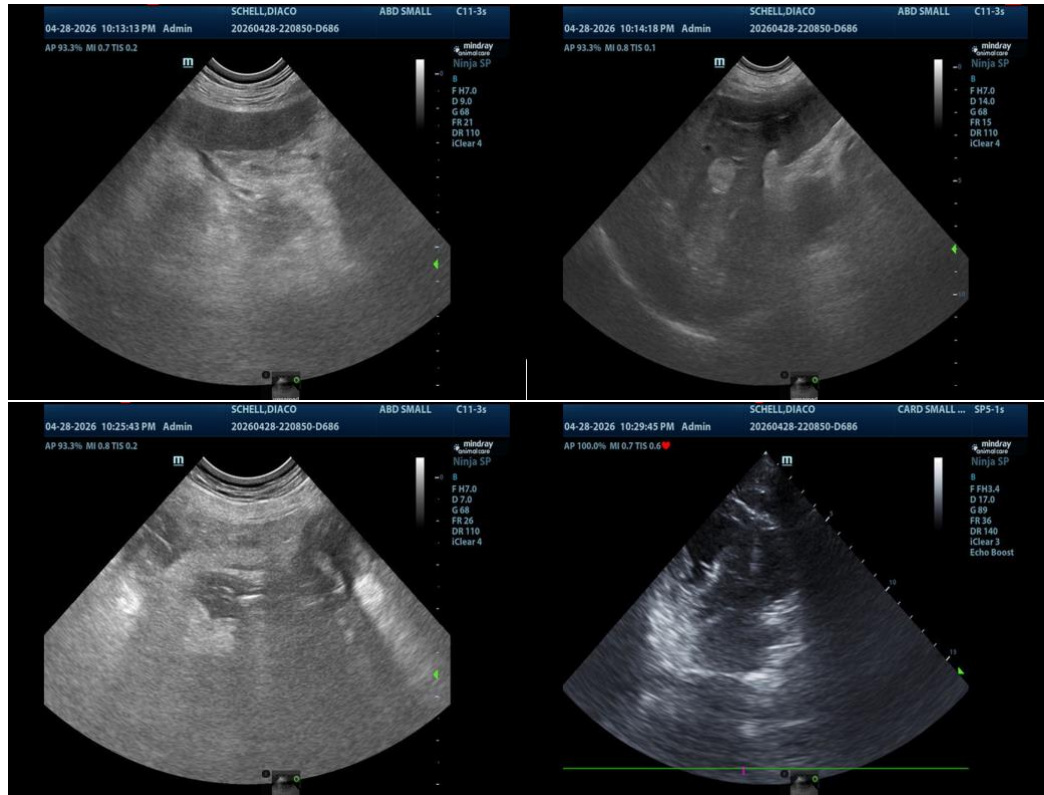

The information and recommendations provided are based on the images presented by the referring veterinarian/sonographer. No evaluation can be communicated regarding pathology that was not visible in the image/video clips provided.

Thank you for this referral. If the clinical or image interpretation does not parallel your findings or if I can be of any further assistance, please contact me.

Eric Lindquist, DMV, DABVP(CFM), Cert. IVUSS,

CEO, Owner, Founder -- SonoPath.com

info@SonoPath.com