



PATIENT PRESENTING CLINICAL SIGNS

Ellie Sanchez Pet had inadvertent access to male and tied Feb 11.

SPECIES LIMITED ULTRASONOGRAPHIC EXAMINATION

Canine The urinary bladder was unremarkable.

BREED The right horn of the uterus present slight luminal fluid. The left horn was uniform and empty. No evidence of pregnancy.

Springer Spaniel

ULTRASONOGRAPHIC FINDINGS

- SEX Slight uterine fluid

Intact Female

INTERPRETATION OF THE FINDINGS & FURTHER RECOMMENDATIONS

AGE

Very early pregnancy (less than 18 days) cannot be completely ruled out. However, no overt evidence of fetal growth. Given the reported history, pregnancy is highly unlikely. Active heat cycle or early metritis may be an issue. Recommend ovariohysterectomy if the patient is not destined to be bred.

WEIGHT

17 kg

INTERPRETED BY

Eric Lindquist, DMV
DABVP, Cert. IVUSS

IMAGING PERFORMED BY

Jenna Walsh, CVT

HOSPITAL NAME

BPH of South Eugene

REFERRING VET

Dr. Wayland

INVOICE

36805

DATE

4/11/22

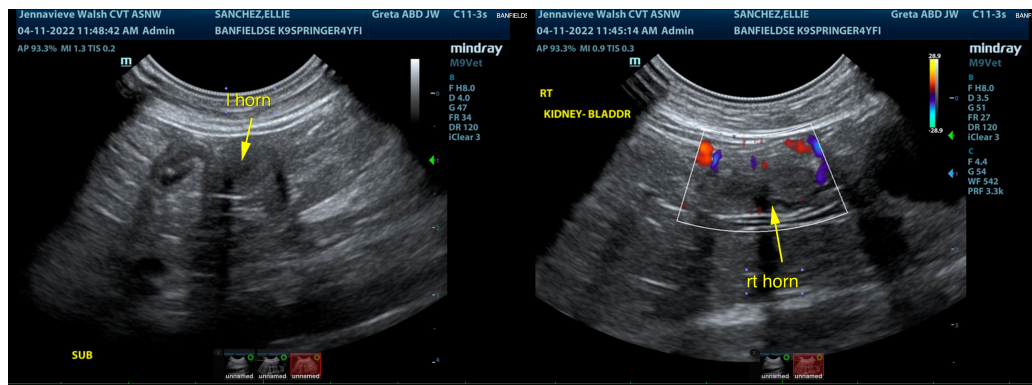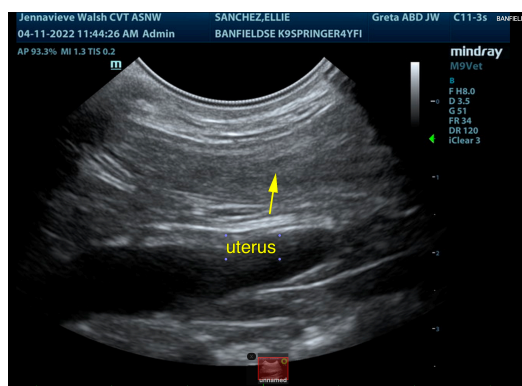



PATIENT

Ellie Sanchez

The information and recommendations provided are based on the images presented by the referring veterinarian/sonographer. No evaluation can be communicated regarding pathology that was not visible in the image/video clips provided.

SPECIES

Canine

Thank you for this referral. If the clinical or image interpretation does not parallel your findings or if I can be of any further assistance please contact me.

BREED

Springer Spaniel

Eric Lindquist, DMV, DABVP, Cert. IVUSS, CEO of SonoPath.com

info@SonoPath.com

SEX

Intact Female

AGE

4.5 Years

WEIGHT

17 kg

INTERPRETED BY

Eric Lindquist, DMV
DABVP, Cert. IVUSS

**IMAGING
PERFORMED BY**

Jenna Walsh, CVT

HOSPITAL NAME

BPH of South Eugene

REFERRING VET

Dr. Wayland

INVOICE

36805

DATE

4/11/22