



PATIENT

Lucky Stepanovic

SPECIES

Canine

BREED

Bichon Frise Mix

SEX

Neutered male

AGE

10 years

WEIGHT

25.8 lbs

INTERPRETED BY

Eric Lindquist, DMV
DABVP, Cert. IVUSS

IMAGING PERFORMED BY

Dr. Klein

HOSPITAL NAME

Alison AH

REFERRING VET

Dr. Klein

INVOICE

74008

DATE

4/1/26

PRESENTING CLINICAL SIGNS

- Pt is presented for a baseline echo. Pt was sedated using Butorphanol (0.3mg/kg). Pt was diagnosed with a grade III/VI HM approx 3 weeks ago. No C/S/V/D. Normal energy and appetite. Pt is not currently on any medication or supplements.

ULTRASONOGRAPHIC EXAMINATION OF THE HEART

8 efficiency video clips from SDEP protocol provided.

All four chambers revealed normal volumes and contractility. No pericardial or pleural effusion noted. o gross abnormalities that would preclude anesthesia.

INTERPRETATION OF THE FINDINGS & FURTHER RECOMMENDATIONS

Anesthetic risk is considered normal to mild: No gross abnormalities noted on SDEP^R Screening Echo to contraindicate anesthesia. Minimal to no left atrial enlargement noted on images presented.

- However, judicious fluid administration is advised with careful RR/RE monitoring to screen for fluid overload.
- Monitoring of blood pressure, SpO₂, CO₂, and auscultation of heart and lungs during anesthesia should be done during every procedure.

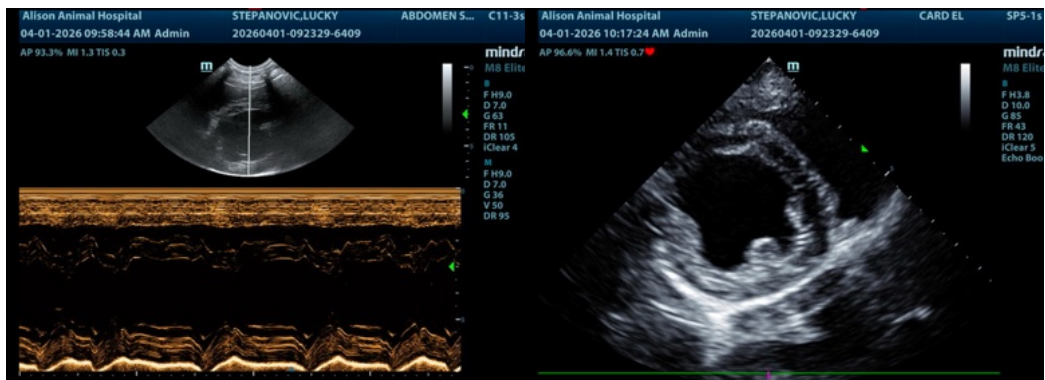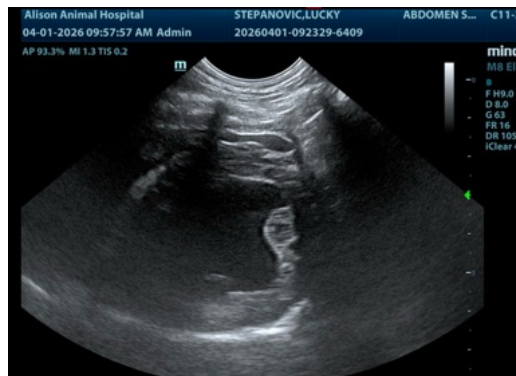



PATIENT

Lucky Stepanovic

SPECIES

Canine

BREED

Bichon Frise Mix

SEX

Neutered male

AGE

10 years

WEIGHT

25.8 lbs

INTERPRETED BY

Eric Lindquist, DMV
DABVP, Cert. IVUSS

IMAGING PERFORMED BY

Dr. Klein

HOSPITAL NAME

Alison AH

REFERRING VET

Dr. Klein

INVOICE

74008

DATE

4/1/26

The information and recommendations provided are based on the images presented by the referring veterinarian/sonographer. No evaluation can be communicated regarding pathology that was not visible in the image/video clips provided.

Thank you for this referral. If the clinical or image interpretation does not parallel your findings or if I can be of any further assistance please contact me.

Eric Lindquist, DMV, DABVP (CFM), Cert. IVUSS, CEO of SonoPath.com

info@SonoPath.com