



PATIENT

Luna Drawdy

SPECIES

Canine

BREED

Golden Retriever

SEX

Spayed Female

AGE

6 Years

WEIGHT

81.4 pounds

INTERPRETED BY

Eric Lindquist, DMV,
DABVP(CFM), Cert.
IVUSS

IMAGING PERFORMED BY

Dr. Jessica Milligan
DVM

HOSPITAL NAME

Dockside Veterinary
Imaging

REFERRING VET

Dr. Carlos Rosetti
DVM

INVOICE

14142

DATE

03/09/26

PRESENTING CLINICAL SIGNS

- Currently in ER
- 2 wk hx of intermittent lethargy and ataxia/unsteadiness, now acutely worse. Anorexia, vomiting, some diarrhea reported.
- FF seen on AFAST today
- PE: depressed mentation, pale mm, HR 180, tense abdomen with + fluid wave

Abnormal PE/Chem/CBC/UA Results: PCV 26%

ULTRASONOGRAPHIC EXAMINATION OF THE ABDOMEN

Urinary System

The **urinary bladder**, trigone, and pelvic urethra presented normal thicknesses and normal tone. The ureters were not visible which is normal. No uroliths or sediment were visualized, and anechoic urine was present. No evidence of inflammatory or neoplastic changes were noted. Ureteral papillae were normal.

The **kidneys** presented normal in size and contour with mild degenerative renal changes and pinpoint mineralizations, primarily in the right kidney. The left kidney measured 6.4 cm in length. The right kidney measured 7.14 cm in length.

Adrenal Glands

Both **adrenal glands** were visualized and recognized as having normal shape, size, position and echogenicity for this breed. The phrenic vasculature, glandular echogenicity and detail were unremarkable. Capsule, cortex, and medullary definition were normal for this age patient. The left adrenal gland measured 0.37 cm width. The right adrenal gland measured 0.43 cm width.

Spleen

The **spleen** revealed a complex mixed hypoechoic mass measuring 6.0 cm x 10.0 cm. Coalescing multiple masses and nodular changes were present with reactive surrounding mesentery.

Liver

The **liver** presented slightly heterogenous and fairly uniform with no evidence of passive congestion. The gallbladder and common bile duct were unremarkable.

Gastrointestinal

Examination of the **gastrointestinal tract** revealed a stomach and intestine free of stasis, of normal wall thickness, acceptable curvilinear mural detail, and peristaltic activity. Small and large intestine demonstrated normal luminal chyme and stool consistency respectively. No obstructive or overt infiltrative disease was noted. No associated abnormal lymphatic activity was noted.

Pancreas

The base and limbs of the **pancreas** were observed to be largely isoechoic to surrounding omental fat. Pancreatic duct and capsular contour were acceptably normal and parenchyma respected normal curvilinear patterns. No overt evidence of active inflammatory or neoplastic disease was noted.



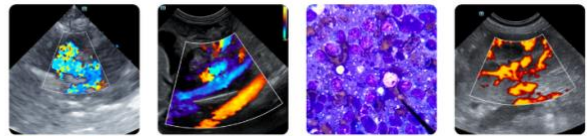

PATIENT

Free Abdomen

Luna Drawdy

A moderate amount of echogenic free fluid was noted in the abdomen consistent with hemorrhage.

SPECIES

Canine

ULTRASONOGRAPHIC FINDINGS

- Multiple splenic masses/nodules.
- Degenerative renal changes with mineralizations.
- Heterogenous liver.
- Echogenic free abdominal fluid.

BREED

Golden Retriever

INTERPRETATION OF THE FINDINGS & FURTHER RECOMMENDATIONS

SEX

Spayed Female

Given the heterogenous elemental changes noted around the spleen, there is strong concern for abdominal metastasis. The multiple splenic masses suggest a neoplastic process such as hemangiosarcoma with probable hemorrhage. No overt organ metastasis, however, micrometastasis is a strong potential. Omental spread is a strong potential as well.

AGE

6 Years

Chest radiographs and an echocardiogram are warranted to assess for metastatic disease followed by exploratory surgery. Prognosis is extremely guarded.

WEIGHT

81.4 pounds

INTERPRETED BY

Eric Lindquist, DMV,
DABVP(CFM), Cert.
IVUSS

IMAGING PERFORMED BY

Dr. Jessica Milligan
DVM

HOSPITAL NAME

Dockside Veterinary
Imaging

REFERRING VET

Dr. Carlos Rosetti
DVM

INVOICE

14142

DATE

03/09/26





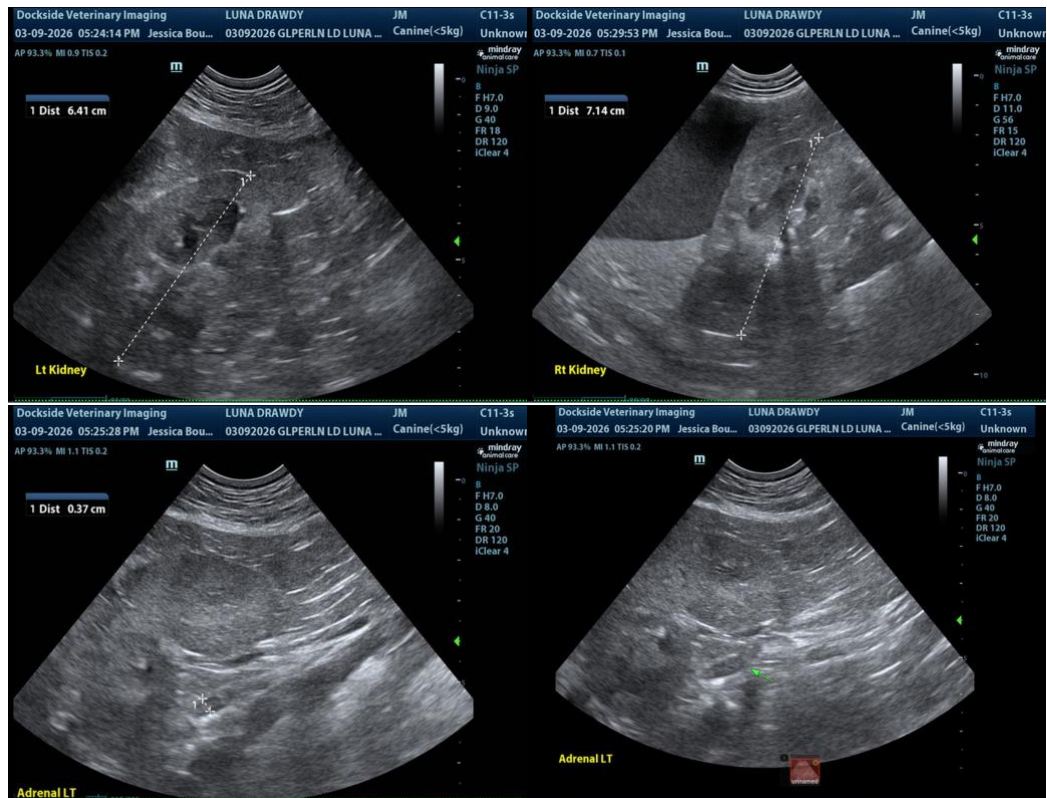

PATIENT

Luna Drawdy

SPECIES

Canine

BREED

Golden Retriever

SEX

Spayed Female

AGE

6 Years

WEIGHT

81.4 pounds

INTERPRETED BY

Eric Lindquist, DMV,
DABVP(CFM), Cert.
IVUSS

IMAGING PERFORMED BY

Dr. Jessica Milligan
DVM

HOSPITAL NAME

Dockside Veterinary
Imaging

REFERRING VET

Dr. Carlos Rosetti
DVM

INVOICE

14142

DATE

03/09/26



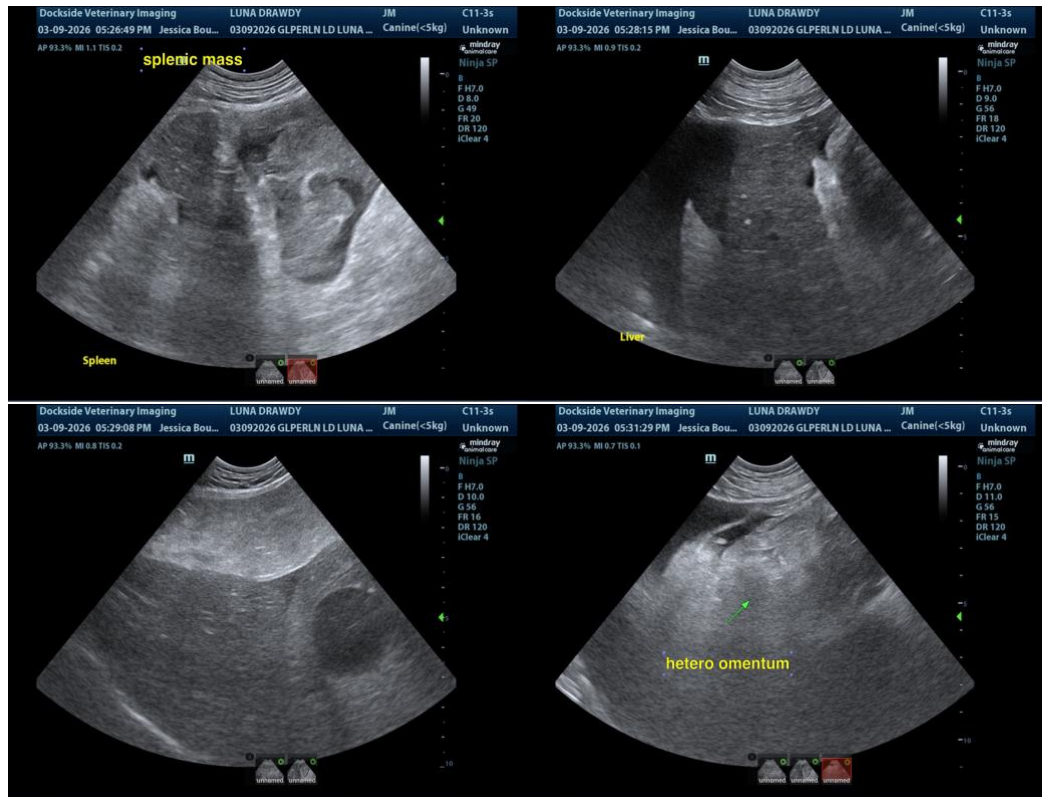

The information and recommendations provided are based on the images presented by the referring veterinarian/sonographer. No evaluation can be communicated regarding pathology that was not visible in the image/video clips provided.

Thank you for this referral. If the clinical or image interpretation does not parallel your findings or if I can be of any further assistance, please contact me.

Eric Lindquist, DMV, DABVP(CFM), Cert. IVUSS,

CEO, Owner, Founder -- SonoPath.com

info@SonoPath.com