



PATIENT

Bailey Yinger

SPECIES

Canine

BREED

Bernese Mtn Dog x
Golden Retriever

SEX

Spayed Female

AGE

5 Years

WEIGHT

79 lbs

INTERPRETED BY

Eric Lindquist, DMV,
DABVP (CFM), Cert.
IVUSS

IMAGING PERFORMED BY

Brandon

HOSPITAL NAME

Dillsburg Veterinary
Center

REFERRING VET

Dr. Hlatky

INVOICE

73509

DATE

3/9/26

PRESENTING CLINICAL SIGNS

Hyporexia end of February. was seen at rDVM and bloodwork showed elevated liver enzymes (ALKP >2000, ALT 836, TBILI 1.2). p was dewormed with pyrantel 3/6 and started on Metronidazole, Denamarin, Sucralfate, Amoxi, fortiflora SA, Cerenia and Entyce. o was able to get pet to eat small amount of Fresh Pet but refusing food past 3 days.

Abnormal PE/Chem/CBC/UA Results: ALKP >2000, ALT 836, TBILI 1.2

ULTRASONOGRAPHIC EXAMINATION OF THE ABDOMEN

Urinary System

The **urinary bladder**, trigone, and pelvic urethra presented normal thicknesses and normal tone. The ureters were not visible which is normal. No uroliths or sediment were visualized and anechoic urine was present. No evidence of inflammatory or neoplastic changes were noted. Ureteral papillae were normal.

The **kidneys** revealed normal size and structure, corticomedullary definition and ratio for this age. The cortices presented largely uniform texture with normal echogenic relationship to liver and spleen. Medullary structure differed distinctly from the cortex and no evidence of pelvic dilation was present. The capsules were acceptably uniform without significant irregularities. Left kidney measured 5.36 cm. Right kidney measured 5.95 cm.

Adrenal Glands

Both **adrenal glands** were visualized and recognized as having normal shape, size, position and echogenicity for this breed. The phrenic vasculature, glandular echogenicity and detail were unremarkable. Capsule, cortex, and medullary definition were normal for this age patient. Left measured 1.42 cm x 0.54 cm at the cranial pole and 0.42 cm at the caudal pole.

Spleen

The **spleen** was enlarged and hypoechoic with micronodular changes. Swollen contour.

Liver

The **liver** was swollen with increased portal markings and was irregular in contour. The gallbladder and common bile duct were unremarkable. Hepatic lymph nodes were enlarged up to 2.0 cm x 1.0 cm.

Gastrointestinal

Examination of the **gastrointestinal tract** revealed an unremarkable stomach and small intestine regarding structure. There were minor areas of luminal fluid noted. There was no evidence of obstructive pattern. Curvilinear patterns were retained throughout the gastrointestinal tract. Areas of hyperperistalsis were noted. This is consistent with response to irritation. The colon was unremarkable.

Pancreas

The base and limbs of the **pancreas** were observed to be largely isoechoic to surrounding omental fat. Pancreatic duct and capsular contour were acceptably normal and parenchyma respected normal curvilinear patterns. No overt evidence of active inflammatory or neoplastic disease was noted.



PATIENT

Bailey Yinger

SPECIES

Canine

BREED

Bernese Mtn Dog x
Golden Retriever

SEX

Spayed Female

AGE

5 Years

WEIGHT

79 lbs

INTERPRETED BY

Eric Lindquist, DMV,
DABVP (CFM), Cert.
IVUSS

IMAGING PERFORMED BY

Brandon

HOSPITAL NAME

Dillsburg Veterinary
Center

REFERRING VET

Dr. Hlatky

INVOICE

73509

DATE

3/9/26

Free Abdomen

Mid abdominal lymph nodes were enlarged, a grouping of which measured 1.8 cm x 2.5 cm with reactive surrounding mesentery.

Enhanced mesentery noted associated with the spleen and liver.

ULTRASONOGRAPHIC FINDINGS

- Infiltrative Splenohepatic pattern with regional lymphadenopathy – strong concern for round cell neoplasia. Splenitis and hepatitis possible yet less likely.

INTERPRETATION OF THE FINDINGS & FURTHER RECOMMENDATIONS

25-gauge FNA of the spleen and 22-gauge FNA of the liver indicated for further definition.





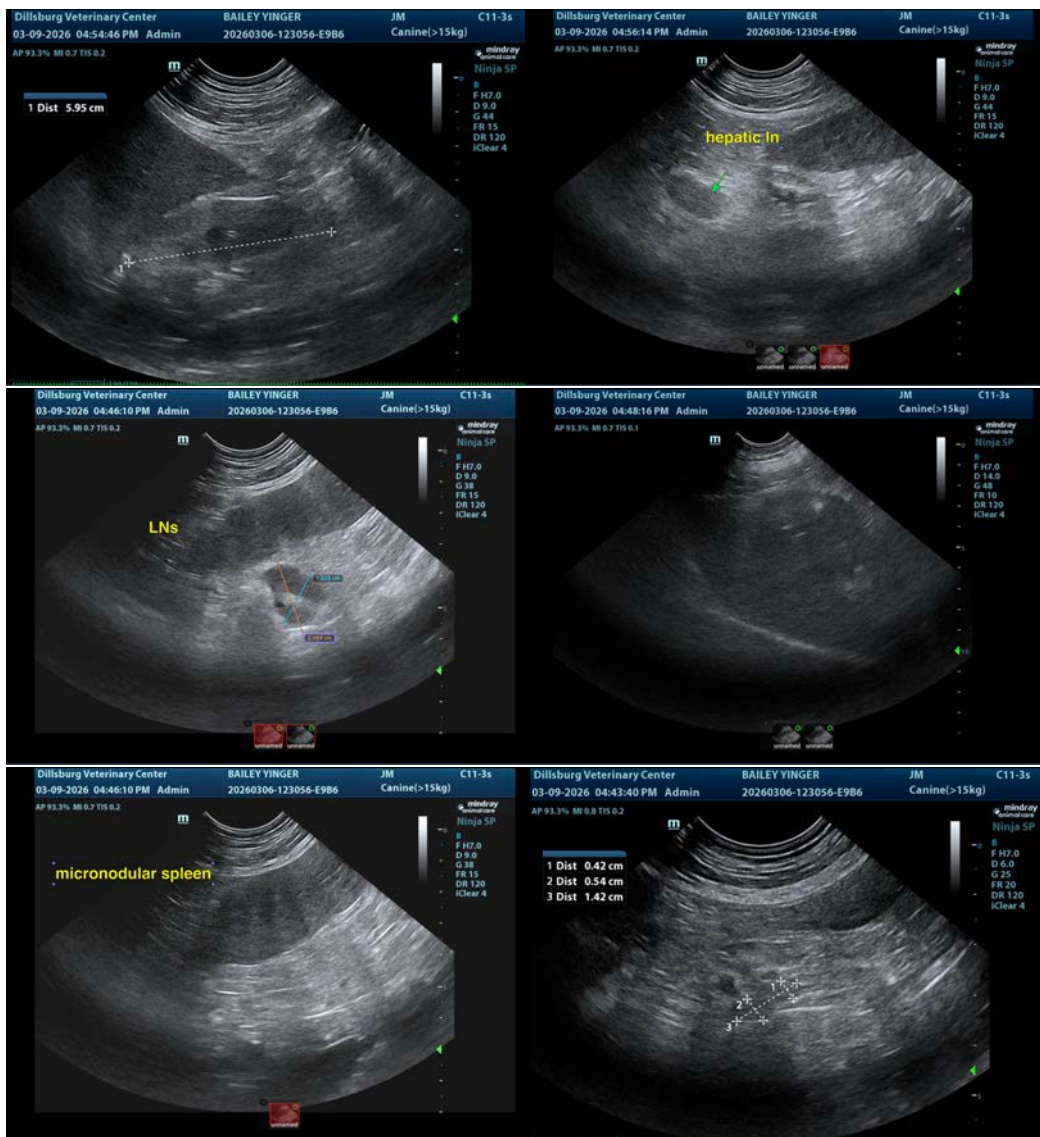

PATIENT

Bailey Yinger

SPECIES

Canine

BREED

Bernese Mtn Dog x
Golden Retriever

SEX

Spayed Female

AGE

5 Years

WEIGHT

79 lbs

INTERPRETED BY

Eric Lindquist, DMV,
DABVP (CFM), Cert.
IVUSS

IMAGING PERFORMED BY

Brandon

HOSPITAL NAME

Dillsburg Veterinary
Center

REFERRING VET

Dr. Hlatky

INVOICE

73509

DATE

3/9/26



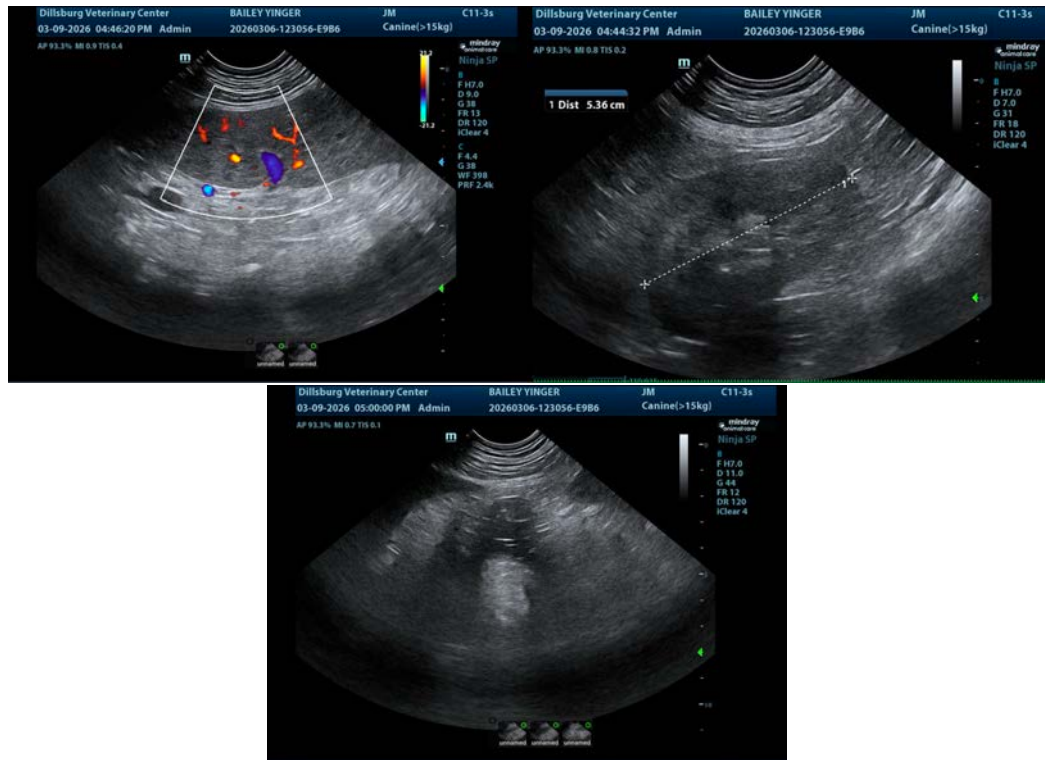

The information and recommendations provided are based on the images presented by the referring veterinarian/sonographer. No evaluation can be communicated regarding pathology that was not visible in the image/video clips provided.

Thank you for this referral. If the clinical or image interpretation does not parallel your findings or if I can be of any further assistance please contact me.

Eric Lindquist, DMV, DABVP(CFM), Cert. IVUSS,
CEO, Owner, Founder -- SonoPath.com
info@SonoPath.com