



**PATIENT**

Cassie Krzak

**SPECIES**

Canine

**BREED**

Great Pyrenees Mix

**SEX**

Spayed Female

**AGE**

3 ½ years

**WEIGHT**

73 lbs

**PRESENTING CLINICAL SIGNS**

History: Cassie is a three year old, FS, Great Pyrenees Mix with a history of recessed vulva. She has had a history of chronic UTIs. Vulvoplasty is scheduled at a specialist and bladder US was recommended prior to surgery to rule out persistent urachus, etc.

**ULTRASONOGRAPHIC EXAMINATION OF THE ABDOMEN**

**Urinary System**

The **urinary bladder**, trigone, and pelvic urethra presented normal thicknesses and normal tone. The pelvic urethra was imaged 4.0 cm beyond the cystourethral junction. The ureters were not visible which is normal. No uroliths or sediment were visualized and anechoic urine was present. No evidence of inflammatory or neoplastic changes was noted. Ureteral papillae were normal.

**ULTRASONOGRAPHIC FINDINGS**

Structurally normal urinary bladder and urethra.

**INTERPRETATION OF THE FINDINGS & FURTHER RECOMMENDATIONS**

There was no evidence of structural disease.

**INTERPRETED BY**

Eric Lindquist, DMV  
DABVP, Cert. IVUSS

**IMAGING PERFORMED BY**

Dr. Todd

**HOSPITAL NAME**

Lambs Gap AH

**REFERRING VET**

Dr. Todd

**INVOICE**

97972

**DATE**

3/31/22

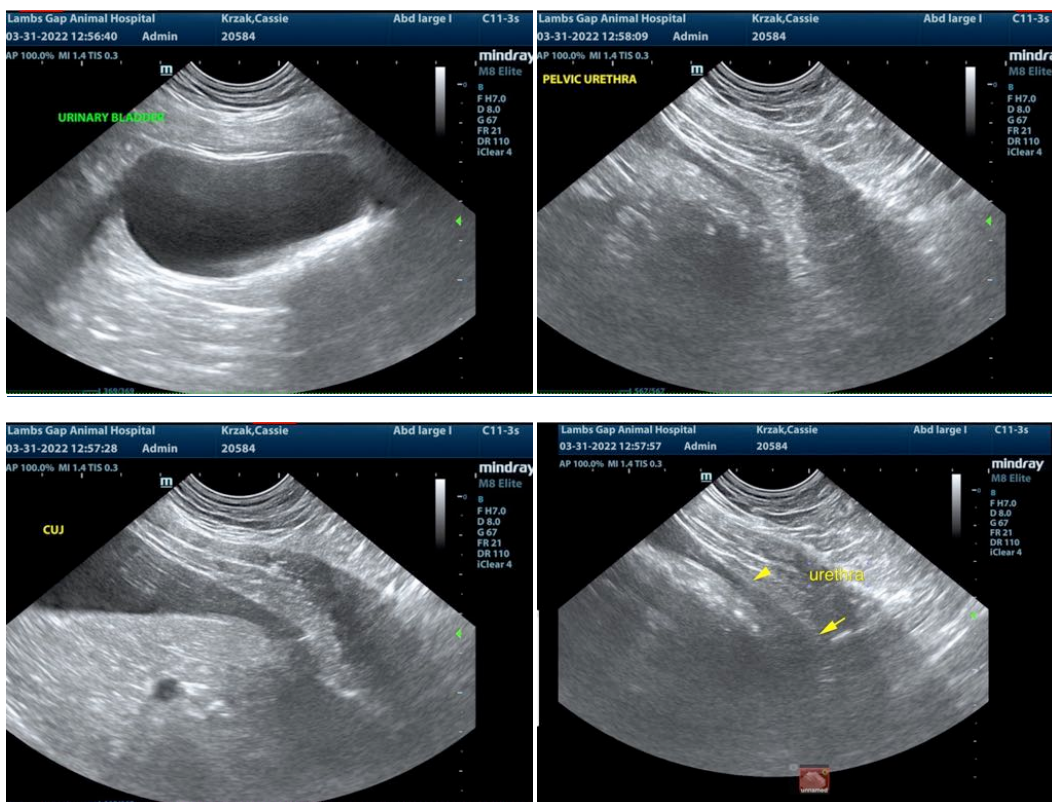



**PATIENT**

Cassie Krzak

The information and recommendations provided are based on the images presented by the referring veterinarian/sonographer. No evaluation can be communicated regarding pathology that was not visible in the image/video clips provided.

**SPECIES**

Canine

Thank you for this referral. If the clinical or image interpretation does not parallel your findings or if I can be of any further assistance please contact me.

**BREED**

Great Pyrenees Mix

Eric Lindquist, DMV, DABVP, Cert. IVUSS, CEO of SonoPath.com  
info@SonoPath.com

**SEX**

Spayed Female

**AGE**

3 ½ years

**WEIGHT**

73 lbs

**INTERPRETED BY**

Eric Lindquist, DMV  
DABVP, Cert. IVUSS

**IMAGING  
PERFORMED BY**

Dr. Todd

**HOSPITAL NAME**

Lambs Gap AH

**REFERRING VET**

Dr. Todd

**INVOICE**

97972

**DATE**

3/31/22