



PATIENT

Jezeabel Kelsoe

SPECIES

Feline

BREED

Domestic Shorthair

SEX

Spayed female

AGE

-

WEIGHT

13 lbs

INTERPRETED BY

Eric Lindquist, DMV
DABVP, Cert. IVUSS

IMAGING PERFORMED BY

Laura Klaassen

HOSPITAL NAME

Animal Care Group of
Lake Oswego

REFERRING VET

Dr. Klaassen

INVOICE

73643

DATE

3/19/26

PRESENTING CLINICAL SIGNS

- dx diabetes 2 years ago managed well 2U bid glargine
- came for annual lab work noted pancytopenia
- WBC 2.9, HCT 37% PLT 72 neut 1711 lymph 928

ULTRASONOGRAPHIC EXAMINATION OF THE ABDOMEN

Urinary System

The **urinary bladder**, trigone, and pelvic urethra presented normal thicknesses and normal tone. The ureters were not visible which is normal. No uroliths or sediment were visualized and anechoic urine was present. No evidence of inflammatory or neoplastic changes was noted. Ureteral papillae were normal.

The **kidneys** revealed normal size and structure, corticomedullary definition and ratio for this age. The cortices presented largely uniform texture with normal echogenic relationship to liver and spleen. Medullary structure differed distinctly from the cortex and no evidence of pelvic dilation was present. The capsules were acceptably uniform without significant irregularities. The right kidney measured 4.0 cm. The left kidney measured 4.3 cm.

Adrenal Glands

Both **adrenal glands** were visualized and recognized as having normal shape, size, position and echogenicity for this breed. The phrenic vasculature, glandular echogenicity and detail were unremarkable. Capsule, cortex, and medullary definition were normal for this age patient. Both adrenal glands measured 0.4 cm.

Spleen

The **spleen** was enlarged and hypoechoic with swollen contour. The spleen measured 2.18 cm.

Liver

The **liver** was diffusely hyperechoic to the falciform fat and mildly enlarged. A hypoechoic nodule was noted in the left cranial liver and measured 1.03 cm with mild disruption of architecture. Micronodular changes and slight areas of free fluid were noted. The gallbladder and common bile duct were unremarkable.

Gastrointestinal

Examination of the **gastrointestinal tract** revealed a stomach and intestine free of stasis, of normal wall thickness, acceptable curvilinear mural detail, and peristaltic activity. Small and large intestine demonstrated normal luminal chyme and stool consistency respectively. No obstructive or overt



PATIENT

Jezebel Kelsoe

SPECIES

Feline

BREED

Domestic Shorthair

SEX

Spayed female

AGE

-

WEIGHT

13 lbs

INTERPRETED BY

Eric Lindquist, DMV
DABVP, Cert. IVUSS

IMAGING PERFORMED BY

Laura Klaassen

HOSPITAL NAME

Animal Care Group of
Lake Oswego

REFERRING VET

Dr. Klaassen

INVOICE

73643

DATE

3/19/26

infiltrative disease was noted. Slight mesenteric lymph node enlargement was noted and measured up to 0.5 cm.

Pancreas

The base and limbs of the **pancreas** were observed to be largely isoechoic to surrounding omental fat. Pancreatic duct and capsular contour were acceptably normal and parenchyma respected normal curvilinear patterns. No overt evidence of active inflammatory or neoplastic disease was noted.

Free Abdomen

Slight areas of free fluid were noted.

ULTRASONOGRAPHIC FINDINGS

Splenomegaly.

Hepatomegaly with nodule.

Slight free fluid.

INTERPRETATION OF THE FINDINGS & FURTHER RECOMMENDATIONS

There is a strong concern for emerging round cell neoplasia. 25-gauge FNA of the general spleen and focal hepatic nodule is indicated. The prognosis is guarded.





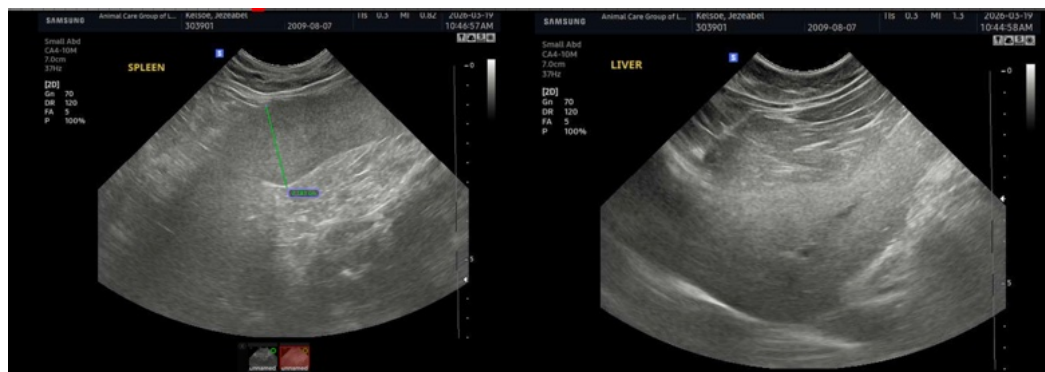

PATIENT

Jezebel Kelsoe

SPECIES

Feline

BREED

Domestic Shorthair

SEX

Spayed female

AGE

-

WEIGHT

13 lbs

INTERPRETED BY

Eric Lindquist, DMV
DABVP, Cert. IVUSS

**IMAGING
PERFORMED BY**

Laura Klaassen

HOSPITAL NAME

Animal Care Group of
Lake Oswego

REFERRING VET

Dr. Klaassen

INVOICE

73643

DATE

3/19/26



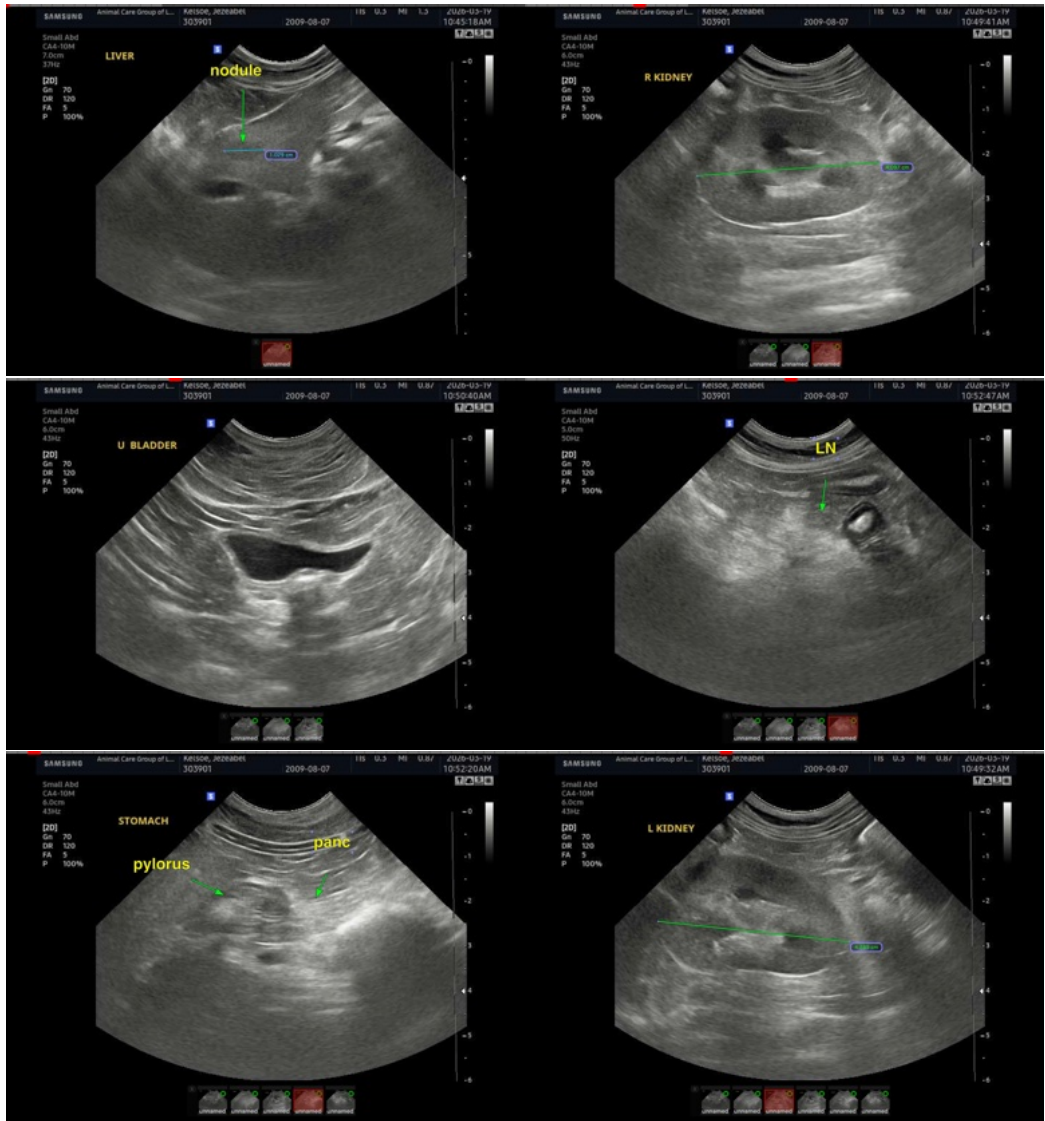

The information and recommendations provided are based on the images presented by the referring veterinarian/sonographer. No evaluation can be communicated regarding pathology that was not visible in the image/video clips provided.

Thank you for this referral. If the clinical or image interpretation does not parallel your findings or if I can be of any further assistance please contact me.

Eric Lindquist, DMV, DABVP (CFM), Cert. IVUSS, CEO of SonoPath.com

info@SonoPath.com