



PATIENT

Evie Royan

SPECIES

Canine

BREED

Great Dane x

SEX

Spayed Female

AGE

2.6 Years

WEIGHT

60 lbs

INTERPRETED BY

Eric Lindquist, DMV,
 DABVP (CFM), Cert.
 IVUSS

IMAGING PERFORMED BY

Ginny Dodd, DVM, D,
 ABVP-CFP

HOSPITAL NAME

Steele Creek

REFERRING VET

Dr. Brewbaker

INVOICE

73738

DATE

3/17/26

PRESENTING CLINICAL SIGNS

Seasonal allergies- on Cytopoint. Weakness when picked up from day care, then vomiting 3 days later. Suspected UTI- began art. Weakness continues in hindlimb, difficulty climbing steps, slow proprioception LR, vomiting now early morning

Abnormal PE/Chem/CBC/UA Results: Albumin 2.0, Glob 5.9 IDEXX Cystatin B84 UP:C- 13 USG 1.055 pH 6.5, prot +4, WBC- none, RBC 10-15, no bacteria j

ULTRASONOGRAPHIC EXAMINATION OF THE ABDOMEN

Urinary System

The **urinary bladder**, trigone, and pelvic urethra presented normal thicknesses and normal tone. The ureters were not visible which is normal. No uroliths or sediment were visualized and anechoic urine was present. No evidence of inflammatory or neoplastic changes were noted. Ureteral papillae were normal.

The **kidneys** revealed normal size and structure, corticomedullary definition and ratio for this age. The cortices presented largely uniform texture with normal echogenic relationship to liver and spleen. Medullary structure differed distinctly from the cortex and no evidence of pelvic dilation was present. The capsules were acceptably uniform without significant irregularities. Left kidney measured 6.6 cm. Right kidney measured 6.4 cm. Blood flow to the kidneys appeared subjectively excessive on power doppler assessment.

Adrenal Glands

Both **adrenal glands** were visualized and recognized as having normal shape, size, position and echogenicity for this breed. The phrenic vasculature, glandular echogenicity and detail were unremarkable. Capsule, cortex, and medullary definition were normal for this age patient. Left measured 0.63 cm at the cranial pole and 0.61 cm at the caudal pole. Right measured 2.07 cm x 0.62 cm at the cranial pole and 0.44 cm at the caudal pole.

Spleen

The **spleen** presented a smooth homogeneous parenchyma hyperechoic to liver and renal cortical parenchyma. The capsule was smooth without noticeable expansion or deviation from within the spleen or adjacent pathology. The splenic vasculature demonstrated normal volume without signs of congestion or thrombosis. No sonographic evidence of acute or chronic inflammatory, neoplastic, or infarctual changes were noted.

Liver

The **liver** images submitted revealed subjectively normal liver size, contour, and structure. Parenchymal echogenicity was naturally coarse and hypoechoic to the spleen. Vascular and biliary tracts were of normal volume with no evidence of congestion. The gallbladder presented acceptably thin walls with primarily anechoic content. The cystic and common bile ducts were normal. No pathological hepatic lymphadenopathy was evident. No overt structural evidence of inflammatory, infiltrative or regenerative pathology was evident.



PATIENT

Evie Royan

SPECIES

Canine

BREED

Great Dane x

SEX

Spayed Female

AGE

2.6 Years

WEIGHT

60 lbs

INTERPRETED BY

Eric Lindquist, DMV,
 DABVP (CFM), Cert.
 IVUS

IMAGING PERFORMED BY

Ginny Dodd, DVM, D,
 ABVP-CFP

HOSPITAL NAME

Steele Creek

REFERRING VET

Dr. Brewbaker

INVOICE

73738

DATE

3/17/26

Gastrointestinal

Examination of the **gastrointestinal tract** revealed a stomach and intestine free of stasis, of normal wall thickness, acceptable curvilinear mural detail, and peristaltic activity. Small and large intestine demonstrated normal luminal chyme and stool consistency respectively. No obstructive or overt infiltrative disease was noted. No associated abnormal lymphatic activity was noted.

Pancreas

The base and limbs of the **pancreas** were observed to be largely isoechoic to surrounding omental fat. Pancreatic duct and capsular contour were acceptably normal and parenchyma respected normal curvilinear patterns. No overt evidence of active inflammatory or neoplastic disease was noted.

ULTRASONOGRAPHIC FINDINGS

- Structurally unremarkable abdomen with subjectively hypervascular kidneys.

INTERPRETATION OF THE FINDINGS & FURTHER RECOMMENDATIONS

Infectious disease should be considered in this patient. Screening for Addison's indicated, even though the adrenal glands appear structurally normal. Blood pressure measurements recommended. EKG indicated to ensure arrhythmogenic activity is not playing a role +/- echocardiogram, given the vague clinical signs.

For an additional charge an internal medicine consult can be utilized through [Sonopath.com](http://sonopath.com). You can select the internal medicine drop down at <http://spa.sonopath.com/>.

One of the world's top internists & SonoPath associate Dr. Remo Lobetti BVSc, MMedVet, PhD, DECVIM can evaluate your case through SonoPath. <https://sonopath.com/resources/sonopath-services/internal-medicine-teleconsultation-services>





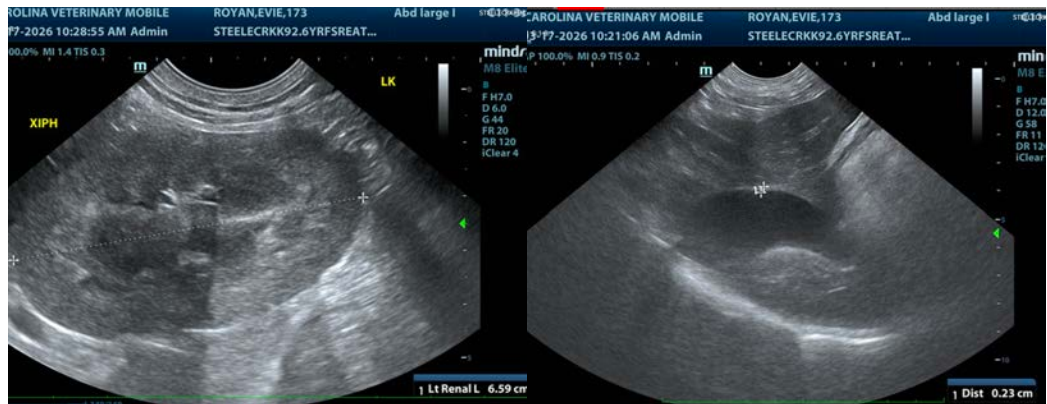

PATIENT

Evie Royan

SPECIES

Canine

BREED

Great Dane x

SEX

Spayed Female

AGE

2.6 Years

WEIGHT

60 lbs

INTERPRETED BY

Eric Lindquist, DMV,
 DABVP (CFM), Cert.
 IVUSS

IMAGING PERFORMED BY

Ginny Dodd, DVM, D,
 ABVP-CFP

HOSPITAL NAME

Steele Creek

REFERRING VET

Dr. Brewbaker

INVOICE

73738

DATE

3/17/26



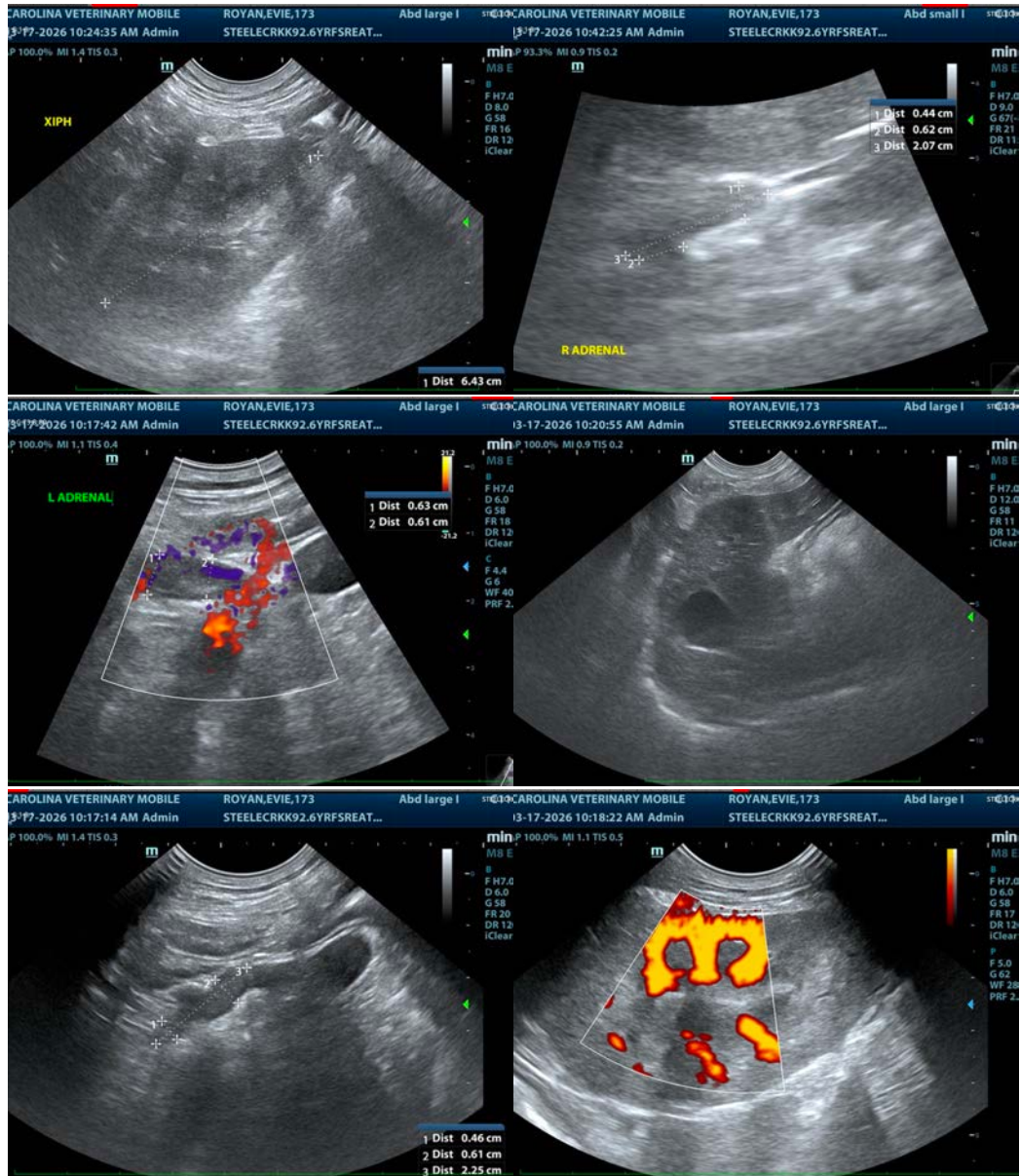

The information and recommendations provided are based on the images presented by the referring veterinarian/sonographer. No evaluation can be communicated regarding pathology that was not visible in the image/video clips provided.

Thank you for this referral. If the clinical or image interpretation does not parallel your findings or if I can be of any further assistance please contact me.

Eric Lindquist, DMV, DABVP(CFM), Cert. IVUSS,
 CEO, Owner, Founder -- SonoPath.com
info@SonoPath.com