



**PATIENT**

Taylor Swift Glotfelter

**SPECIES**

Canine

**BREED**

Greyhound

**SEX**

Spayed Female

**AGE**

9 Years 11 Months

**WEIGHT**

70 Pound

**INTERPRETED BY**

Eric Lindquist, DMV

DABVP, Cert. IVUSS

**IMAGING PERFORMED BY**

Susanne Bush

**HOSPITAL NAME**

Great Miami VC

**REFERRING VET**

Dr. Valerie White

**INVOICE**

36222

**DATE**

3/16/22

**PRESENTING CLINICAL SIGNS**

Taylor Swift presented on 3/11/22 for vomiting that contained some apparent tissue/'berry-like' material. She initially improved with supportive care (fluids, cerenia, metronidazole) and after 3 days resumed eating a small amount of dog food. Today (3/15) she vomited again. She was also given a CET dental rawhide before the vomiting.

Abnormal PE/Chem/CBC/UA Results: BAR, weight stable, physical exam unremarkable, blood work unremarkable.

**ULTRASONOGRAPHIC EXAMINATION OF THE ABDOMEN**

**Urinary System**

The **urinary bladder**, trigone, and pelvic urethra presented normal thicknesses and normal tone. The ureters were not visible which is normal. No uroliths or sediment were visualized and anechoic urine was present. No evidence of inflammatory or neoplastic changes were noted. Ureteral papillae were normal. The pelvic urethra was imaged 1.0 cm beyond the cystourethral junction.

The iliac trifurcation was unremarkable.

The **kidneys** revealed normal size and structure, corticomedullary definition and ratio for this age. The cortices presented largely uniform texture with normal echogenic relationship to liver and spleen. Medullary structure differed distinctly from the cortex and no evidence of pelvic dilation was present. The capsules were acceptably uniform without significant irregularities. The left kidney measured 6.0 cm.

**Adrenal Glands**

The **left adrenal gland** was visualized obliquely, measuring 0.60 cm. The **right adrenal gland** measured 0.60 cm.

**Spleen**

The **spleen** was uniformly enlarged and folded upon itself caudally. Slight heterogeneous parenchymal changes noted. If any weight loss is present, FNA would be indicated.

**Liver**

The **liver** images submitted revealed subjectively normal liver size, contour, and structure. Parenchymal echogenicity was naturally coarse and hypoechoic to the spleen. Vascular and biliary tracts were of normal volume with no evidence of congestion. The gallbladder presented acceptably thin walls with primarily anechoic content. The cystic and common bile ducts were normal. No pathological hepatic lymphadenopathy was evident. No overt structural evidence of inflammatory, infiltrative or regenerative pathology was evident.

**Gastrointestinal**

The **stomach** was empty. Enhanced mesentery noted around the stomach and pancreas, suggestive for inflammation. The duodenum was mildly thickened and regional inflammation.

**Pancreas**

Hypoechoic changes noted in the **pancreatic** base in a region of approximately 3.0 cm x 2.0 cm.



**PATIENT**

Taylor Swift Glotfelter

**ULTRASONOGRAPHIC FINDINGS**

- Gastroduodenitis and mild pancreatitis
- Reactive spleen

**SPECIES**

Canine

**INTERPRETATION OF THE FINDINGS & FURTHER RECOMMENDATIONS**

FNA of the spleen warranted if any weight loss is present. GI protectants, IV fluid support, 24-hour NPO all indicated with pain management. Recheck sonogram in 72-hours if the patient is not responding.

**BREED**

Greyhound

**SEX**

Spayed Female

**AGE**

9 Years 11 Months



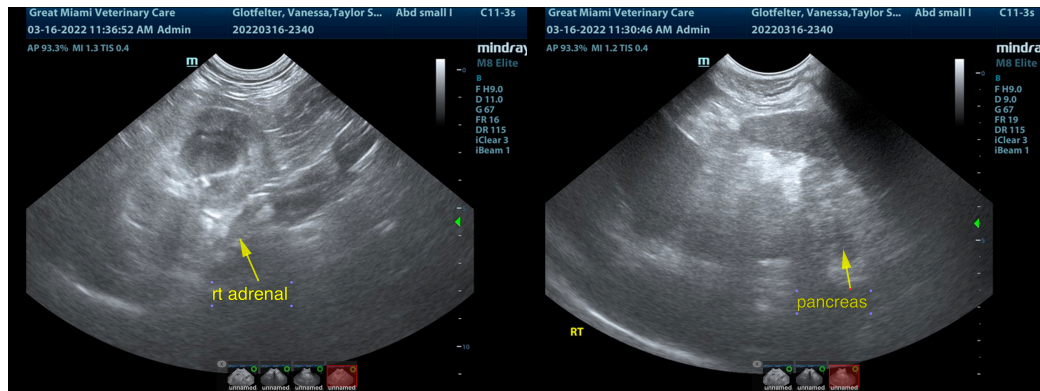

**WEIGHT**

70 Pound

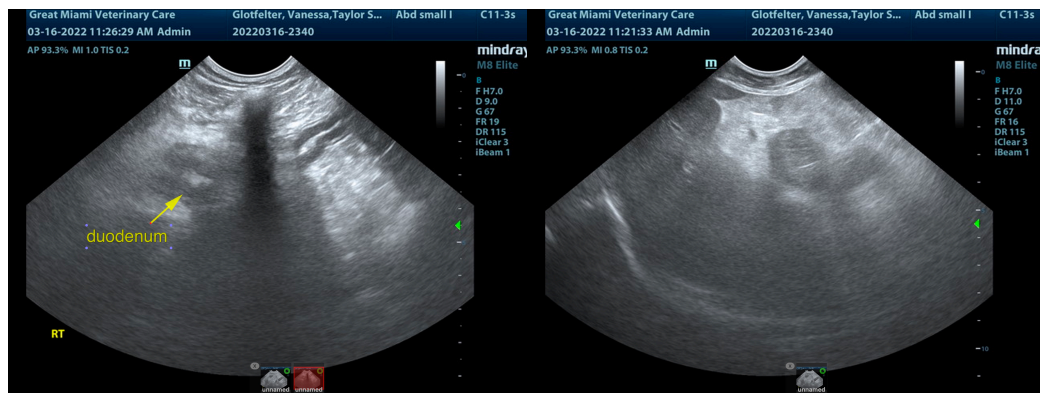

**INTERPRETED BY**

Eric Lindquist, DMV  
DABVP, Cert. IVUSS

**IMAGING PERFORMED BY**

Susanne Bush



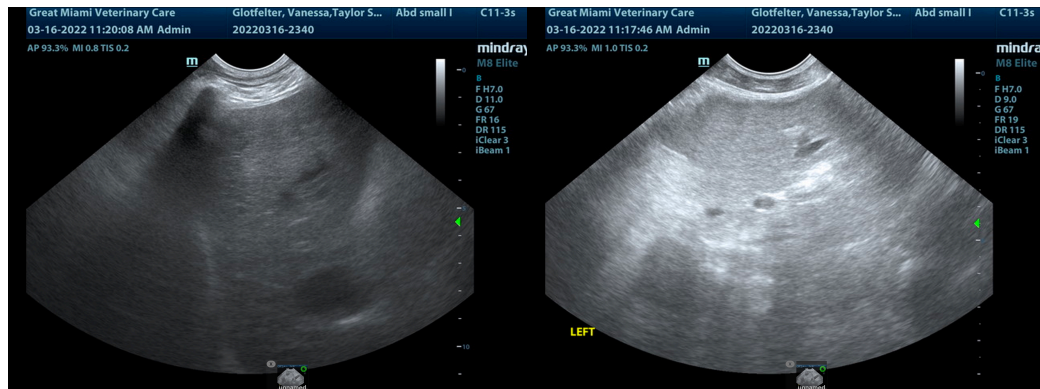

**HOSPITAL NAME**

Great Miami VC

**REFERRING VET**

Dr. Valerie White

**INVOICE**

36222

**DATE**

3/16/22



**PATIENT**

Taylor Swift Glotfelter

**SPECIES**

Canine

**BREED**

Greyhound

**SEX**

Spayed Female

**AGE**

9 Years 11 Months

**WEIGHT**

70 Pound



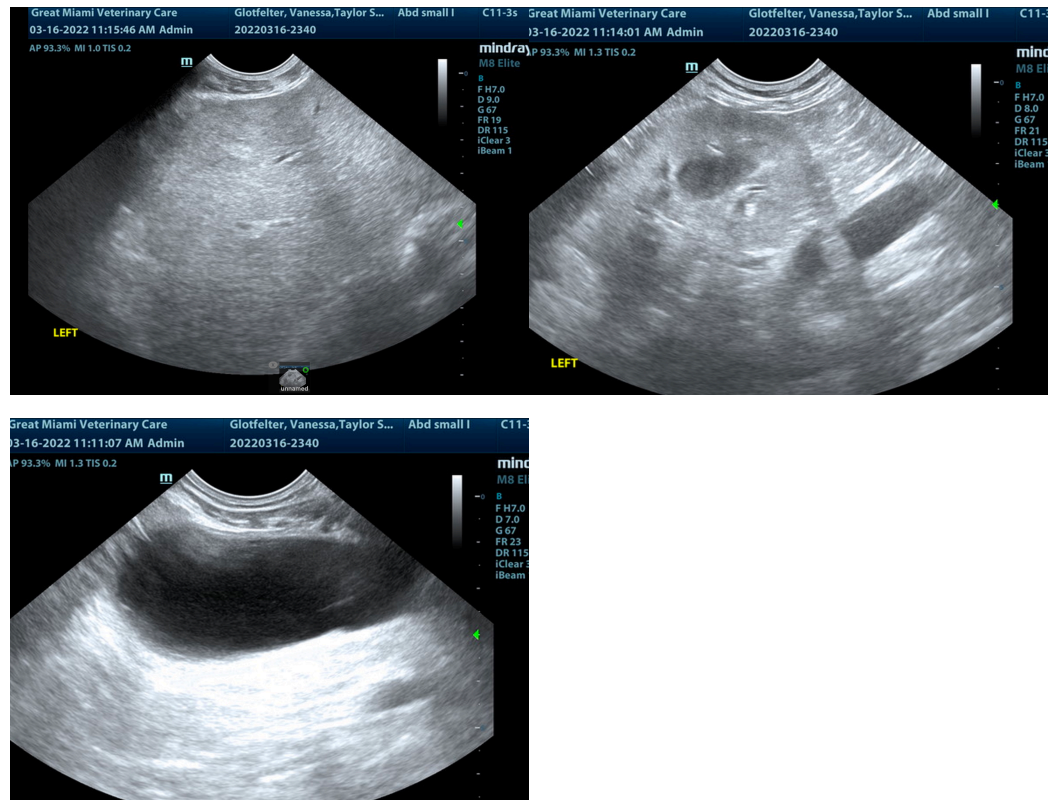

**INTERPRETED BY**

Eric Lindquist, DMV

DABVP, Cert. IVUSS

**IMAGING PERFORMED BY**

Susanne Bush

**HOSPITAL NAME**

Great Miami VC

**REFERRING VET**

Dr. Valerie White

**INVOICE**

36222

**DATE**

3/16/22

The information and recommendations provided are based on the images presented by the referring veterinarian/sonographer. No evaluation can be communicated regarding pathology that was not visible in the image/video clips provided.

Thank you for this referral. If the clinical or image interpretation does not parallel your findings or if I can be of any further assistance please contact me.

Eric Lindquist, DMV, DABVP, Cert. IVUSS, CEO of SonoPath.com

[info@SonoPath.com](mailto:info@SonoPath.com)