



PATIENT PRESENTING CLINICAL SIGNS

Brad Pitt Eller

History: Additional imaging of adrenals and prostate for comparison of AUS performed on 3/12/23 (invoice 45857) Blood pressure 171 mmHg

SPECIES

Canine

ULTRASONOGRAPHIC EXAMINATION OF THE ABDOMEN

Additional images were submitted and revealed a mixed, hypoechoic 4.0+ x 3.0+ cm undifferentiated mass in the region of the left **adrenal gland**.

BREED

Pit Bull

Sublumbar lymph nodes are enlarged, rounded and hypoechoic.

SEX

Neutered male

The region of the prostate revealed heterogenous, undifferentiated tissue as well. This may be overlying lymph nodes or prostatic pathology.

AGE

13 years

ULTRASONOGRAPHIC FINDINGS

Left adrenal mass. Left adrenal carcinoma, pheochromocytoma is suspected.

WEIGHT

80.5 lbs

INTERPRETATION OF THE FINDINGS & FURTHER RECOMMENDATIONS

Ultrasound-guided FNA of the mesenteric lymph nodes and prostate is indicated. I recommend CT evaluation for further definition of the left adrenal mass.

INTERPRETED BY

Eric Lindquist, DMV
DABVP, Cert. IVUSS



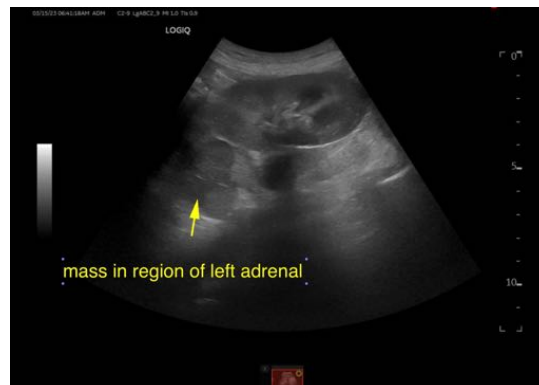

IMAGING PERFORMED BY

Dr. Ugorji

HOSPITAL NAME

Craig Road AH

REFERRING VET

Dr. Ugorji

The information and recommendations provided are based on the images presented by the referring veterinarian/sonographer. No evaluation can be communicated regarding pathology that was not visible in the image/video clips provided.

INVOICE

43316

Thank you for this referral. If the clinical or image interpretation does not parallel your findings or if I can be of any further assistance please contact me.

DATE

3/15/23

Eric Lindquist, DMV, DABVP, Cert. IVUSS, CEO of SonoPath.com
info@SonoPath.com