

PATIENT

Reika Fantin

SPECIES

Avian

BREED

Congo Grey Parrot

SEX

Female

AGE

26 years

WEIGHT

0.55 kg

INTERPRETED BY

Eric Lindquist, DMV
DABVP, Cert. IVUSS

IMAGING PERFORMED BY

Dr. Sarah Barthelemy

HOSPITAL NAME

Calgary Avian and
Exotics

REFERRING VET

Dr. Lund

INVOICE

73479

DATE

3/12/26

PRESENTING CLINICAL SIGNS

- Streak of blood in droppings (unsure if urinary or GI origin)
- Was on metronidazole - blood has recurred
- Some mild weight loss
- Diet appears fairly good, over-conditioned

ULTRASONOGRAPHIC EXAMINATION OF THE ABDOMEN

Multiple videos of the celom and heart were provided in this patient.

The liver was uniform with no evidence of pathology. The vascularity and parenchyma were uniform.

The visible gastrointestinal tract was unremarkable other than hyperperistalsis and a trace amount of free fluid noted. No overt masses were present.

ULTRASONOGRAPHIC EXAMINATION OF THE HEART

Normal contractility was noted. The heart rate was approximately 300-350.

ULTRASONOGRAPHIC FINDINGS

Hypermotile GI tract.

Normal liver.

Normal heart.

INTERPRETATION OF THE FINDINGS & FURTHER RECOMMENDATIONS

The visible organs were largely unremarkable. There was no evidence of neoplasia.





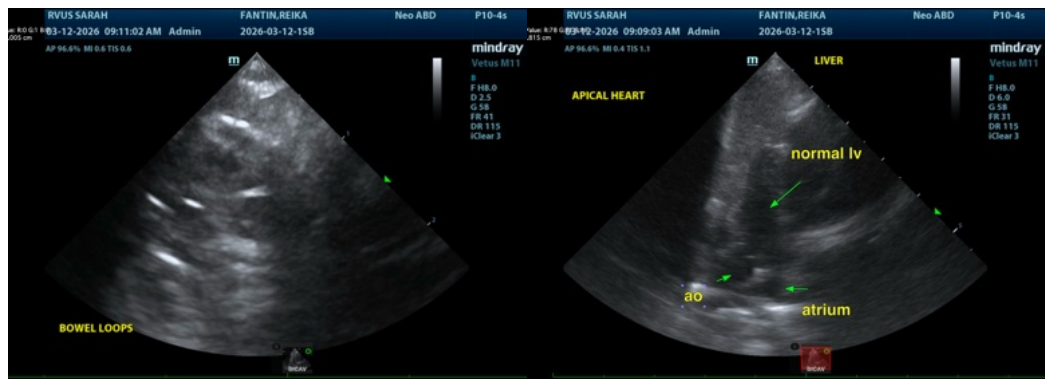

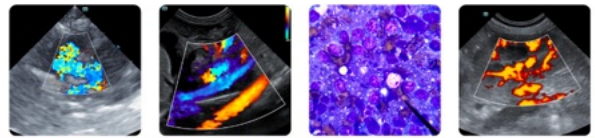

PATIENT

Reika Fantin

SPECIES

Avian

BREED

Congo Grey Parrot

SEX

Female

AGE

26 years

WEIGHT

0.55 kg

INTERPRETED BY

Eric Lindquist, DMV
DABVP, Cert. IVUSS

IMAGING PERFORMED BY

Dr. Sarah Barthelemy

HOSPITAL NAME

Calgary Avian and
Exotics

REFERRING VET

Dr. Lund

INVOICE

73479

DATE

3/12/26



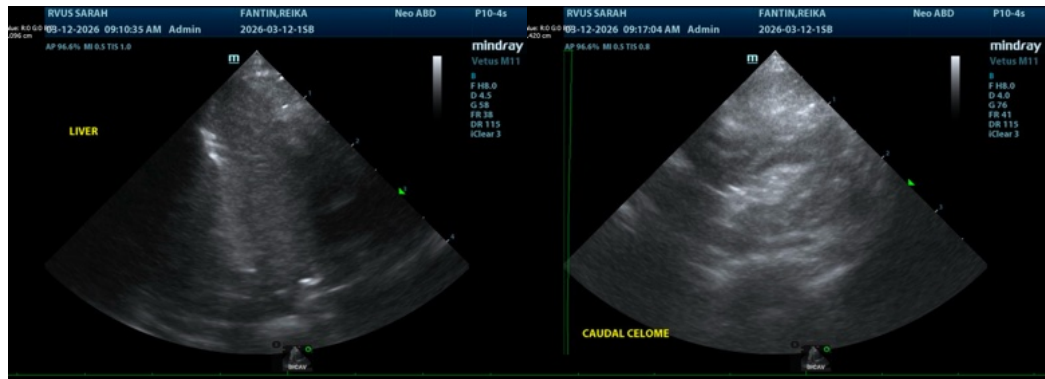

The information and recommendations provided are based on the images presented by the referring veterinarian/sonographer. No evaluation can be communicated regarding pathology that was not visible in the image/video clips provided.

Thank you for this referral. If the clinical or image interpretation does not parallel your findings or if I can be of any further assistance please contact me.

Eric Lindquist, DMV, DABVP (CFM), Cert. IVUSS, CEO of SonoPath.com

info@SonoPath.com