
PATIENT

Hudson Mendell

SPECIES

Canine

BREED

Dachshund

SEX

Spayed Female

AGE

13 Years

WEIGHT

16 lbs

INTERPRETED BY

Eric Lindquist, DMV, DABVP (CFM), Cert. IVUSS

IMAGING PERFORMED BY

Eric Lindquist, DMV, DABVP (CFM), Cert. IVUSS

HOSPITAL NAME

Butler Veterinary Hospital

REFERRING VET

Dr. Sereda

INVOICE

73622

DATE

3/12/26

PRESENTING CLINICAL SIGNS

Progressive heart murmur, coughing. Concern for rectal/colonic mass. Weight loss. On Doxycycline.

ULTRASONOGRAPHIC EXAMINATION OF THE HEART & ABDOMEN

CANINE CARDIAC PARAMETERS	MR VMAX (m/s)	TR VMAX (m/s)	LA/AO (M-Mode)	LA/AO (Heart Base; Swe)	FS (%)	EF (%)	EPSS (cm)
NORMAL PARAMETER	4.5-5.5	<2.7	1.3	Up to 1.6	28-40	40-100	<0.6
PATIENT	5.7	--	1.6	1.9	38	81	0.1
CANINE CARDIAC PARAMETERS	**HR** (BPM)	**AV VMAX** (m/s)	**PV MAX** (m/s)	**BODY WEIGHT** (lbs)	**LAD** LA MAX 4 Chamber	**LVIDd** Avg; 2D and m-mode short axis (cm)	**LVIDs** Avg; 2D and m-mode short axis (cm)
NORMAL PARAMETER	50-100	0.7-1.7	0.7-1.6				
PATIENT	213	1.3	0.73	16	3.9	2.92	--

E-wave velocity = 1.4

Cardiac Presentation

The echocardiogram for this patient presented excessive **left atrial size** expressed both in the LA/AO and LA max measurements Chamber volumes and echogenicity were normal. The cranial and caudal **mitral** valve leaflets presented vegetative thickening consistent with endocardiosis. Doppler indicated measurable insufficiency. Severe prolapse of the anterior mitral valve leaflet noted. The **left ventricle** presented thicknesses with linear contour and was not dilated nor restricted. The **myocardium** presented normal echogenicity without subjective evidence of significant fibrotic or ischemic disease. **Contractility** of the ventricular walls was adequate and in normal range for this patient evidenced by the fractional shortening measurement and subjective evaluation of the different regions of the myocardium. The **left ventricular outflow** tract demonstrated normal laminar flow and subjective structural integrity. The **right atrium** and auricle revealed normal size, structure and content. No evidence of masses was noted or chamber overload. **Tricuspid** valvular assessment demonstrated adequate linear morphology. The **right ventricle** was of normal size (1/3 diameter of LV), chordae structure, myocardial echogenicity and thickness. **Pulmonic** tract assessment revealed normal valve structure, laminar flow, and diameter (approx.1:1 pa/ao ratio). No visible **pericardial** or free pleura fluid was noted. No echographically detectable evidence of infiltrative disease was visible. Lung rockets noted in the peripheral lung fields.

Urinary System

The **urinary bladder**, trigone, and pelvic urethra presented normal thicknesses and normal tone. The ureters were not visible which is normal. No uroliths or sediment were visualized and anechoic urine was present. No evidence of inflammatory or neoplastic changes were noted. Ureteral papillae were normal.

PATIENT

Hudson Mendell

SPECIES

Canine

BREED

Dachshund

SEX

Spayed Female

AGE

13 Years

WEIGHT

16 lbs

INTERPRETED BY

Eric Lindquist, DMV, DABVP (CFM), Cert. IVUSS

IMAGING PERFORMED BY

Eric Lindquist, DMV, DABVP (CFM), Cert. IVUSS

HOSPITAL NAME

Butler Veterinary Hospital

REFERRING VET

Dr. Sereda

INVOICE

73622

DATE

3/12/26

The iliac trifurcation was unremarkable.

The **kidneys** revealed largely normal size and structure, corticomedullary definition and ratio (cortex 1/3 of medulla) were essentially maintained with some age-related loss of curvilinear patterns regarding the capsule and C/M junction. The cortices presented largely uniform texture with some increased echogenicity expected for his age patient. Medullary structure differed distinctly from that of the cortex and no evidence of pelvic dilation was present. Left kidney measured 4.74 cm. Right kidney measured 4.64 cm.

Adrenal Glands

Both **adrenal glands** were visualized and recognized as having normal shape, size, position and echogenicity for this breed. The phrenic vasculature, glandular echogenicity and detail were unremarkable. Capsule, cortex, and medullary definition were normal for this age patient. Left measured 2.0 cm x 0.50 cm. Right measured 1.92 cm x 0.76 cm at the cranial pole and 0.57 cm at the caudal pole.

Spleen

The **spleen** presented a smooth homogeneous parenchyma hyperechoic to liver and renal cortical parenchyma. The capsule was smooth without noticeable expansion or deviation from within the spleen or adjacent pathology. The splenic vasculature demonstrated normal volume without signs of congestion or thrombosis. No sonographic evidence of acute or chronic inflammatory, neoplastic, or infarctual changes were noted.

Liver

The **liver** presented minor swelling. Some age-related parenchymal remodeling was noted but likely not clinically significant at this time. Hypoechoic nodular changes noted. Vascular and biliary tracts were of normal volume and no evidence of congestion was noted. Gallbladder calculi and sand noted.

Gastrointestinal

The upper **gastrointestinal tract** was unremarkable. The deep descending colon revealed a 1.4 cm hypoechoic nodule, partially stricturing.

Pancreas

The base and limbs of the **pancreas** were observed to be largely isoechoic to surrounding omental fat. Some parenchymal remodeling, however, with mild deviation from curvilinear normalcy was observed. Pancreatic duct and capsular irregularities were present consistent with age related changes. If pain upon imaging (+ Murphy sign) was present or if the patient is focally painful in subxyphoid palpation then low-grade smoldering chronic pancreatitis should be suspected.

ULTRASONOGRAPHIC FINDINGS

- Stage B2+ valvular disease.
- Focal deep descending colonic lesion – leiomyoma, carcinoma, round cell neoplasia all possible.
- Vacuolar hepatopathy/nodular hyperplasia liver pattern with gallbladder sand.
- Age related renal and pancreatic changes.

PATIENT

Hudson Mendell

SPECIES

Canine

BREED

Dachshund

SEX

Spayed Female

AGE

13 Years

WEIGHT

16 lbs

INTERPRETED BY

Eric Lindquist, DMV, DABVP (CFM), Cert. IVUSS

IMAGING PERFORMED BY

Eric Lindquist, DMV, DABVP (CFM), Cert. IVUSS

HOSPITAL NAME

Butler Veterinary Hospital

REFERRING VET

Dr. Sereda

INVOICE

73622

DATE

3/12/26

INTERPRETATION OF THE FINDINGS & FURTHER RECOMMENDATIONS

Recommend treating this patient for B2+ to C1 valvular disease. Pimobendan 0.3 mg/kg BID, ACE inhibitor 0.5 mg/kg SID progressing to BID over 7-10 days, and Spironolactone at 1-2 mg/kg SID, Lasix at 1-2 mg/kg BID.

Monitor renal values, blood pressure. Geriatric diet indicated. Recheck in 1-3 months depending upon clinical progression.

The heart is in a somewhat precarious state with volume overload and a heart that is working to compensate for the valvular insufficiency. Target respiratory rate is < 20 resp/minute after therapy. After initiating therapy, I recommend recheck on the clinical exam, BUN, Creatinine, USG, Chest radiographs & Blood pressure in 5-7 days. Recheck echo in 1 month. Earlier if clinical decompensation is occurring. I do not recommend anesthesia at this time until stabilization has occurred on the recommended medications. Repeat preanesthetic echo is ideal if anesthesia is eventually necessary.

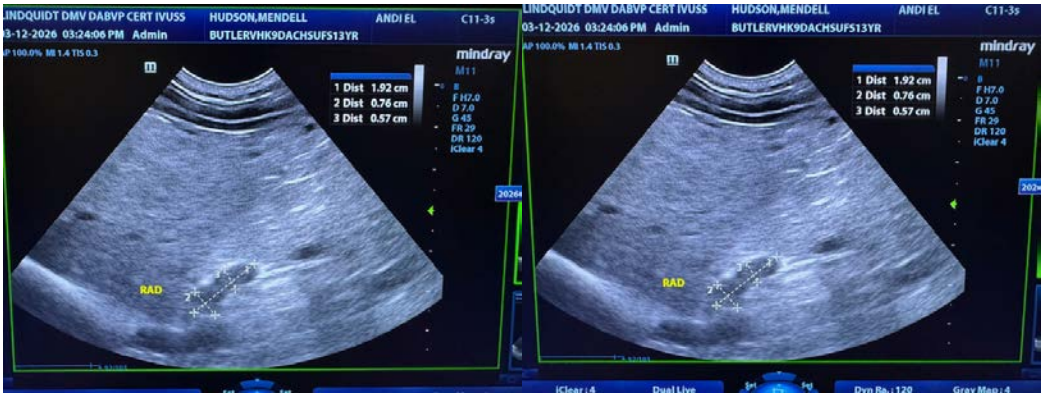

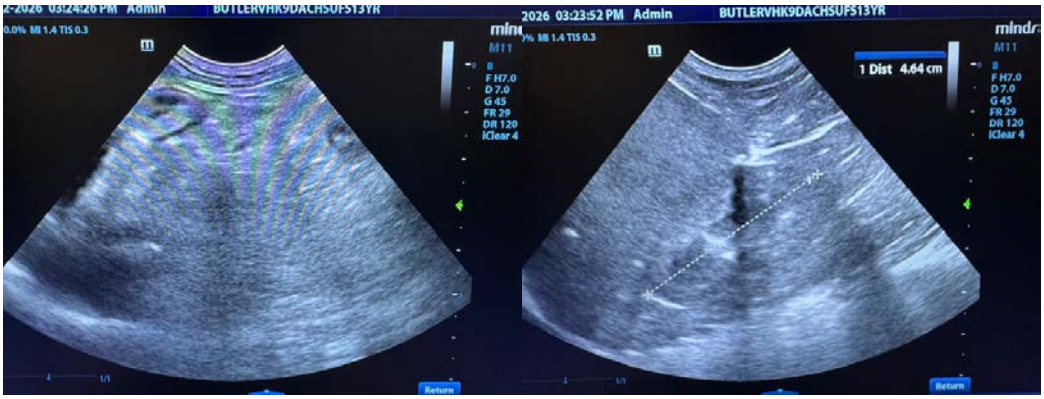

New Jersey Mobile
FUELED BY SONOPATH VETERINARY ULTRASOUND

Clinical Sonography & Telecytology
Educational Teleconsultation Services™

SonoPath www.SonoPath.com info@sonopath.com 800.838.4268

PATIENT

Hudson Mendell

SPECIES

Canine

BREED

Dachshund

SEX

Spayed Female

AGE

13 Years

WEIGHT

16 lbs

INTERPRETED BY

Eric Lindquist, DMV, DABVP (CFM), Cert. IVUSS

IMAGING PERFORMED BY

Eric Lindquist, DMV, DABVP (CFM), Cert. IVUSS

HOSPITAL NAME

Butler Veterinary Hospital

REFERRING VET

Dr. Sereda

INVOICE

73622

DATE

3/12/26

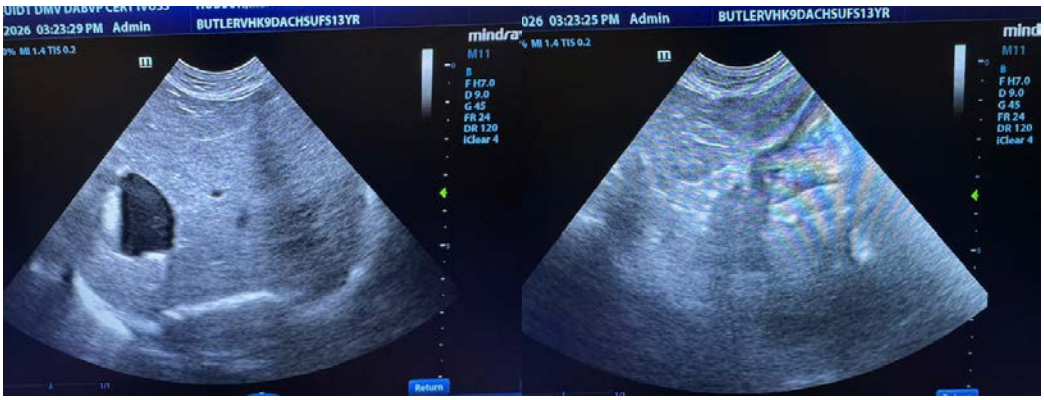

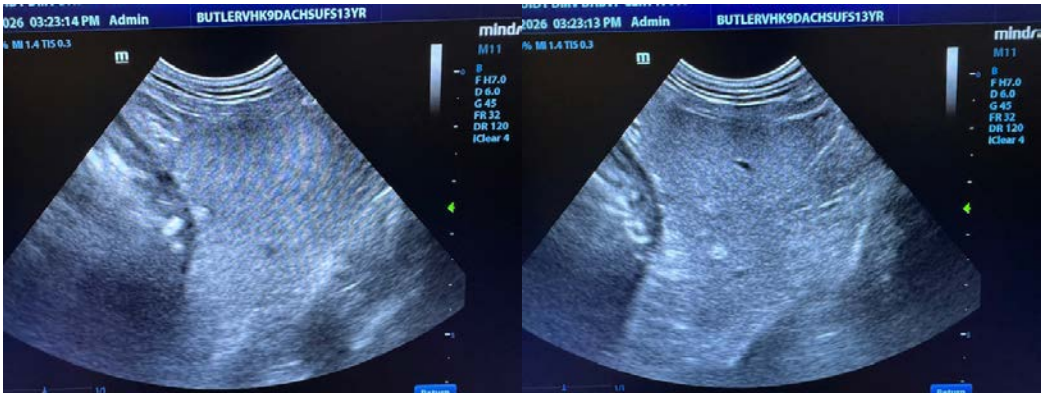

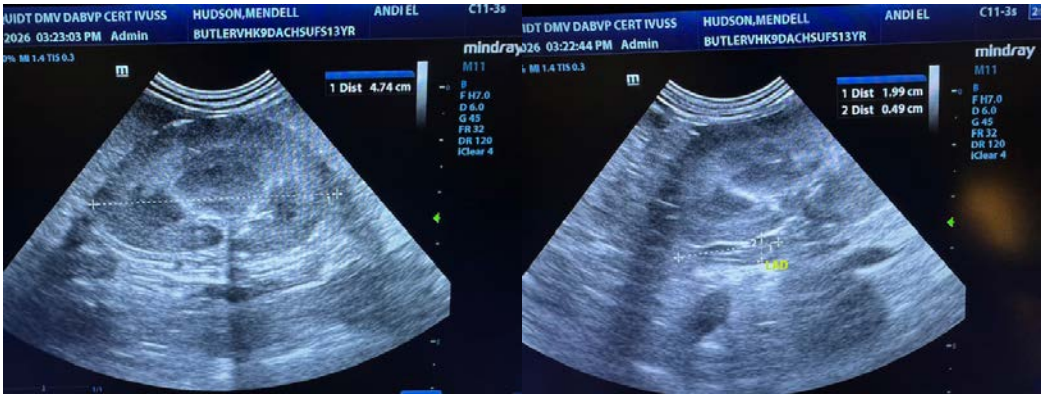

New Jersey Mobile
FUELED BY SONOPATH VETERINARY ULTRASOUND

Clinical Sonography & Telecytology
Educational Teleconsultation Services™

SonoPath www.SonoPath.com info@sonopath.com 800.838.4268

PATIENT

Hudson Mendell

SPECIES

Canine

BREED

Dachshund

SEX

Spayed Female

AGE

13 Years

WEIGHT

16 lbs

INTERPRETED BY

Eric Lindquist, DMV, DABVP (CFM), Cert. IVUSS

IMAGING PERFORMED BY

Eric Lindquist, DMV, DABVP (CFM), Cert. IVUSS

HOSPITAL NAME

Butler Veterinary Hospital

REFERRING VET

Dr. Sereda

INVOICE

73622

DATE

3/12/26

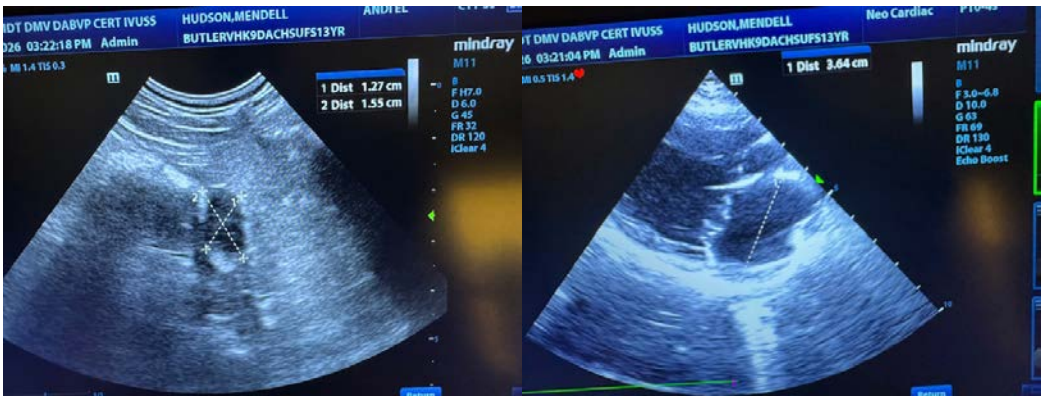

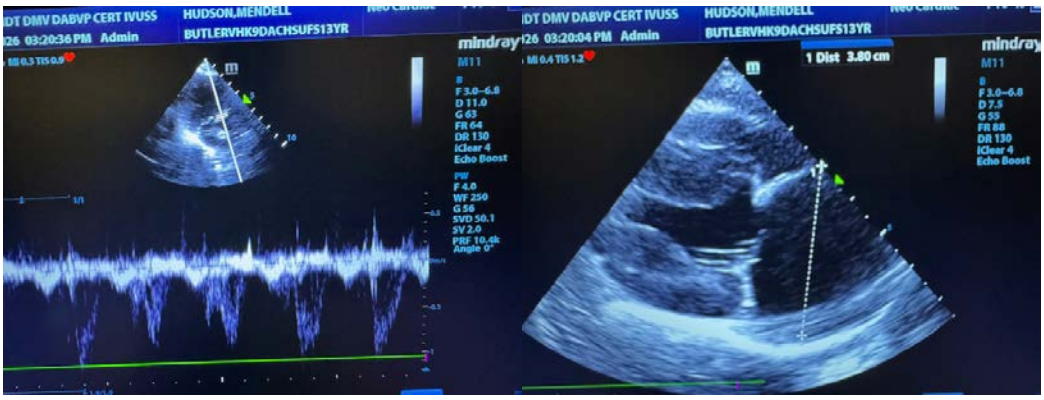

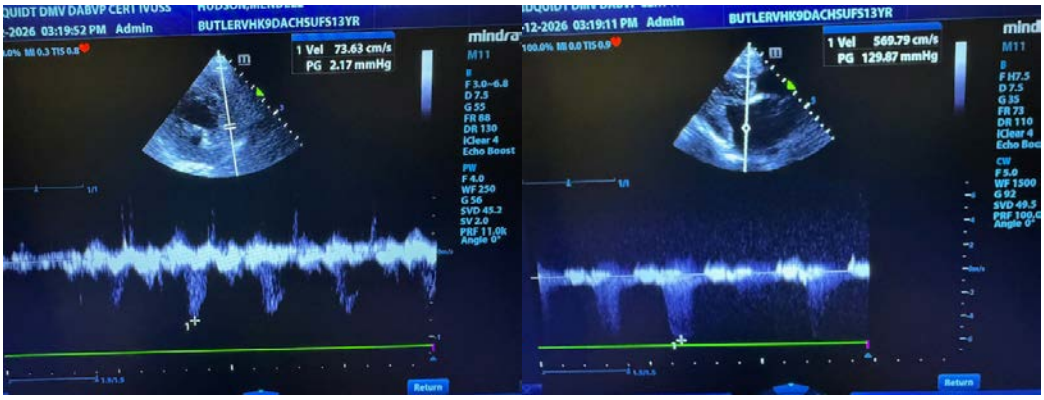

New Jersey Mobile
FUELED BY SONOPATH VETERINARY ULTRASOUND

Clinical Sonography & Telecytology
Educational Teleconsultation Services™

SonoPath www.SonoPath.com info@sonopath.com 800.838.4268

PATIENT

Hudson Mendell

SPECIES

Canine

BREED

Dachshund

SEX

Spayed Female

AGE

13 Years

WEIGHT

16 lbs

INTERPRETED BY

Eric Lindquist, DMV, DABVP (CFM), Cert. IVUSS

IMAGING PERFORMED BY

Eric Lindquist, DMV, DABVP (CFM), Cert. IVUSS

HOSPITAL NAME

Butler Veterinary Hospital

REFERRING VET

Dr. Sereda

INVOICE

73622

DATE

3/12/26

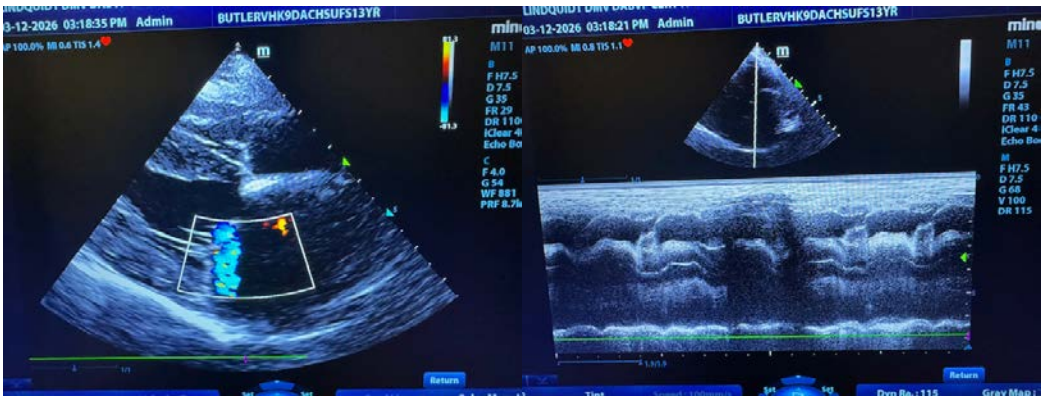

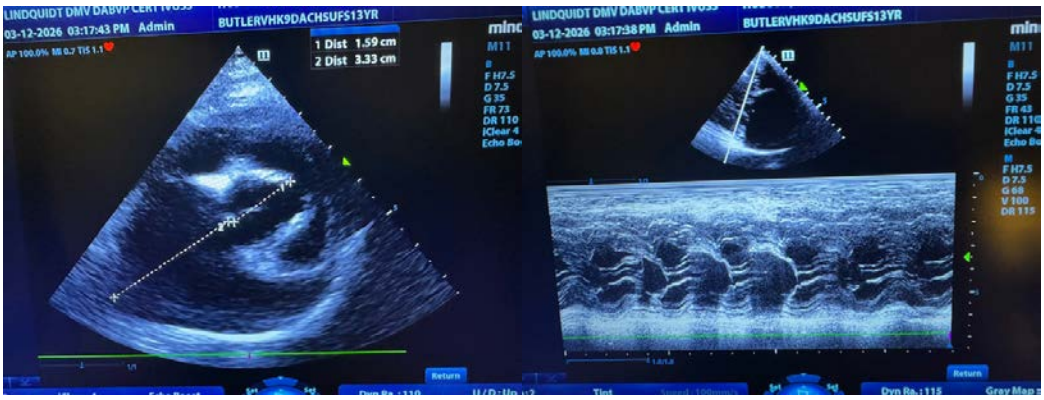

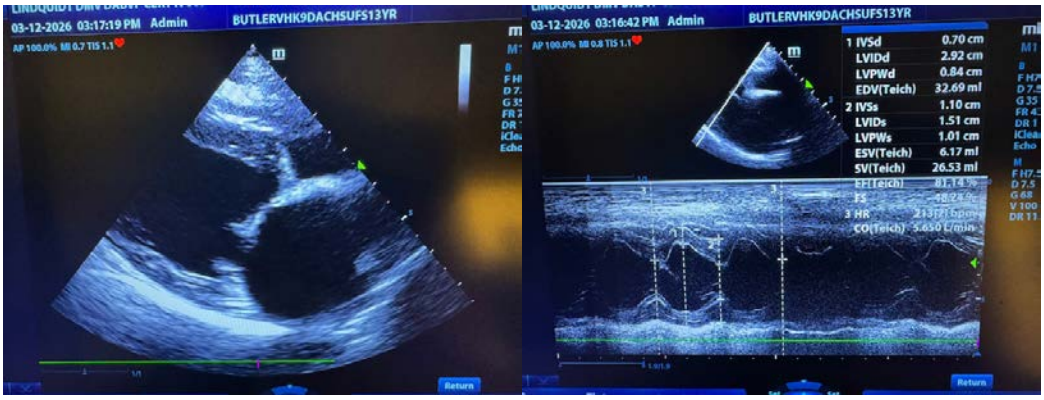

New Jersey Mobile
FUELED BY SONOPATH VETERINARY ULTRASOUND

Clinical Sonography & Telecytology
Educational Teleconsultation Services™

SonoPath www.SonoPath.com info@sonopath.com 800.838.4268

PATIENT

Hudson Mendell

SPECIES

Canine

BREED

Dachshund

SEX

Spayed Female

AGE

13 Years

WEIGHT

16 lbs

INTERPRETED BY

Eric Lindquist, DMV, DABVP (CFM), Cert. IVUSS

IMAGING PERFORMED BY

Eric Lindquist, DMV, DABVP (CFM), Cert. IVUSS

HOSPITAL NAME

Butler Veterinary Hospital

REFERRING VET

Dr. Sereda

INVOICE

73622

DATE

3/12/26

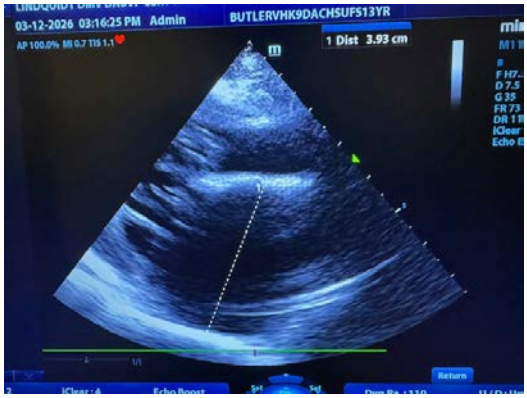

The information and recommendations provided are based on the images presented by the referring veterinarian/sonographer. No evaluation can be communicated regarding pathology that was not visible in the image/video clips provided.

Thank you for this referral. If the clinical or image interpretation does not parallel your findings or if I can be of any further assistance please contact me.

Eric Lindquist, DMV, DABVP(CFM), Cert. IVUSS,
CEO, Owner, Founder -- SonoPath.com
info@SonoPath.com