



PATIENT

The Hoot Bryant

SPECIES

Feline

BREED

Maine Coon Cat

SEX

Spayed Female

AGE

10 Years

WEIGHT

10.4 Pounds

INTERPRETED BY

Eric Lindquist, DMV

DABVP, Cert. IVUSS

IMAGING PERFORMED BY

Dr. Ebersole

HOSPITAL NAME

Scanvet

REFERRING VET

Dr. Drummond

INVOICE

36117

DATE

3/11/22

PRESENTING CLINICAL SIGNS

Weight loss, lethargy and decreased appetite x 3-4 days. FNA done of liver. Sedated with Propofol. Abnormal PE/Chem/CBC/UA Results: PE: tense abdomen RADS: Possible liver mass and possible mid-abdominal soft tissue density. BW: WBC 3.7k, ALP 181, ALT 612, T Bili 1.2

ULTRASONOGRAPHIC EXAMINATION OF THE ABDOMEN

Urinary System

The **urinary bladder**, trigone, and pelvic urethra presented normal thicknesses and normal tone. The ureters were not visible which is normal. No uroliths or sediment were visualized and anechoic urine was present. No evidence of inflammatory or neoplastic changes were noted. Ureteral papillae were normal.

The **kidneys** revealed normal size and structure, corticomedullary definition and ratio for this age. The cortices presented largely uniform texture with normal echogenic relationship to liver and spleen. Medullary structure differed distinctly from the cortex and no evidence of pelvic dilation was present. The capsules were acceptably uniform without significant irregularities. The left kidney measured 3.8 cm. The right kidney measured 3.73 cm.

Adrenal Glands

The regions of the **adrenal glands** were unremarkable.

Spleen

The **spleen** was enlarged and hypoechoic with scalloping contour. Coalescing micronodular changes noted. The spleen measured 1.3 cm in width.

Liver

The **liver** was enlarged and irregular with disrupted architecture, suggestive for infiltrative disease. Hepatic lymph nodes were enlarged. The gallbladder was unremarkable.

Gastrointestinal

The **gastric** lumen revealed mild progressively shadowing material, consistent with likely hairball accumulation. The small intestine and colon were unremarkable. Mesenteric lymph nodes were enlarged, hypoechoic and irregular with enhanced surrounding mesentery, a grouping of which measured approximately 2.5 cm.

Pancreas

The base and limbs of the **pancreas** were observed to be largely isoechoic to surrounding omental fat. Pancreatic duct and capsular contour were acceptably normal and parenchyma respected normal curvilinear patterns. No overt evidence of active inflammatory or neoplastic disease was noted.

Free Abdomen

Areas of free fluid noted owing to lymphatic obstruction.

ULTRASONOGRAPHIC FINDINGS

- Splenohepatic and mesenteric lymph node infiltrative pattern – strongly suggestive for round cell neoplasia/lymphoma.



PATIENT

The Hoot Bryant

SPECIES

Feline

BREED

Maine Coon Cat

SEX

Spayed Female

AGE

10 Years

WEIGHT

10.4 Pounds

INTERPRETED BY

Eric Lindquist, DMV
DABVP, Cert. IVUSS

IMAGING PERFORMED BY

Dr. Ebersole

HOSPITAL NAME

Scanvet

REFERRING VET

Dr. Drummond

INVOICE

36117

DATE

3/11/22

INTERPRETATION OF THE FINDINGS & FURTHER RECOMMENDATIONS

Based on cytology results, immediate chemotherapeutic intervention recommended. This is a particularly aggressive presentation. Prognosis long-term is poor depending upon responsiveness to chemotherapy.





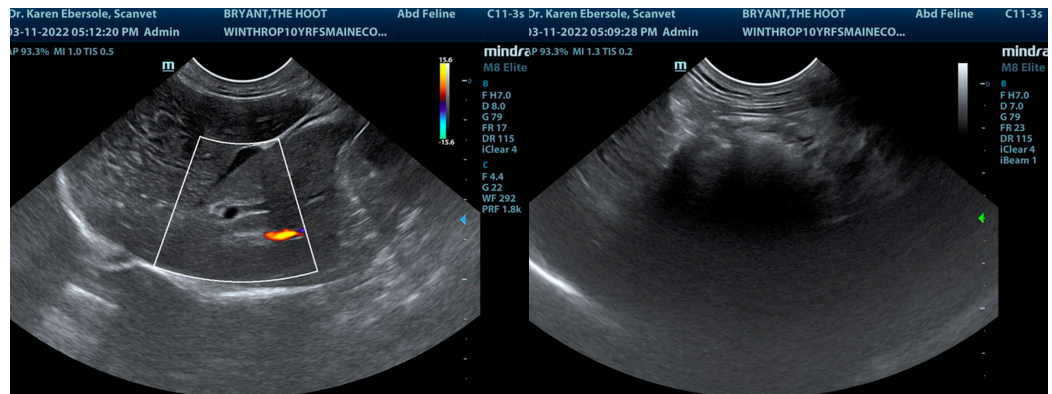

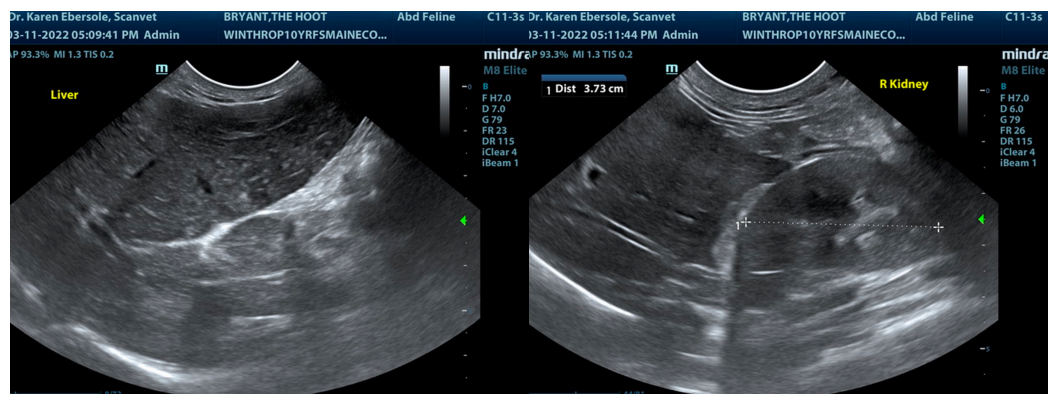

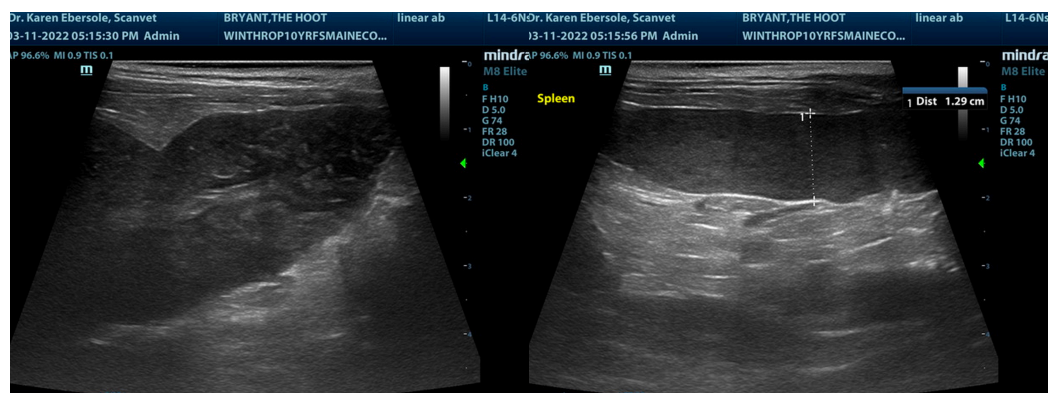

PATIENT

The Hoot Bryant

SPECIES

Feline

BREED

Maine Coon Cat

SEX

Spayed Female

AGE

10 Years

WEIGHT

10.4 Pounds

INTERPRETED BY

Eric Lindquist, DMV

DABVP, Cert. IVUSS

IMAGING PERFORMED BY

Dr. Ebersole

HOSPITAL NAME

Scanvet

REFERRING VET

Dr. Drummond

INVOICE

36117

DATE

3/11/22



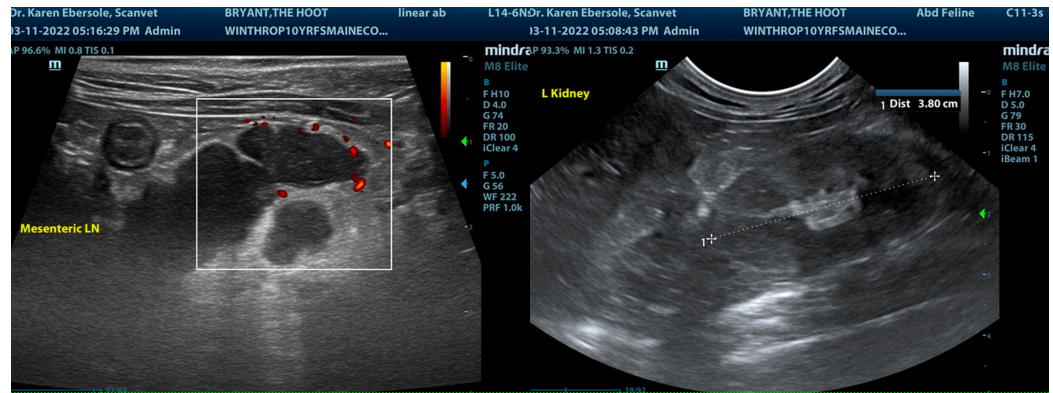

The information and recommendations provided are based on the images presented by the referring veterinarian/sonographer. No evaluation can be communicated regarding pathology that was not visible in the image/video clips provided.

Thank you for this referral. If the clinical or image interpretation does not parallel your findings or if I can be of any further assistance please contact me.

Eric Lindquist, DMV, DABVP, Cert. IVUSS, CEO of SonoPath.com

info@SonoPath.com