



PATIENT

Sissy Richardson

SPECIES

Canine

BREED

Chihuahua Mix

SEX

Spayed Female

AGE

5 Years 4 Months

WEIGHT

8.9 Lbs.

INTERPRETED BY

Eric Lindquist, DMV
DABVP, Cert. IVUSS

IMAGING PERFORMED BY

Sarah Green

HOSPITAL NAME

Healing Spirit Animal
Wellness

REFERRING VET

Sarah Green

INVOICE

14055

DATE

2/23/22

PRESENTING CLINICAL SIGNS

History: History of glaucoma and lens luxation, OD. Currently on Dorzolamide. IOP OD=13 mm OS=14 mmHg, Presented to due recent intermittent hyphema and rubbing the right eye.

Abnormal PE/Chem/CBC/UA Results: CBC - WNL, BP=161/98

LIMITED ULTRASONOGRAPHIC EXAMINATION

Assuming a single eye was imaged, 17 videos were submitted. Anterior chamber appeared unremarkable with anechoic fluid. The lens was thickened and irregular consistent with cataracts. Ciliary body was thickened. Posterior chamber presented echogenic debris and distorted seidal sign along the retina suggestive for retinal detachment. The optic nerve and post-global space appeared normal.

ULTRASONOGRAPHIC FINDINGS

- Chronic uveitis and retinal detachment with an opacified lens

INTERPRETATION OF THE FINDINGS & FURTHER RECOMMENDATIONS

No evidence of neoplasia.



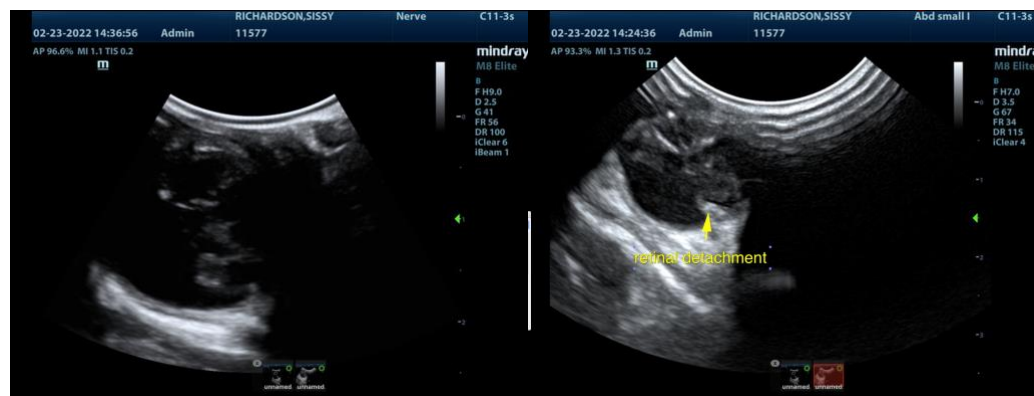

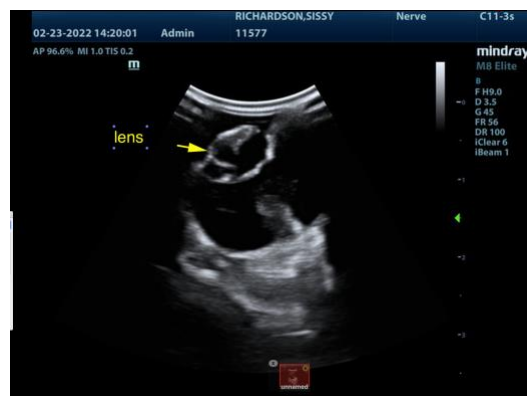

The information and recommendations provided are based on the images presented by the referring veterinarian. No evaluation can be communicated regarding pathology that was not



PATIENT

Sissy Richardson

visible in the image/video clips provided.

Thank you for this referral. If the clinical or image interpretation does not parallel your findings or if I can be of any further assistance please contact me.

SPECIES

Canine

Eric Lindquist, DMV, DABVP, Cert. IVUSS, CEO of SonoPath.com
info@SonoPath.com

BREED

Chihuahua Mix

SEX

Spayed Female

AGE

5 Years 4 Months

WEIGHT

8.9 Lbs.

INTERPRETED BY

Eric Lindquist, DMV
DABVP, Cert. IVUSS

**IMAGING
PERFORMED BY**

Sarah Green

HOSPITAL NAME

Healing Spirit Animal
Wellness

REFERRING VET

Sarah Green

INVOICE

14055

DATE

2/23/22