



**DATE PRESENTING CLINICAL SIGNS**

2/20/26 **Patient History:** Pregnancy check at 30 days.

**PATIENT Current Medications:** N/A.

Monet Reynolds **Labwork Results:** Labwork not attached.

**Date of Previous IntraPet Ultrasound:** 8/5/25. See attached.  
**Sedation:** Not required to complete full diagnostic ultrasound.

**SPECIES Stat Report:** Not requested.  
**Imaging Performed by:** Rachel Brillhart, RDMS.

Canine

**LIMITED ULTRASONOGRAPHIC EXAMINATION**

**BREED**

Bernese Mtn Dog

The uterus revealed at least 3-5 fetuses with anechoic amniotic fluid and normal gestational sacs. The length of the live fetuses appear to be up to 1.2 cm. Positive blood flow noted in all fetuses.

**SEX**

Intact Female

**ULTRASONOGRAPHIC FINDINGS**

- Positive pregnancy.

**AGE**

2/9/22

**INTERPRETATION OF THE FINDINGS & FURTHER RECOMMENDATIONS**

Approximately 3-5 fetuses. Age of gestation is approximately 21-25 days. No overt pathology.

**WEIGHT**

100 lbs

**INTERPRETED BY**

Eric Lindquist, DMV,  
DABVP, Cert. IVUSS

**HOSPITAL NAME**

Madonna Veterinary  
Clinic

**REFERRING VET**

Dr. Brockett

**INVOICE**

73134

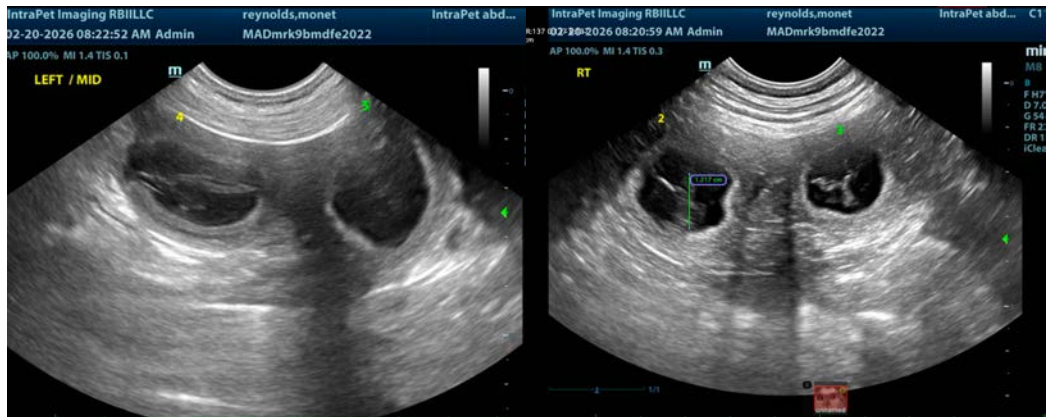

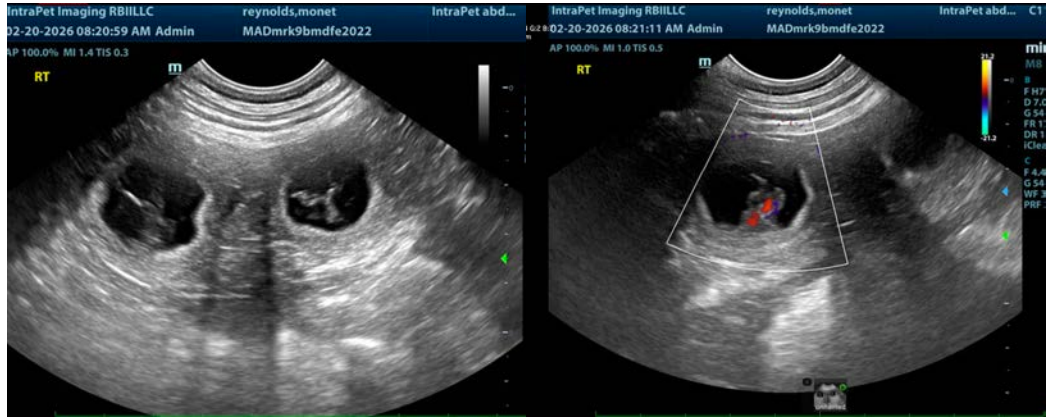

**The information and recommendations provided are based on the images presented by the referring veterinarian/sonographer. No evaluation can be communicated regarding pathology that was not visible in the image/video clips provided.**

Thank you for this referral. If the clinical or image interpretation does not parallel your findings or if I can be of any further assistance please contact me.

**Eric Lindquist, DMV, DABVP(CFM), Cert. IVUSS,**  
CEO, Owner, Founder -- SonoPath.com  
[info@SonoPath.com](mailto:info@SonoPath.com)