



**DATE PRESENTING CLINICAL SIGNS**

02/02/26 Patient History: Persistent pulmonary edema & two potential areas of lynch consolidation.

**PATIENT** Current Medications: None listed.

Labwork Results: Labwork not attached.

Tisha Bervichvsky Date of Previous IntraPet Ultrasound: No previous.

Sedation: Not required to complete full diagnostic ultrasound.

Stat Report: Not requested.

**SPECIES** Imaging Performed by: Stephanie Warga RDCS, RVT.

Feline

**LIMITED ULTRASONOGRAPHIC EXAMINATION**

**BREED**

An interstitial lung pattern was present. Multifocal minor B-lines were noted in this patient. No pleural effusion was present. A minor amount of excessive thoracic fat was present.

DSH

**SEX**

The heart presented with normal volumes and contractility. No evidence of cardiac disease was noted.

Neutered Male

**ULTRASONOGRAPHIC FINDINGS**

**AGE**

- Minor B-line/comet tail lung pattern.
- Thoracic fat.
- Normal cardiac structure and volume.

11/19/2018

**WEIGHT**

**INTERPRETATION OF THE FINDINGS & FURTHER RECOMMENDATIONS**

No evidence of significant disease.

**INTERPRETED BY**

Eric Lindquist, DMV,  
DABVP(CFM), Cert.  
IVUS

**HOSPITAL NAME**

Lakeview Animal  
Hospital

**REFERRING VET**

Dr. De Cordon

**INVOICE**

13548





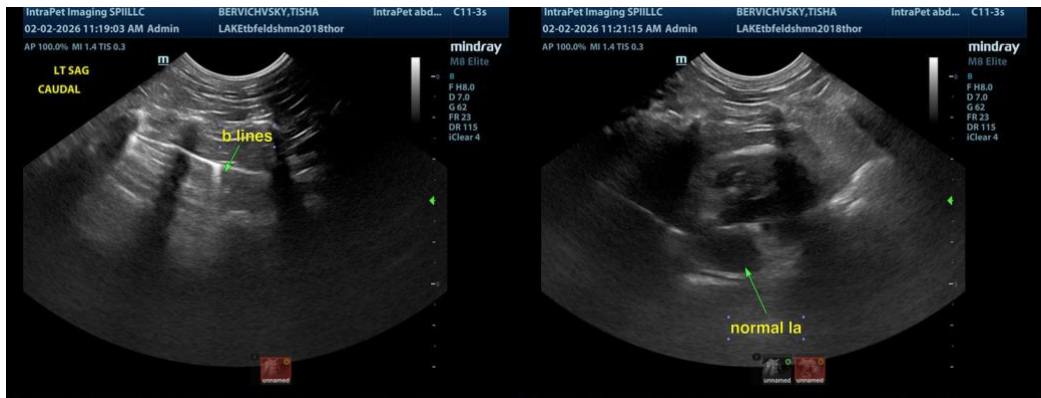

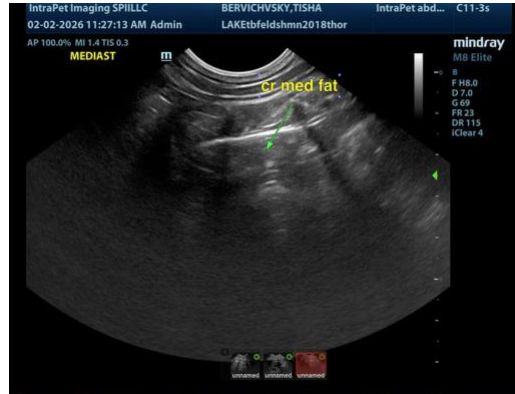

The information and recommendations provided are based on the images presented by the referring veterinarian/sonographer. No evaluation can be communicated regarding pathology that was not visible in the image/video clips provided.

Thank you for this referral. If the clinical or image interpretation does not parallel your findings or if I can be of any further assistance, please contact me.

Eric Lindquist, DMV, DABVP(CFM), Cert. IVUSS,

CEO, Owner, Founder -- SonoPath.com

[info@SonoPath.com](mailto:info@SonoPath.com)