



PATIENT

Draven Hagen

SPECIES

Feline

BREED

Domestic Shorthair

SEX

Neutered male

AGE

13 years

WEIGHT

17 lbs

INTERPRETED BY

Eric Lindquist, DMV
DABVP, Cert. IVUSS

IMAGING PERFORMED BY

Sam Doverspike

HOSPITAL NAME

Franklin Animal Clinic

REFERRING VET

Dr. Sam Doverspike

INVOICE

71559

DATE

2/12/26

PRESENTING CLINICAL SIGNS

- Progressive abdominal distension over 3 weeks.
- Cat seems to act normal w/ no history of respiratory distress.
- 1400ml's of straw colored fluid removed via abdominocentesis Labs were WNL today Fluid cytology done by rDVM showed modified transudate.

ULTRASONOGRAPHIC EXAMINATION OF THE ABDOMEN

Urinary System

A caudal abdominal mass, likely deriving from the bladder, yet lack of recognition of normal structure is noted. Secondary ureteral obstruction was noted. The left ureter was dilated and obstructed by the 2.0 cm mineralizing mass.

The **kidneys** revealed normal size and structure, corticomedullary definition and ratio for this age. The cortices presented largely uniform texture with normal echogenic relationship to liver and spleen. Medullary structure differed distinctly from the cortex and no evidence of pelvic dilation was present. The capsules were acceptably uniform without significant irregularities. The left kidney revealed a 3.27 cm length with hydronephrosis of 2.0 cm.

Adrenal Glands

Both **adrenal glands** were visualized and recognized as having normal shape, size, position and echogenicity for this breed. The phrenic vasculature, glandular echogenicity and detail were unremarkable. Capsule, cortex, and medullary definition were normal for this age patient.

Spleen

The **spleen** in this patient was mildly enlarged with uniform parenchyma and was folded upon itself. This is a positional variant and is not pathological. There was no evidence of significant disease.

Liver

The **liver** was largely normal with a slight, heterogenous to isoechoic nodular change. There was no evidence of passive congestion. The gallbladder presented acceptably thin walls with primarily anechoic content. The cystic and common bile ducts were normal. No pathological hepatic lymphadenopathy was evident.

Gastrointestinal

Examination of the **gastrointestinal tract** revealed a stomach and intestine free of stasis, of normal wall thickness, acceptable curvilinear mural detail, and peristaltic activity. Small and large intestine



PATIENT

Draven Hagen

SPECIES

Feline

BREED

Domestic Shorthair

SEX

Neutered male

AGE

13 years

WEIGHT

17 lbs

INTERPRETED BY

Eric Lindquist, DMV
DABVP, Cert. IVUSS

IMAGING PERFORMED BY

Sam Doverspike

HOSPITAL NAME

Franklin Animal Clinic

REFERRING VET

Dr. Sam Doverspike

INVOICE

71559

DATE

2/12/26

demonstrated normal luminal chyme and stool consistency respectively. No obstructive or overt infiltrative disease was noted. No associated abnormal lymphatic activity was noted.

Pancreas

The **pancreas** revealed a mixed mass with surrounding free fluid. Nodular omental changes were noted around the pancreas with coalescing omentum enveloping the upper GI tract and pancreas. The nodular changes around the pancreas comprised a mass of 5+ cm and a mix of neoplastic proliferation and coalesced omentum.

Free Abdomen

A large amount of echogenic ascites was noted in the abdomen.

ULTRASONOGRAPHIC FINDINGS

Caudal abdominal mass, likely bladder, yet lack of recognition of normal structure is noted. Secondary ureteral obstruction. The mass may be obstructing the ureter extrinsically or intrinsically deriving from the ureter itself.

Nodular hepatic changes, potentially involved in a neoplastic process.

Ascites, secondary to lymphatic obstruction and neoplastic infiltrates.

Volume contracted spleen.

INTERPRETATION OF THE FINDINGS & FURTHER RECOMMENDATIONS

The prognosis is poor. Humane euthanasia should be considered in this patient. Cytospin of the ascites with immediate slide preparation may provide further definition as to likely carcinomatosis.





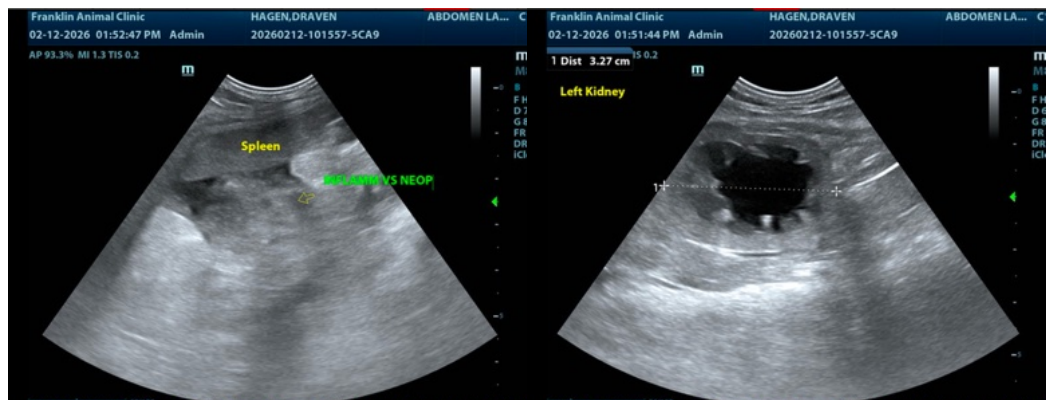

PATIENT

Draven Hagen

SPECIES

Feline

BREED

Domestic Shorthair

SEX

Neutered male

AGE

13 years

WEIGHT

17 lbs

INTERPRETED BY

Eric Lindquist, DMV
DABVP, Cert. IVUSS

IMAGING PERFORMED BY

Sam Doverspike

HOSPITAL NAME

Franklin Animal Clinic

REFERRING VET

Dr. Sam Doverspike

INVOICE

71559

DATE

2/12/26





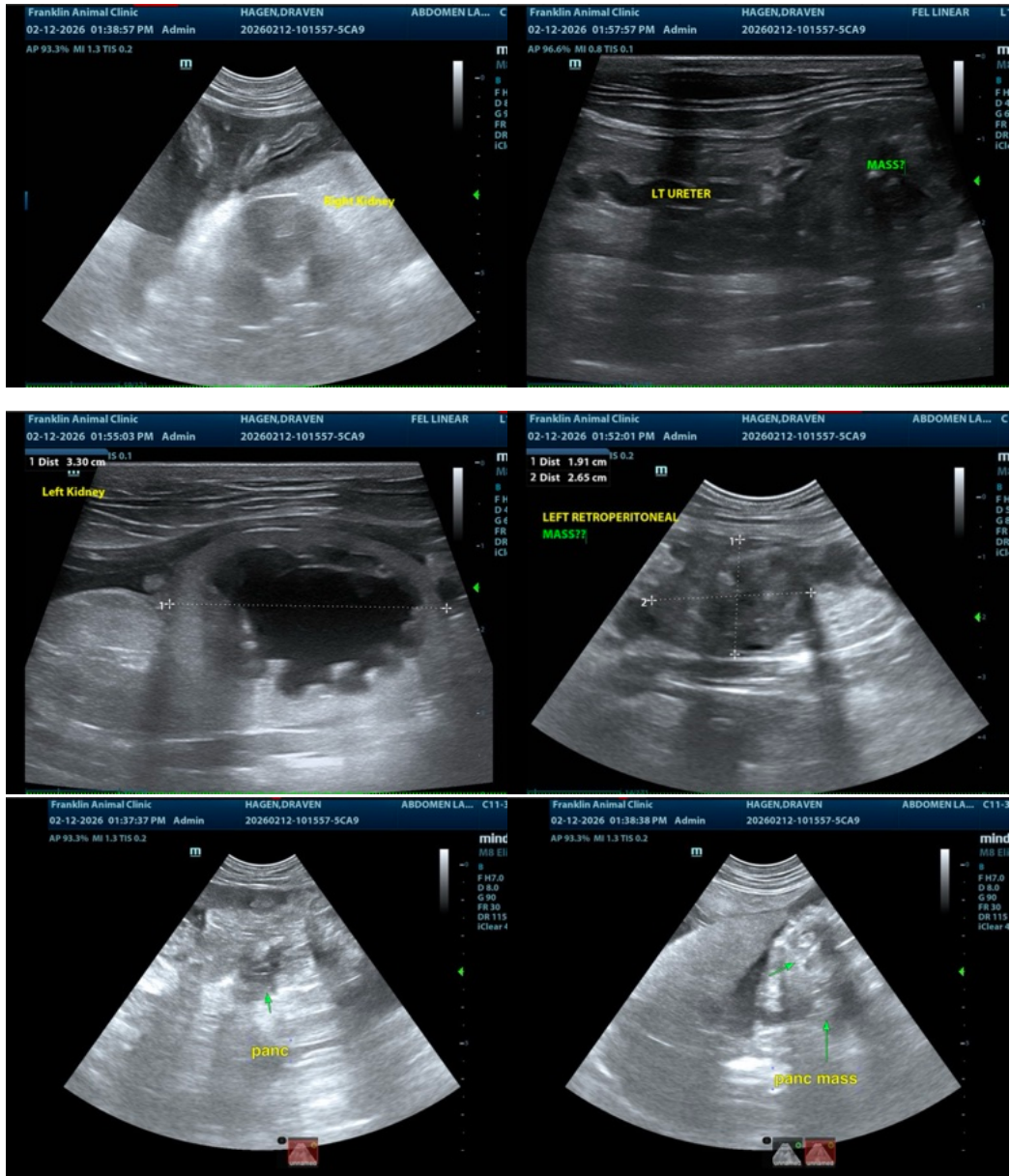

PATIENT

Draven Hagen

SPECIES

Feline

BREED

Domestic Shorthair

SEX

Neutered male

AGE

13 years

WEIGHT

17 lbs

INTERPRETED BY

Eric Lindquist, DMV
DABVP, Cert. IVUSS

IMAGING PERFORMED BY

Sam Doverspike

HOSPITAL NAME

Franklin Animal Clinic

REFERRING VET

Dr. Sam Doverspike

INVOICE

71559

DATE

2/12/26



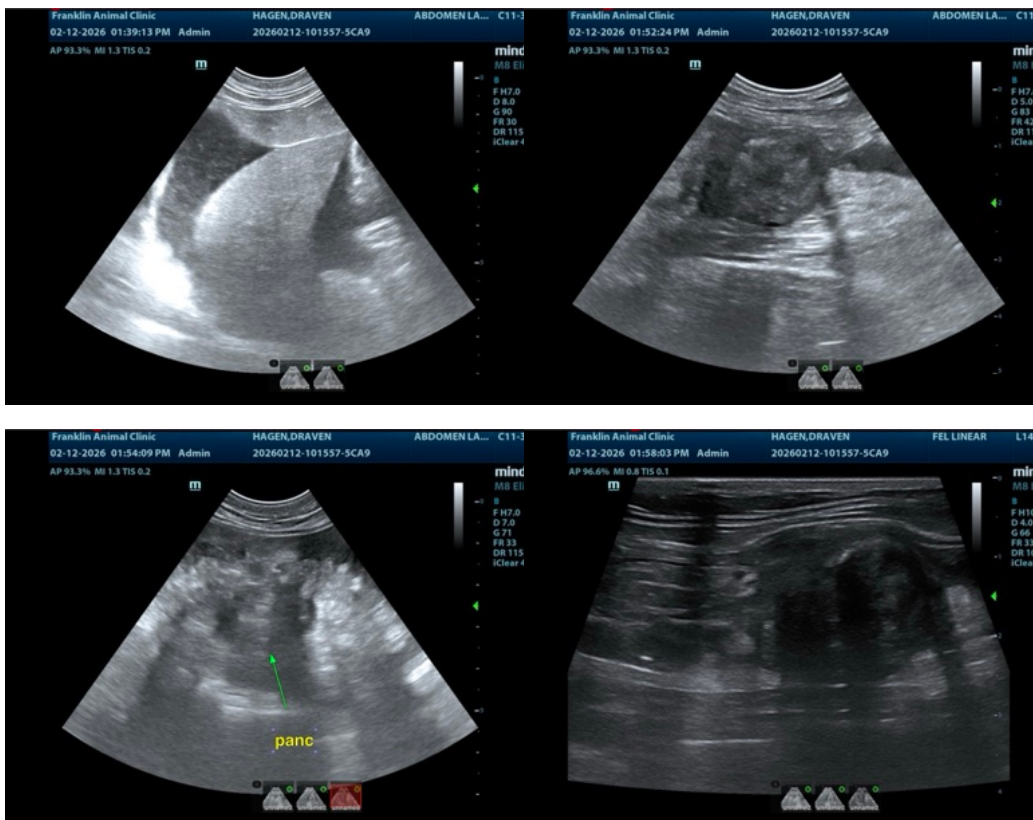

The information and recommendations provided are based on the images presented by the referring veterinarian/sonographer. No evaluation can be communicated regarding pathology that was not visible in the image/video clips provided.

Thank you for this referral. If the clinical or image interpretation does not parallel your findings or if I can be of any further assistance please contact me.

Eric Lindquist, DMV, DABVP (CFM), Cert. IVUSS, CEO of SonoPath.com

info@SonoPath.com