



PATIENT

D'Artagnan Daguin

SPECIES

Feline

BREED

Domestic Shorthair

SEX

Neutered male

AGE

18 years

WEIGHT

11.6 lbs

INTERPRETED BY

Eric Lindquist, DMV
DABVP, Cert. IVUSS

IMAGING PERFORMED BY

Dr. Striegel

HOSPITAL NAME

Veterinary Center of
Hardyston

REFERRING VET

Dr. Striegel

INVOICE

69392

DATE

12/8/25

PRESENTING CLINICAL SIGNS

History: presented today for swollen abdomen, radiographs showed ascites, drained 720mL off abdomen prior to u/s HR 220 no murmur auscultated RR 36 normal effort
Abnormal PE/Chem/CBC/UA Results: BW and fluid analysis pending from today

ULTRASONOGRAPHIC EXAMINATION OF THE ABDOMEN

Urinary System

The **urinary bladder**, trigone, and pelvic urethra presented normal thicknesses and normal tone. The ureters were not visible which is normal. No uroliths or sediment were visualized and anechoic urine was present. No evidence of inflammatory or neoplastic changes was noted. Ureteral papillae were normal.

The **kidneys** presented a relatively uniform cortical hyperechogenicity when compared to the renal medulla, spleen and liver. No overt masses were noted. Corticomedullary definition was nebulous and the ratio favored the cortex slightly. The ureters were not visible and assumed to be normal. These changes are most consistent with chronic interstitial nephritis yet infiltrative disease could not be entirely ruled out without biopsy though neoplasia is not suspected. Hyperechoic medullary rim sign was noted. The left kidney measured 4.0 cm.

Adrenal Glands

The **adrenal glands** were not visualized.

Spleen

The **spleen** was nodular and irregular. This measured up to 1.5 cm.

Liver

The **liver** revealed multiple liver masses and measured up to 3.0 cm. Vascular and biliary tracts were of normal volume with no evidence of congestion. The gallbladder and common bile duct were unremarkable.

Gastrointestinal

Examination of the **gastrointestinal tract** revealed a stomach and intestine free of stasis, of normal wall thickness, acceptable curvilinear mural detail, and peristaltic activity. Small and large intestine demonstrated normal luminal chyme and stool consistency respectively. No obstructive or overt infiltrative disease was noted. No associated abnormal lymphatic activity was noted.



PATIENT

Pancreas

D'Artagnan Daguin

Multiple, disruptive nodular changes were noted throughout the **pancreas**.

SPECIES

Feline

Free Abdomen

BREED

Domestic Shorthair

Echogenic free fluid was noted in the abdomen.

SEX

Neutered male

Nodular, coalescing omentum was noted throughout the mid cranial abdomen. The nodular omentum coalesced around the upper gastrointestinal tract and pancreas with multiple disruptive nodular changes throughout the pancreas.

AGE

18 years

ULTRASONOGRAPHIC FINDINGS

Sarcomatosis, carcinomatosis type presentation involving the spleen, liver, pancreas, omentum with secondary free fluid.

WEIGHT

11.6 lbs

INTERPRETATION OF THE FINDINGS & FURTHER RECOMMENDATIONS

INTERPRETED BY

Eric Lindquist, DMV
DABVP, Cert. IVUSS

Hospice management is recommended in this patient. Prognosis is poor.

IMAGING PERFORMED BY

Dr. Striegel

HOSPITAL NAME

Veterinary Center of
Hardyston

REFERRING VET

Dr. Striegel

INVOICE

69392

DATE

12/8/25





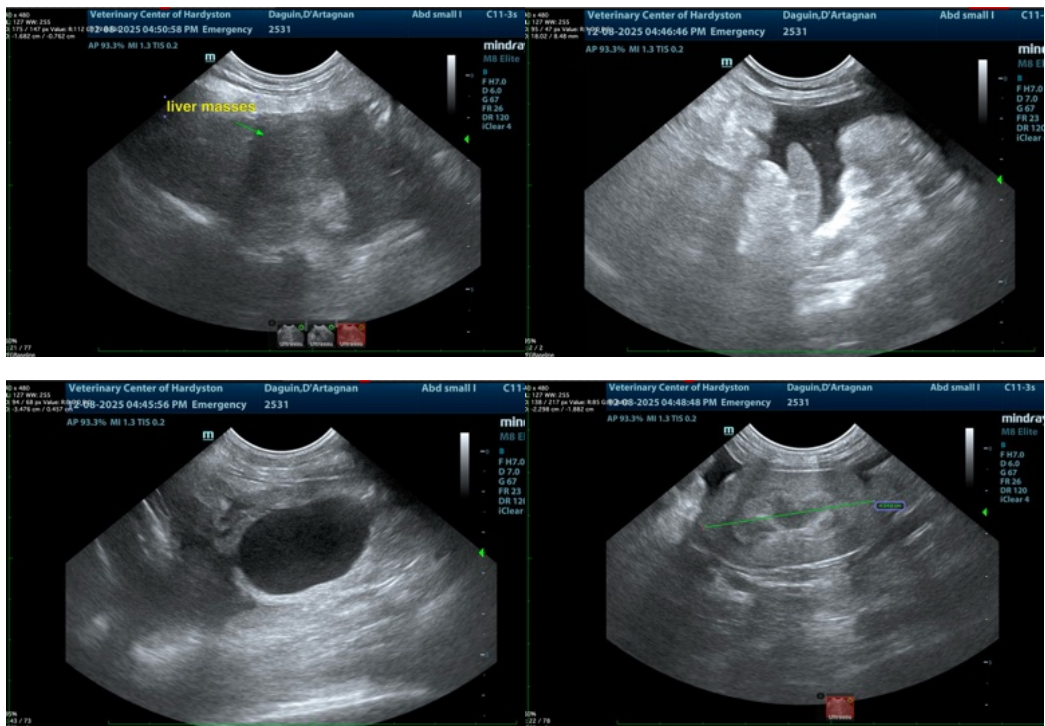

PATIENT

D'Artagnan Daguin

SPECIES

Feline

BREED

Domestic Shorthair

SEX

Neutered male

AGE

18 years

WEIGHT

11.6 lbs

INTERPRETED BY

Eric Lindquist, DMV
DABVP, Cert. IVUSS

IMAGING PERFORMED BY

Dr. Striegel

HOSPITAL NAME

Veterinary Center of
Hardyston

REFERRING VET

Dr. Striegel

INVOICE

69392

DATE

12/8/25



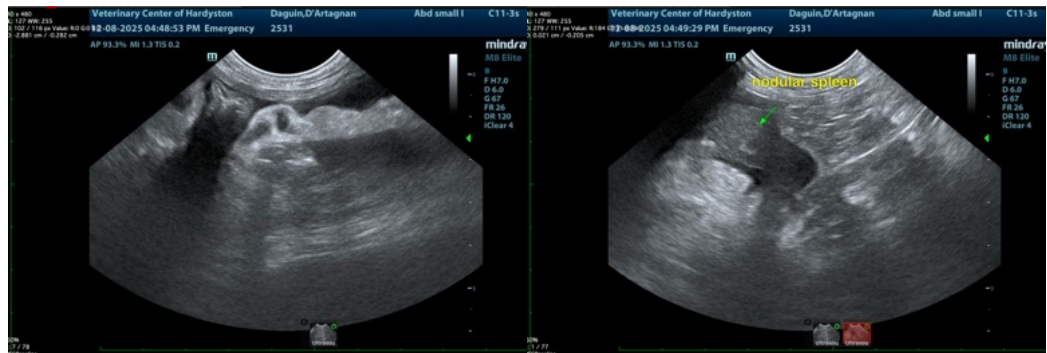

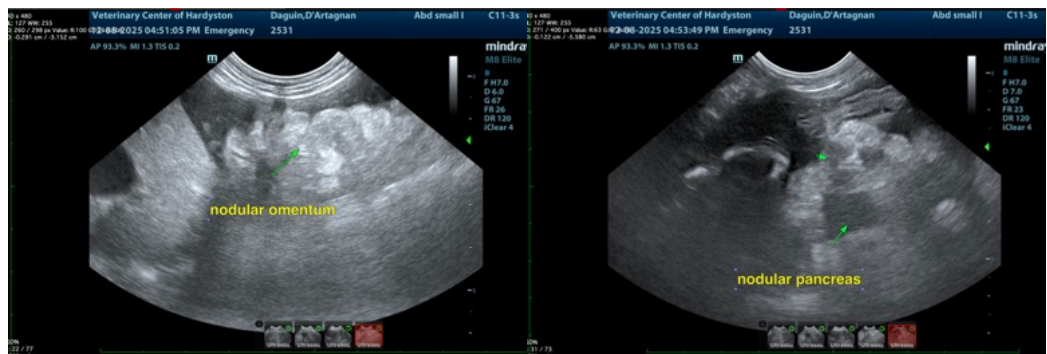

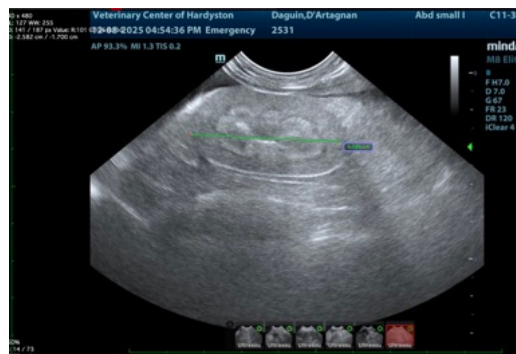

The information and recommendations provided are based on the images presented by the referring veterinarian/sonographer. No evaluation can be communicated regarding pathology that was not visible in the image/video clips provided.

Thank you for this referral. If the clinical or image interpretation does not parallel your findings or if I can be of any further assistance please contact me.

Eric Lindquist, DMV, DABVP (CFM), Cert. IVUSS, CEO of SonoPath.com

info@SonoPath.com