



**PATIENT**

Tootsie Rodriguez

**PRESENTING CLINICAL SIGNS**

History: re check pre u/s on 12/3 showed shadowing pyloric echo- subjectively non obstructive doing well in hosp

**SPECIES**

Feline

**LIMITED ULTRASONOGRAPHIC EXAMINATION OF THE GASTROINTESTINAL TRACT**

The pylorus in this patient revealed a persistent shadowing (7.0 mm) pyloric structure. No stasis was present. The small intestine and colon were unremarkable. Endoscopy could be considered.

**BREED**

DSH

**ULTRASONOGRAPHIC FINDINGS**

- Persistent pyloric structure

**SEX**

Neutered Male

**INTERPRETATION OF THE FINDINGS & FURTHER RECOMMENDATIONS**

Endoscopy or gastrotomy is indicated, presuming the patient did not have any oral medications or food prior to the sonogram.

**AGE**

9 Months

**WEIGHT**

7.9



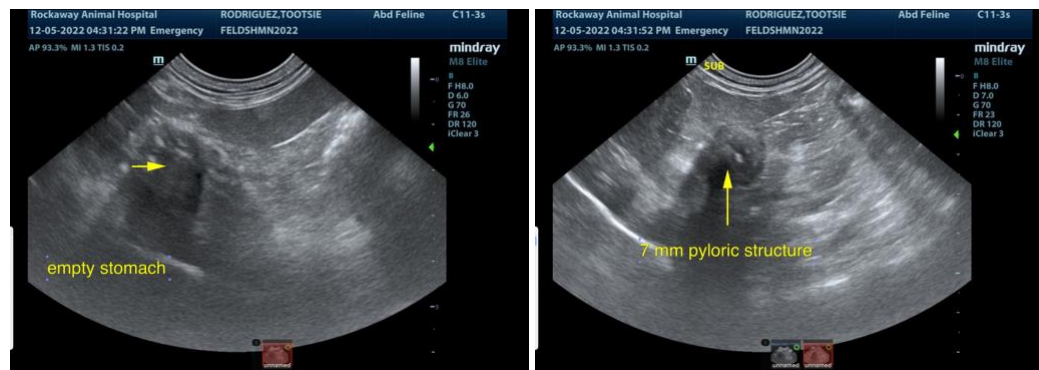

**INTERPRETED BY**

Eric Lindquist, DMV  
DABVP, Cert. IVUSS

**IMAGING PERFORMED BY**

Jenn

**HOSPITAL NAME**

Rockway AH

**The information and recommendations provided are based on the images presented by the referring veterinarian. No evaluation can be communicated regarding pathology that was not visible in the image/video clips provided.**

**REFERRING VET**

Dr. Maniar

Thank you for this referral. If the clinical or image interpretation does not parallel your findings or if I can be of any further assistance please contact me.

**INVOICE**

18991

**Eric Lindquist**, DMV, DABVP, Cert. IVUSS, CEO of SonoPath.com  
info@SonoPath.com

**DATE**

12/5/22