



PATIENT

Derrah Kupczyk

SPECIES

Canine

BREED

Pit Bull

SEX

Spayed Female

AGE

2 Years

WEIGHT

56.4 Pounds

INTERPRETED BY

Eric Lindquist, DMV
DABVP, Cert. IVUSS

IMAGING PERFORMED BY

Dr. Adrienne Waffle

HOSPITAL NAME

Torch Lake VC

REFERRING VET

Dr. Adrienne Waffle

INVOICE

33805

DATE

12/29/21

PRESENTING CLINICAL SIGNS

Was chewing on colored pencil 2 days ago. Owner noticed R cervical swelling that Derrah was painful to the touch. She has not been wanting to eat well since
Abnormal PE/Chem/CBC/UA Results: Cervical rads - no evidence of tracheal FB; No evidence of SQ emphysema Soft tissue swelling at R cervical region just caudal to angle of jaw

LIMITED ULTRASONOGRAPHIC EXAMINATION

Submandibular lymph nodes in this patient were enlarged. The right submandibular lymph node measured approximately 3.0 cm x 2.0 cm with other smaller enlarged nodes. Regional cellulitis pattern noted throughout a 5-7 cm region. No overt foreign body noted. However, this could not be ruled out.

ULTRASONOGRAPHIC FINDINGS

- Cellulitis/lymphadenitis pattern

INTERPRETATION OF THE FINDINGS & FURTHER RECOMMENDATIONS

No obvious penetrating foreign body, yet could not be ruled out. Mild potential for underlying neoplasia. Ultrasound guided FNA of the lymph node with cytology and culture indicated. Full sedation with oral and pharyngeal examination recommended for any evidence of penetrating wound.

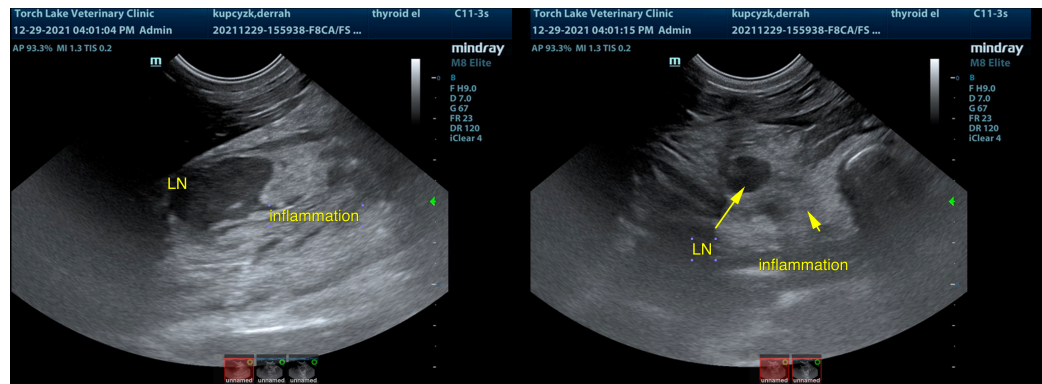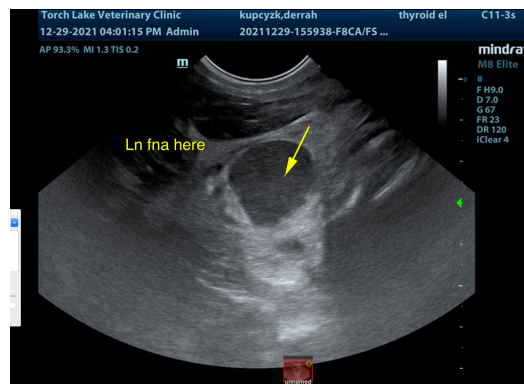



PATIENT

Derrah Kupczyk

The information and recommendations provided are based on the images presented by the referring veterinarian. No evaluation can be communicated regarding pathology that was not visible in the image/video clips provided.

SPECIES

Canine

Thank you for this referral. If the clinical or image interpretation does not parallel your findings or if I can be of any further assistance please contact me.

BREED

Pit Bull

Eric Lindquist, DMV, DABVP, Cert. IVUSS, CEO of SonoPath.com
info@SonoPath.com

SEX

Spayed Female

AGE

2 Years

WEIGHT

56.4 Pounds

INTERPRETED BY

Eric Lindquist, DMV
DABVP, Cert. IVUSS

**IMAGING
PERFORMED BY**

Dr. Adrienne Waffle

HOSPITAL NAME

Torch Lake VC

REFERRING VET

Dr. Adrienne Waffle

INVOICE

33805

DATE

12/29/21