

PATIENT

Baxter Farmer

SPECIES

Canine

BREED

Labradoodle

SEX

Neutered Male

AGE

5 Years

WEIGHT

33 kg

INTERPRETED BY

Eric Lindquist, DMV
DABVP, Cert. IVUSS

IMAGING PERFORMED BY

Dr. Belan

HOSPITAL NAME

McKnight 24-Hour

REFERRING VET

Dr. Gruffydd

INVOICE

13167

DATE

12/27/21

PRESENTING CLINICAL SIGNS

History: Diarrhea and vomiting history of indiscriminate eating. Ab X-rays non diagnostic possible gastric FB

ULTRASONOGRAPHIC EXAMINATION OF THE ABDOMEN

Urinary System

The **urinary bladder**, trigone, and pelvic urethra presented normal thicknesses and normal tone. The ureters were not visible which is normal. No uroliths or sediment were visualized and anechoic urine was present. No evidence of inflammatory or neoplastic changes were noted. Ureteral papillae were normal. The pelvic urethra was imaged 2.0 cm beyond the cystourethral junction.

The residual **prostate** measured 1.2 cm.

The **kidneys** revealed normal size and structure, corticomedullary definition and ratio for this age. The cortices presented largely uniform texture with normal echogenic relationship to liver and spleen. Medullary structure differed distinctly from the cortex and no evidence of pelvic dilation was present. The capsules were acceptably uniform without significant irregularities. The right kidney measured 6.61 cm. The left kidney measured 7.22 cm.

Adrenal Glands

Both **adrenal glands** were visualized and recognized as having normal shape, size, position and echogenicity for this breed. The phrenic vasculature, glandular echogenicity and detail were unremarkable. Capsule, cortex, and medullary definition were normal for this age patient. The right adrenal gland measured 1.41 cm. The left adrenal gland measured 0.6 cm at the cranial pole and 0.76 cm at the caudal pole.

Spleen

The **spleen** presented a smooth homogeneous parenchyma hyperechoic to liver and renal cortical parenchyma. The capsule was smooth without noticeable expansion or deviation from within the spleen or adjacent pathology. The splenic vasculature demonstrated normal volume without signs of congestion or thrombosis. No sonographic evidence of acute or chronic inflammatory, neoplastic, or infarctual changes were noted.

Liver

The **liver** was uniform. The **gallbladder** was overdistended. A minor excessive amount of adhered debris was present.

Gastrointestinal

Minor excessive **GI** gas was noted. The small intestine was unremarkable and curvilinear patterns were maintained. Soft stool was noted in the colon.

Pancreas

The right limb of the **pancreas** revealed heterogeneous parenchymal changes with ill-defined surrounding fat.

Free Abdomen



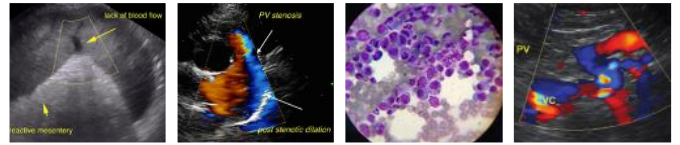

PATIENT

Baxter Farmer

The mesenteric **lymph nodes** (an example measured 0.73 cm in width) presented normal length to width ratio with slight, swollen contour. There was no loss of parenchymal detail. This is most consistent with reactive lymphadenitis or lymphatic hyperplasia.

SPECIES

Canine

ULTRASONOGRAPHIC FINDINGS

- Pancreatitis/gastroenteritis pattern
- Minor excessive gallbladder debris
- Reactive mesenteric lymph nodes

BREED

Labradoodle

INTERPRETATION OF THE FINDINGS & FURTHER RECOMMENDATIONS

Supportive care for GI upset should prove effective. Ursodiol therapy recommended as a preventative regarding the gallbladder presentation. Dietary indiscretion, food intolerance, structurally insignificant inflammatory bowel or occult parasitism and occult Addison's are all potentials.

SEX

Neutered Male

AGE

5 Years

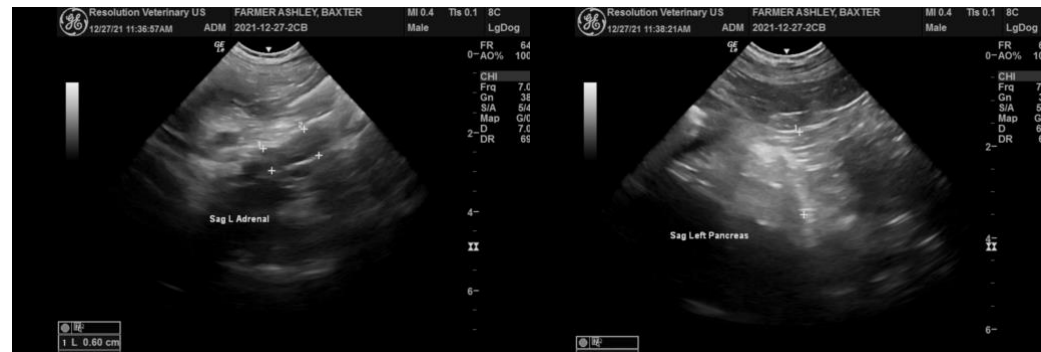

WEIGHT

33 kg

INTERPRETED BY

Eric Lindquist, DMV
DABVP, Cert. IVUSS

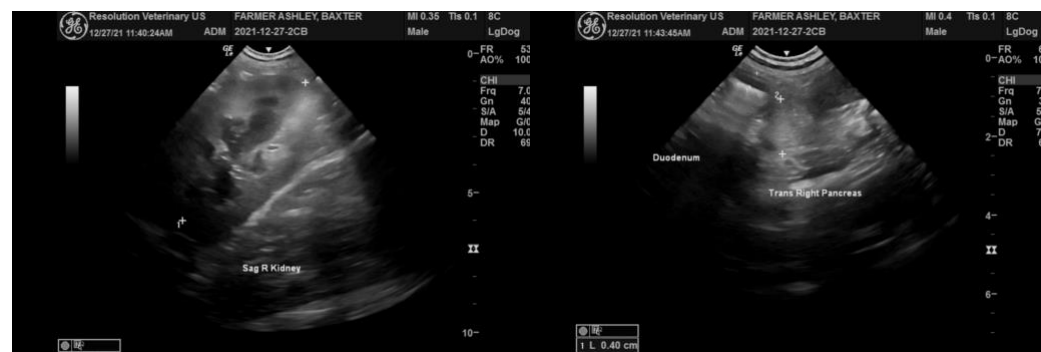

IMAGING PERFORMED BY

Dr. Belan

HOSPITAL NAME

McKnight 24-Hour



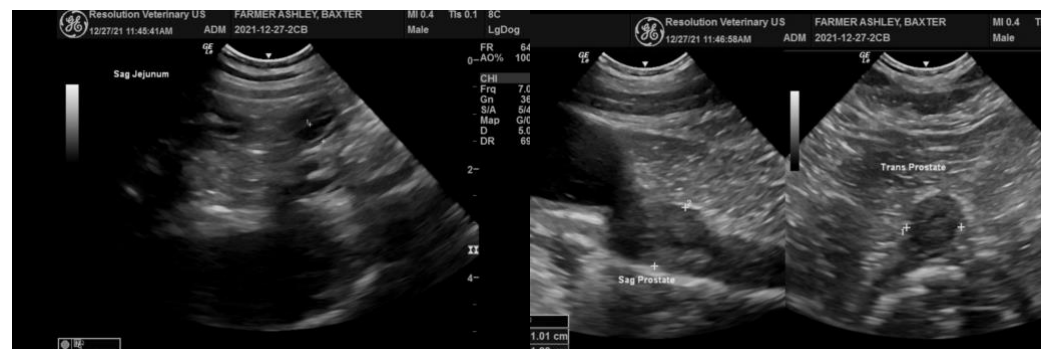

REFERRING VET

Dr. Gruffydd

INVOICE

13167

DATE

12/27/21



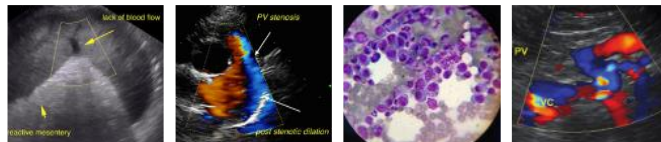

PATIENT

Baxter Farmer

SPECIES

Canine

BREED

Labradoodle

SEX

Neutered Male

AGE

5 Years

WEIGHT

33 kg

INTERPRETED BY

Eric Lindquist, DMV
DABVP, Cert. IVUSS

IMAGING PERFORMED BY

Dr. Belan

HOSPITAL NAME

McKnight 24-Hour

REFERRING VET

Dr. Gruffydd

INVOICE

13167

DATE

12/27/21



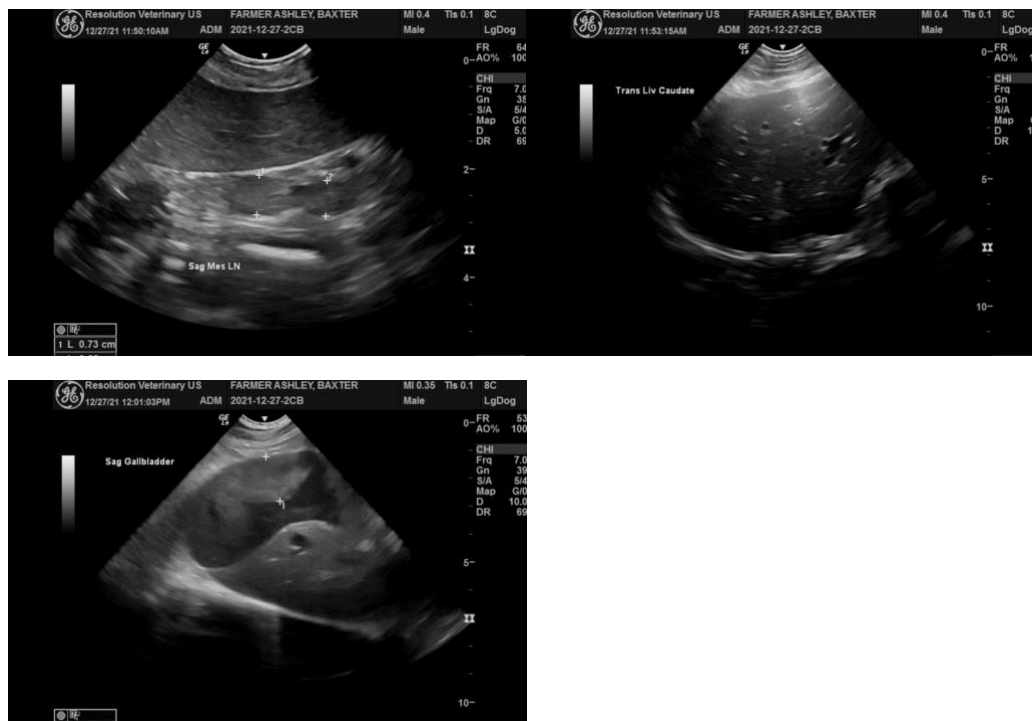

The information and recommendations provided are based on the images presented by the referring veterinarian. No evaluation can be communicated regarding pathology that was not visible in the image/video clips provided.

Thank you for this referral. If the clinical or image interpretation does not parallel your findings or if I can be of any further assistance please contact me.

Eric Lindquist, DMV, DABVP, Cert. IVUSS, CEO of SonoPath.com
info@SonoPath.com