



PATIENT

Zulu Towne

PRESENTING CLINICAL SIGNS

Seems off per O after asking. Came in for check growths- tiny round cell present on caudal L hock. Pre-op BW for removal - LE elevated. On Cefpodoxime.

SPECIES

Canine

Abnormal PE/Chem/CBC/UA Results: T-4: 4.0 (on levothyroxine) ALT, 312, AST 76, ALP 381, GGT 18, Bili 0.3, Cholest. 707

ULTRASONOGRAPHIC EXAMINATION OF THE ABDOMEN

BREED

Pit Bull

Urinary System

The **urinary bladder**, trigone, and pelvic urethra presented normal thicknesses and normal tone. The ureters were not visible which is normal. No uroliths or sediment were visualized and anechoic urine was present. No evidence of inflammatory or neoplastic changes were noted. Ureteral papillae were normal. The pelvic urethra was imaged 3.0 cm beyond the cystourethral junction.

SEX

Spayed Female

The **kidneys** presented relatively normal size. Mild irregular contour. Cortical remodeling noted. Assessment for inflammatory sediment indicated. The left kidney measured 6.91 cm. The right kidney measured 6.5 cm.

AGE

8 Years

Adrenal Glands

Both **adrenal glands** were visualized and recognized as having normal shape, size, position and echogenicity for this breed. The phrenic vasculature, glandular echogenicity and detail were unremarkable. Capsule, cortex, and medullary definition were normal for this age patient. The right adrenal gland measured 2.82 cm x 1.46 cm at the cranial pole and 0.63 cm at the caudal pole.

WEIGHT

67 Pounds

Spleen

The **spleen** presented a smooth homogeneous parenchyma hyperechoic to liver and renal cortical parenchyma. The capsule was smooth without noticeable expansion or deviation from within the spleen or adjacent pathology. The splenic vasculature demonstrated normal volume without signs of congestion or thrombosis. No sonographic evidence of acute or chronic inflammatory, neoplastic, or infarctual changes were noted.

INTERPRETED BY

Eric Lindquist, DMV

DABVP, Cert. IVUSS

Liver

The **liver** presented coarse architecture and relatively normal size. Mild increased portal markings. The gallbladder was unremarkable.

IMAGING PERFORMED BY

Dr. Karen Ebersole

HOSPITAL NAME

Scanvet

Gastrointestinal

Examination of the **gastrointestinal tract** revealed a stomach and intestine free of stasis, of normal wall thickness, acceptable curvilinear mural detail, and peristaltic activity. Minor excessive gas noted in the stomach. Small and large intestine demonstrated normal luminal chyme and stool consistency respectively. No obstructive or overt infiltrative disease was noted. No associated abnormal lymphatic activity was noted.

REFERRING VET

Dr. Golden

INVOICE

43725

Pancreas

The base and limbs of the **pancreas** were observed to be largely isoechoic to surrounding omental fat. Pancreatic duct and capsular contour were acceptably normal and parenchyma respected normal curvilinear patterns. No overt evidence of active inflammatory or neoplastic disease was noted.

DATE

12/23/22



PATIENT

Zulu Towne

ULTRASONOGRAPHIC FINDINGS

- Mild to moderate hepatic remodeling
- Mild irregular kidneys with cortical remodeling

SPECIES

Canine

INTERPRETATION OF THE FINDINGS & FURTHER RECOMMENDATIONS

Bile acid profile warranted. FNA or core liver biopsy indicated. No evidence of neoplasia. The abdominal findings may be completely incidental and not related to the general status of the patient. Other causes of clinical signs such as CNS or thoracic disease, or orthopedic pain should be considered.

BREED

Pit Bull

SEX

Spayed Female

AGE

8 Years

WEIGHT

67 Pounds

INTERPRETED BY

Eric Lindquist, DMV
DABVP, Cert. IVUSS

IMAGING PERFORMED BY

Dr. Karen Ebersole

HOSPITAL NAME

Scanvet

REFERRING VET

Dr. Golden

INVOICE

43725

DATE

12/23/22





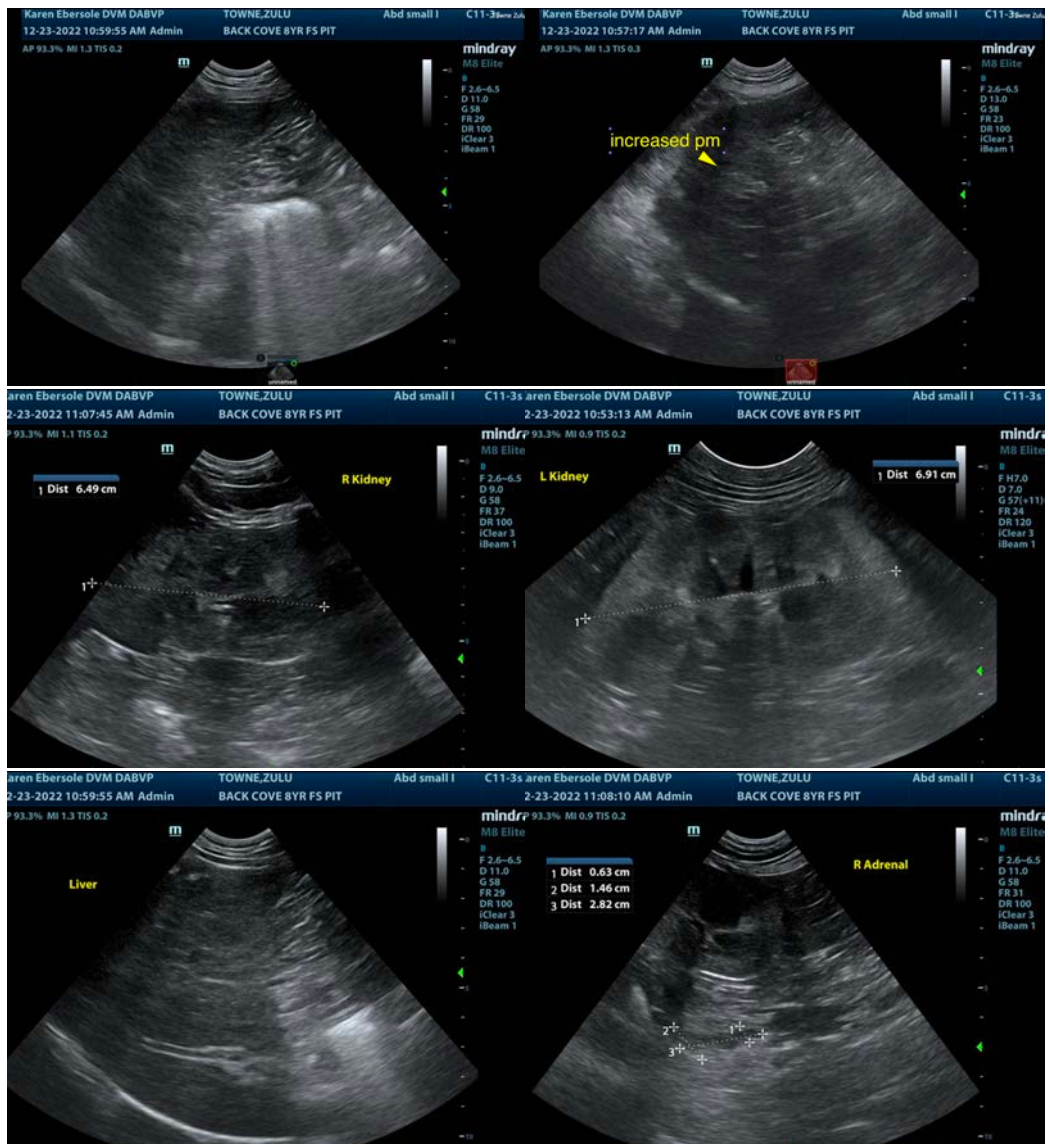

PATIENT

Zulu Towne

SPECIES

Canine

BREED

Pit Bull

SEX

Spayed Female

AGE

8 Years

WEIGHT

67 Pounds

INTERPRETED BY

Eric Lindquist, DMV

DABVP, Cert. IVUSS

IMAGING PERFORMED BY

Dr. Karen Ebersole

HOSPITAL NAME

Scanvet

REFERRING VET

Dr. Golden

INVOICE

43725

DATE

12/23/22



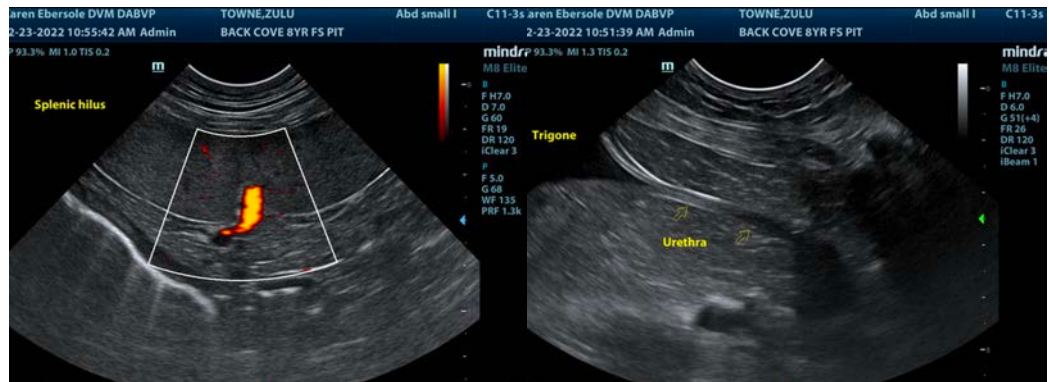

The information and recommendations provided are based on the images presented by the referring veterinarian/sonographer. No evaluation can be communicated regarding pathology that was not visible in the image/video clips provided.

Thank you for this referral. If the clinical or image interpretation does not parallel your findings or if I can be of any further assistance please contact me.

Eric Lindquist, DMV, DABVP, Cert. IVUSS, CEO of SonoPath.com

info@SonoPath.com