



**PATIENT**

Bella Loiacano

**PRESENTING CLINICAL SIGNS**

re check u/s down yesterday showed linear shadowing material with retention of ingesta

**SPECIES**

Canine

**LIMITED ULTRASONOGRAPHIC RECHECK EXAM**

The stomach was empty. The gastric material noted on the prior sonogram has resolved. No evidence of residual material. The small intestine was empty as well. The colon presented normal stool.

**BREED**

Pit X

**SEX**

Spayed Female

**AGE**

3 Years

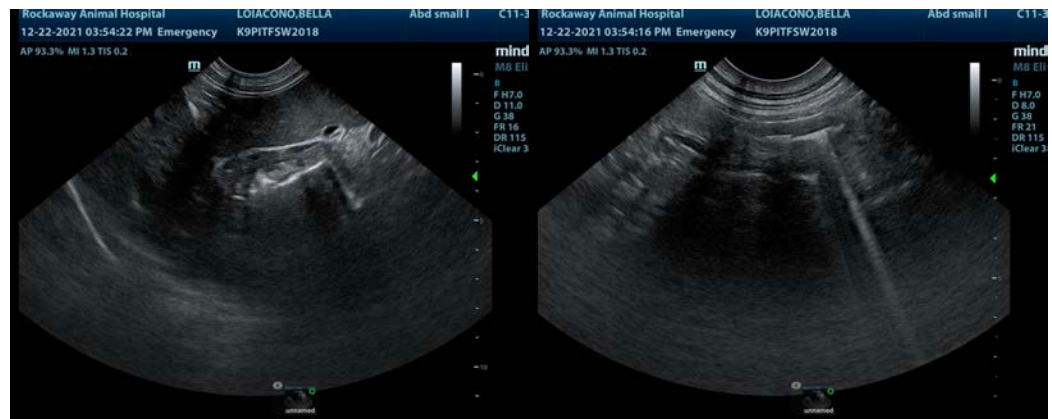

**WEIGHT**

68.5 Pounds

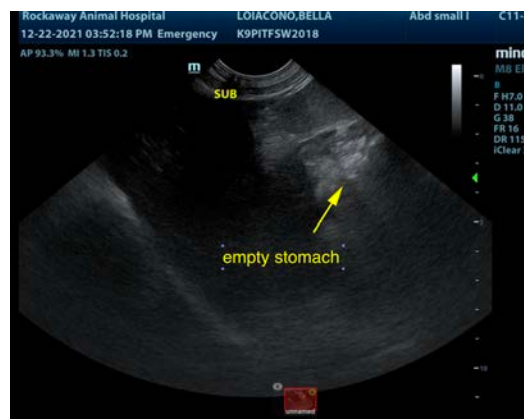

**INTERPRETED BY**

Eric Lindquist, DMV  
DABVP, Cert. IVUSS

**IMAGING PERFORMED BY**

Jenn

**HOSPITAL NAME**

Rockaway AH

The information and recommendations provided are based on the images presented by the referring veterinarian. No evaluation can be communicated regarding pathology that was not visible in the image/video clips provided.

**REFERRING VET**

Dr. Maniar

Thank you for this referral. If the clinical or image interpretation does not parallel your findings or if I can be of any further assistance please contact me.

**INVOICE**

Eric Lindquist, DMV, DABVP, Cert. IVUSS, CEO of SonoPath.com  
[info@SonoPath.com](mailto:info@SonoPath.com)

33657

**DATE**

12/22/21